

Original paper

## Comparison of kidney densities of cases with urinary dilatation in unenhanced CT scan

Önder Yenişeri<sup>A,B,C,D,E</sup>, Bünyamin Güney<sup>C,D,F</sup>, Funda Dinç Elibol<sup>E,F</sup>, Neşat Çullu<sup>A,B,E</sup>

Department of Radiology, Mugla Sıtkı Kocman University, Faculty of Medicine, Muğla, Turkey

### Abstract

**Purpose:** The aim of this study was to investigate the diagnostic value of renal parenchymal density differences in distinguishing between acute and chronic urinary dilatations.

**Material and methods:** Retrospectively, unenhanced CTs of 98 patients were evaluated. Thirty-three had acute urinary obstruction, and 33 had chronic urinary obstruction. Parenchymal density values (HU) and renal pelvic anterior-posterior (AP) diameters of all groups were evaluated by two different radiologists who were unaware of each other and the content of the study. The *t*-test was used to compare parenchymal densities and renal pelvic diameter differences with normal, acute urinary dilation and chronic urinary dilation groups.

**Results:** Of the 98 cases who were included in the study, 33 people were in the acute obstruction group (7 females, 26 males), and 33 were in the chronic obstruction group. However, the second observer (observer 2) found a statistically significant difference ( $p < 0.01$ ) during the measurements of density between the obstructed and normal sides. While for the first observer (observer 1), the correlation between right and left renal density measurements of the normal cases was moderate at 0.576; correlation of measurements done by the second observer was found to be high at 0.777.

**Conclusions:** Pale kidney findings seems to be helpful in diagnosis of acute urinary occlusion, but different results are obtained with evaluations made by different observers. Moreover, it is not a specific finding because oedema can also be seen in some other conditions, such as acute pyelonephritis; for this reason, one must be careful during the evaluation of this finding.

**Key words:** kidney, urinary, dilatation, computed tomography (CT).

### Introduction

Urinary stones are a common urological problem. When urinary dilatation is detected it is important to know whether it is acute or not. While rapid intervention is needed to protect renal function during acute obstruction, urgent intervention only rarely necessary in chronic cases (such as single kidney or purulent infections) [1,2]. Unenhanced computed tomography (CT) is the standard imaging modality in the diagnosis of renal colic [3,4]. CT has 95% sensitivity and 98% specificity in detecting ureteral stones [5]. A potential weakness of unenhanced CT is the difficulty of differentiating distal ureteric stones

from pelvic calcifications such as phlebolith [6]. Therefore, auxiliary findings such as ureteral dilatation and perinephritic stranding have been described [7]. There are also reports suggesting that there may be renal density differences between acute ureteral and chronic dilatations [8]. It has been proposed in these publications that the density of the obstructed kidney can be lower than that of the normal kidney due to interstitial fluid accumulation in acute obstruction cases and that this could be used to differentiate acute cases from chronic ones [1].

The aim of this study was to investigate the diagnostic value of renal parenchymal density differences in distinguishing between acute and chronic urinary dilatations.

### Correspondence address:

Neşat Çullu, Department of Radiology, Mugla Sıtkı Kocman University, Faculty of Medicine, Muğla, Turkey, e-mail: [nesatcullu77@gmail.com](mailto:nesatcullu77@gmail.com)

### Authors' contribution:

A Study design · B Data collection · C Statistical analysis · D Data interpretation · E Manuscript preparation · F Literature search · G Funds collection

## Material and methods

### Patient selection

For this retrospective study, approval was obtained from the Ethics Committee of our university. Unenhanced CTs of 98 patients were evaluated retrospectively. Thirty-two of the cases were normal. Thirty-three had acute urinary obstruction (AUO), and 33 had chronic urinary dilatation (CUD). Normal cases were selected from the group of patients with nonspecific abdominal pain, who underwent CT scanning with no clinical or laboratory consideration for urinary disease. Patients with AUO were those who visited the Emergency Department diagnosed with renal colic and were found to have ureteral stones. In this group, the time since onset of symptoms varied from three hours to five days. CUD cases were selected from patients who were referred from the outpatient clinic to the Radiology Department for CT scanning without having renal colic symptoms, and no ureteral stones were detected. Unilateral chronic dilation in these cases was previous long-term urinary stone history and extracorporeal shock wave lithotripsy (ESWL) application. Cases with unilateral pathology from both acute and chronic urinary dilation groups were included in the study. Cases with bilateral urinary dilatation were excluded from the study. In all three groups, cases with focal or diffuse parenchymal involvement, such as previous urinary operation, acute urinary infection, lymphoma, and amyloidosis, and patients with Beam-Hardening artefacts severe enough to prevent measurement, were excluded from the study. Patient records in which the obstruction could not be determined as acute or chronic were excluded from the study.

### Scanning and analysis of the scans

The CT scans were performed with a Siemens Definition Flash 256 detector (Siemens, Germany). Single-breath,

unenhanced sequences were used for the examinations. Parameters of the examinations were as follows: FOV 47 × 47 cm, slice thickness 3 mm, 120 kV, 150 mA, and matrix 512 × 512. For evaluation, coronal reconstructions of 3 mm were made on the images taken on the axial plane.

Image evaluation was done on workstations (Sisoft PACS, Turkey). The images were evaluated in a soft tissue window. Demographic data, parenchymal density values (HU), and renal pelvic anterior-posterior (AP) diameters of all three groups were evaluated by two different radiologists who were unaware of each other and the content of the study. First radiologist had five years of specialty experience and the second had 15. The observers measured the HU values of each kidney three times, upper-middle and lower in the same slice. The observers performed measurements with an appropriately sized and localised ROI that was greater than 5 mm in diameter, which would stay within the limits of renal parenchyma to avoid the partial volume effect (Figure 1). If beam-hardening artefacts were observed, measurements were done on areas without artefacts.

### Statistical analysis

Pearson's correlation analyses were performed to test the measurement correlation of each observer in normal cases, between the right and left kidney, and to test correlations between observers. The *t*-test was used to compare parenchymal density and renal pelvic diameter differences with normal, acute urinary dilation and chronic urinary dilation groups. In the normal group, the right kidney and the left kidney were compared, whereas the normal side and the pathological side were compared in the AUO and CUD groups. *P* values lower than 0.05 were considered significant. A receiver operating characteristic (ROC) curve was generated and the area under it (AUC) measured to estimate the optimal cut-off value between different groups. Sensitivity and specificity were calculated. All



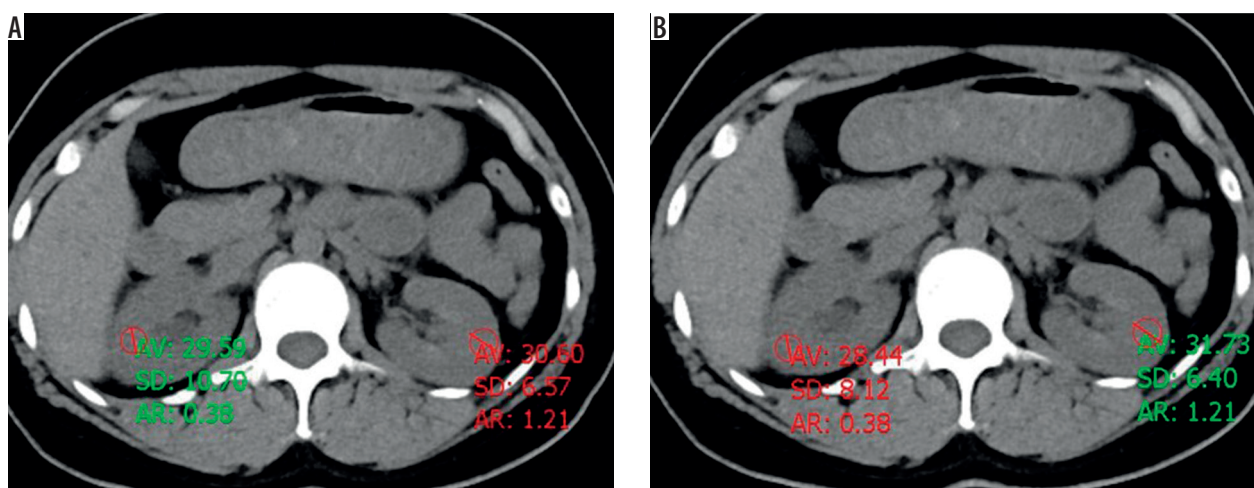

**Figure 1.** In the case of acute right-sided urinary obstruction, observer 1 measurements in the left picture and observer 2 measurements in the right picture. The density difference for observer 1 is 1.01, and for observer 2 it is 3.29

**Table 1.** Observer 1 measurement

		<i>n</i>	Renal pelvic AP diameter		<i>p</i> value	Renal density		<i>p</i> value
			Mean (mm)	Std deviation		Mean (HU)	Std deviation	
Normal cases	Right	32	5.36	2.44	0.08	30.13	4.39	0.36
	Left	32	4.35	2.01		31.13	4.37	
Acute cases	Normal	33	6.60	5.95	< 0.01	30.66	4.50	0.10
	Obstruction	33	13.33	5.51		28.51	5.81	
Chronic cases	Normal	33	7.47	3.53	< 0.01	31.20	5.04	0.85
	Obstruction	33	18.31	9.75		31.44	5.54	

**Table 2.** Observer 2 measurement

		<i>n</i>	Renal pelvic AP diameter		<i>p</i> value	Renal density		<i>p</i> value
			Mean (mm)	Std deviation		Mean (HU)	Std deviation	
Normal cases	Right	32	3.44	2.19	0.11	30.68	1.01	0.63
	Left	32	2.72	1.19		29.98	1.06	
Acute cases	Normal	33	3.98	4.23	< 0.01	31.37	4.28	< 0.01
	Obstruction	33	12.48	5.86		27.33	5.62	
Chronic cases	Normal	33	5.32	3.85	< 0.01	31.62	4.24	0.18
	Obstruction	33	17.64	9.36		29.77	6.67	

statistical analyses were done using SPSS software (IBM SPSS Statistics 20).

## Results

There were 98 cases in this study. Twenty-three (32.7%) were women and 66 (67.3%) were men. There were 32 cases in normal groups (15 female, 17 male), and the mean age was 39.53 years (13-67). Thirty-three cases were in the acute obstruction group (seven females, 26 males), and the mean age was 42.52 years (19-79). Thirty-three cases were in the chronic obstruction group (one female, 23 male), and the mean age was 53.21 years (16-84).

Observer 1 did not find a statistically significant difference between the measurements of renal pelvis AP diameters ( $p = 0.08$ ) and kidney density ( $p = 0.36$ ) in normal

cases. There was also no statistically significant difference between the measurements of renal pelvis AP diameters ( $p = 0.11$ ) and kidney density ( $p = 0.63$ ) in normal cases for observer 2 (Tables 1 and 2).

In acute urinary obstruction cases, renal pelvic AP diameters of both kidneys were detected to be significantly different by both observers ( $p < 0.01$ ). No significant difference in renal density was found between the normal and obstructed sides by the first observer ( $p = 0.10$ ). However, a statistically significant difference ( $p < 0.01$ ) was found between the normal and obstructed sides by the second observer (Figure 2).

In the chronic urinary obstruction group, renal pelvic AP diameters of normal and pathological kidneys were detected to be significantly different by both observers ( $p < 0.01$ ). However, the difference between measure-

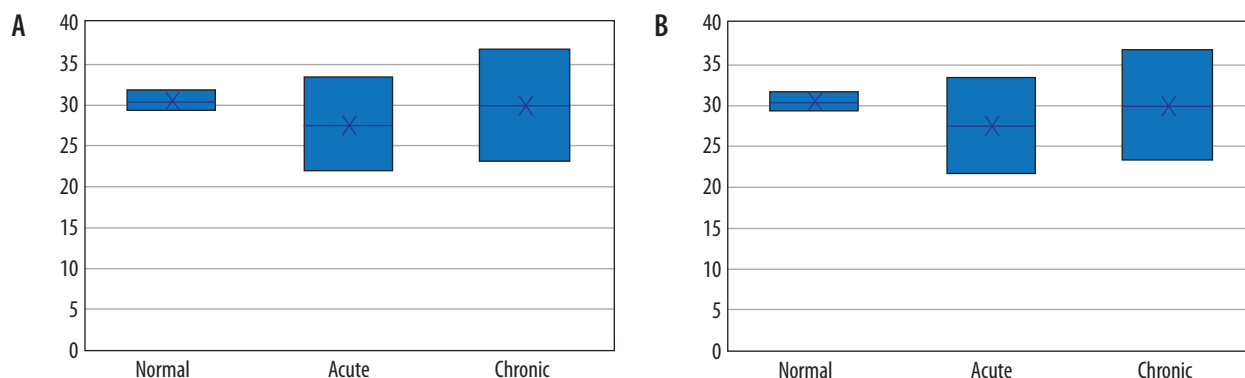

**Figure 2.** A) Observer 1 measurement and B) observer 2 measurement

**Table 3.** Interobserver correlations

	<i>n</i>	Pearson's correlation	<i>p</i> value
Normal cases	32	0.659	< 0.01
Acute cases	33	0.786	< 0.01
Chronic cases	33	0.491	< 0.01
All cases	98	0.686	< 0.01

**Table 4.** The sensitivity and specificity results between the groups

Groups		Cut-off	Sensitivity (%)	Specificity (%)	AUC
Normal group	Observer 1	2.2	66.7	53.1	63.7
Acute obstruction	Observer 2		57.6	50.0	56.9
Normal group	Observer 1	2.5	69.7	59.4	70.0
Chronic dilatation	Observer 2		48.5	6.2	
Acute obstruction	Observer 1	2.5	69.7	42.4	56.2
Chronic dilatation	Observer 2		48.5	48.5	45.7

ments of normal and pathological renal densities was not significant. Statistical findings of measurements done by both observers are summarised in Tables 1 and 2.

While for observer 1, the correlation between right and left renal density measurements of the normal cases was moderate at 0.576 ( $p < 0.01$ ), correlation of measurements done by observer 2 was found to be high at 0.777 ( $p < 0.01$ ). When the inter-observer correlations are considered, there was a moderate correlation in the normal group at 0.659 ( $p < 0.01$ ), a high level of correlation in the acute obstruction group at 0.786 ( $p < 0.01$ ), and moderate correlation in the chronic obstruction group at 0.491 ( $p < 0.01$ ). When all the cases were evaluated together, there was a high correlation between the observers at 0.686 ( $p < 0.01$ ) (Table 3).

When the 2.16 HU difference cut-off was determined between the normal group and the acute urinary obstruction group, the sensitivity and specificity for observer 1 was 66.7% and 53.1%, respectively, and for observer 2 these values were 57.6% and 50%, respectively. The sensitivity and specificity results between the other groups are given in Table 4.

## Discussion

The most important result that we obtained in this study is that the concordance between the observers is not very good regarding the measurements of renal densities, which are recommended as an auxiliary finding in urinary obstruction patients. Findings presented in two of similar studies were obtained from a single observer, and correlation between observers was not studied [2,3].

Unenhanced CT has a sensitivity of 95% and specificity of 98% [5] to detect ureteral stones. There are difficul-

ties in diagnosis in the remaining less than 5% of cases. Additional findings are helpful in these cases. The most important of these is the detection of asymmetric ureteric dilatation. Zelenko *et al.* found in their retrospective study of 212 cases with acute flank pain, who were found to have stones, that the average ureteric diameter was 1.8 mm (range 1-6 mm), and it was 7 mm (range 1-20 mm) on the obstructed side. In our study, measurements were made in renal pelvis, and the measurements of renal pelvis AP diameters of normal and obstructed sides in the acute urinary group done by the observers were statistically significantly different [9]. Another helpful finding is pale kidney. This is due to persistent glomerular filtration despite acute obstruction, resulting in increased pyelocaliceal pressure and subsequent fluid leakage in the interstitial space [7]. Özer *et al.* and Erbaş *et al.* found significant differences between acutely obstructed sides and normal sides in their study. They reported that acute obstruction can be distinguished with 78% sensitivity and 97% specificity from chronic obstruction if a threshold value of 5 HU is selected as a difference. The first observer measured the mean density as 28.61 HU on the symptomatic side and 30.66 HU on the asymptomatic side. The difference was only 2.15 HU, which was not statistically significant ( $p = 0.10$ ). The second observer found that on the symptomatic side, the mean density was 27.33 HU while it was 31.62 HU on the asymptomatic side. The difference was 4.29 HU, which is statistically significant ( $p < 0.01$ ). When these findings and the difference between renal densities was taken into consideration, the sensitivity for the first observer was 72.7% and the specificity was 50%, and for the second observer they were 69.7% and 50%, respectively, when the difference was 1.66 HU.

Pale kidney, on the other hand, is not a specific finding for acute urinary obstruction. In a recent study, El-Merhi *et al.* reported that renal density differences could also be used for acute pyelonephritis [10]. In this study, they emphasised that there may be a difference of 25-32% between both kidney densities in a non-obstructive period such as acute pyelonephritis. Likewise, because the same finding may be observed in diffuse infiltrative diseases such as lymphoma, amyloidosis, and other conditions that cause kidney oedema, such as renal vein thrombosis, it should be considered that it may cause misinterpretations, especially when the stone is not visible.

In our study, we also looked for inter-observer correlations for renal density measurements. Correlation was high in the normal and acute obstruction subgroups and moderate, at 0.491, in the chronic obstruction subgroup. Pearson correlation coefficient was found to be high at 0.686 when all cases were evaluated.

There are some limitations in our study. First of all, we used patient records for the formation of the groups because the study was retrospective. The second limitation is the small number of cases. In some cases, patients were relied on for the information about their anamnesis of the

onset of complaints. Differences in experience between the observers may also have influenced the results, but this was done on purpose. We have observed the interpretation skills of observers with different levels of experience. While evaluating the patient images, beam-hardening artefacts were challenging.

In conclusion, the finding of pale kidney seems to be helpful in the diagnosis of acute urinary occlusion, but different results were obtained with evaluations made by different observers. Moreover, it is not a specific finding because oedema can also be seen in some other conditions, such as acute pyelonephritis; for this reason, one must be careful during the evaluation of this finding.

## Compliance with ethical standards

This work was in accordance with the ethical standards of the institutional and/or national research committee and with the 1964 Helsinki Declaration and its later amendments or comparable ethical standards.

## Conflict of interest

The authors report no conflict of interest.

## References

1. Erbaş G, Oktar S, Kiliç K, et al. Unenhanced urinary CT: value of parenchymal attenuation measurements in differentiating acute vs. chronic renal obstruction. *Eur J Radiol* 2012; 81: 825-829.
2. Özer C, Yencilek E, Apaydin FD, et al. Diagnostic value of renal parenchymal density difference on unenhanced helical computed tomography scan in acutely obstructing ureteral stone disease. *Urology* 2004; 64: 223-226.
3. Teichman JM. Clinical practice. Acute renal colic from ureteral calculus. *N Engl J Med* 2004; 350: 684-693.
4. Miller OF, Rineer SK, Reichard SR, et al. Prospective comparison of unenhanced spiral computed tomography and intravenous urogram in the evaluation of acute flank pain. *Urology* 1998; 52: 982-987.
5. Smith RC, Dalrymple NC, Neitlich J. Noncontrast helical CT in the evaluation of acute flank pain. *Abdom Imaging* 1998; 23: 10-16.
6. El-Merhi F, Mohamad M, Haydar A, et al. Qualitative and quantitative radiological analysis of non-contrast CT is a strong indicator in patients with acute pyelonephritis. *Am J Emerg Med* 2018; 36: 589-593.
7. Georgiades CS, Moore CJ, Smith DP. Differences of renal parenchymal attenuation for acutely obstructed and unobstructed kidneys on unenhanced helical CT: a useful secondary sign? *AJR Am J Roentgenol* 2001; 176: 965-968.
8. Vieweg J, Teh C, Freed K, et al. Unenhanced helical computerized tomography for the evaluation of patients with acute flank pain. *J Urol* 1998; 160: 679-684.
9. Zelenko N, Coll D, Rosenfeld AT, Smith RC. Normal ureter size on unenhanced helical CT. *AJR Am J Roentgenol* 2004; 182: 1039-1041.
10. El-Merhi F, Mohamad M, Haydar A, et al. Qualitative and quantitative radiological analysis of non-contrast CT is a strong indicator in patients with acute pyelonephritis. *Am J Emerg Med* 2018; 36: 589-593.