



## CASE REPORT

# REVISED Case Report: Chilblains-like lesions (COVID-19 toes) during the pandemic - is there a diagnostic window? [version 2; peer review: 2 approved, 1 not approved]

Previously titled: Case Report: Cutaneous chilblains-like lesions (CCLL) versus COVID-19 toes during the pandemic. Confocal findings and proposal for new acronym, CCLL – is there a diagnostic window?

Joanna Ludzik<sup>1,2</sup>, Alexander Witkowski <sup>1</sup>, Donna E. Hansel<sup>3</sup>, Philipp W. Raess<sup>3</sup>, Kevin White <sup>1</sup>, Sancy Leachman<sup>1</sup>

<sup>1</sup>Department of Dermatology, Oregon Health & Science University, Portland, Oregon, 97239, USA

<sup>2</sup>Department of Telemedicine and Bioinformatics, Jagiellonian University, Krakow, 31-008, Poland

<sup>3</sup>Department of Pathology and Laboratory Medicine, Oregon Health & Science University, Portland, Oregon, 97239, USA

**V2** First published: 02 Jul 2020, 9:668  
<https://doi.org/10.12688/f1000research.24766.1>  
 Latest published: 26 Aug 2020, 9:668  
<https://doi.org/10.12688/f1000research.24766.2>

## Abstract

The COVID-19 outbreak caused by the novel coronavirus, SARS-CoV-2, typically presents with symptoms including fever, cough, headache, myalgia, asthenia, anosmia, diarrhea, and sometimes pneumonia, which can be fatal. Recently, new dermatologic findings have been described in association with the disease that can potentially be a distinguishing feature of infection. One such feature resembles chilblains and this case report represents a presentation of this feature with a 48-year-old female with violaceous lesions with surrounding pink erythema on her toes who tested negative for COVID-19.

## Keywords

coronavirus, Covid-19, pernio, chilblains, dermoscopy, confocal, diagnostic window



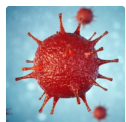

This article is included in the **Disease Outbreaks** gateway.



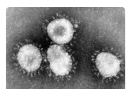

This article is included in the **Coronavirus** collection.

## Open Peer Review

Reviewer Status

	Invited Reviewers		
	1	2	3
<b>version 2</b>			
(revision)			
26 Aug 2020	report	report	report
<b>version 1</b>			
02 Jul 2020			
	report	report	report

1. **Marco Ardigo** , San Gallicano Dermatological Institute IRCCS, Rome, Italy
2. **Adam Reich** , University of Rzeszów, Rzeszów, Poland
3. **Magdalena Żychowska** , Medical College of Rzeszow University, Rzeszow, Poland

Any reports and responses or comments on the article can be found at the end of the article.

**Corresponding author:** Alexander Witkowski ([witkowsa@ohsu.edu](mailto:witkowsa@ohsu.edu))

**Author roles:** **Ludzik J:** Conceptualization, Data Curation, Formal Analysis, Methodology, Writing – Original Draft Preparation, Writing – Review & Editing; **Witkowski A:** Conceptualization, Data Curation, Formal Analysis, Methodology, Writing – Original Draft Preparation, Writing – Review & Editing; **Hansel DE:** Investigation, Writing – Original Draft Preparation, Writing – Review & Editing; **Raess PW:** Supervision, Validation, Writing – Original Draft Preparation, Writing – Review & Editing; **White K:** Methodology, Validation, Visualization, Writing – Original Draft Preparation, Writing – Review & Editing; **Leachman S:** Conceptualization, Data Curation, Methodology, Writing – Review & Editing

**Competing interests:** No competing interests were disclosed.

**Grant information:** The author(s) declared that no grants were involved in supporting this work.

**Copyright:** © 2020 Ludzik J *et al.* This is an open access article distributed under the terms of the [Creative Commons Attribution License](#), which permits unrestricted use, distribution, and reproduction in any medium, provided the original work is properly cited.

**How to cite this article:** Ludzik J, Witkowski A, Hansel DE *et al.* **Case Report: Chilblains-like lesions (COVID-19 toes) during the pandemic - is there a diagnostic window? [version 2; peer review: 2 approved, 1 not approved]** F1000Research 2020, 9:668 <https://doi.org/10.12688/f1000research.24766.2>

**First published:** 02 Jul 2020, 9:668 <https://doi.org/10.12688/f1000research.24766.1>

**REVISED Amendments from Version 1**

To Reviewer Prof. Adam Reich: The term “unique” in the abstract has been removed; “blister-like lesions” have been changed to blisters as this was the actual presentation; CCLL has been removed and it remains Chilblains-like lesions; new citation added (number 8) and added in the discussion.

To Reviewer Dr. Magdalena Żychowska: The abstract has been made longer including details regarding the presented case and findings; lab findings unavailable; CCLL has been removed and it remains Chilblains-like lesions; new citation added (number 8) and added in the discussion.

**Any further responses from the reviewers can be found at the end of the article**

**Introduction**

The COVID-19 outbreak caused by the novel coronavirus, SARS-CoV-2, typically presents with symptoms including fever, cough, headache, myalgia, asthenia, anosmia, diarrhea, and sometimes pneumonia, which can be fatal. Recently, new dermatologic findings have been described in association with the disease that can potentially be a distinguishing feature of infection. One such feature resembles chilblains<sup>1</sup>. Chilblains-like lesions, described in multiple case reports from around the globe, have demonstrated either an erythematous-edematous or blistering skin lesion that mostly affects the toes and soles. Over the course of one to two weeks, lesions become more purpuric and flatten, finally resolving spontaneously without any treatment. The majority of patients with chilblains-like lesions are generally in good health, without significant coronavirus symptoms, may have a recent history of mild upper respiratory symptoms, but no prior history of similar cutaneous lesions<sup>2</sup>. By contrast, non-COVID-19-related chilblains are associated with exposure to low temperatures and may be associated with autoimmune disorders (chilblain lupus), hematologic disorders and rarely viral infections. During recent months, chilblains-like lesions has been reported in association with COVID-19, although the timing of these lesions relative to active infection appears to vary. In a cohort of patients reported from Italy, some patients developed skin findings only during the initial course of disease, while others reported onset at later stages<sup>3</sup>.

The ill-defined timing of presentation of chilblains-like lesions in confirmed COVID-19 positive patients may be associated with onset, progression or resolution of the disease. Due to potentially unreliable and subjective patient reporting, lack of awareness that these lesions may be a symptom of COVID-19 disease, and limited coronavirus testing availability, the diagnosis of COVID-19 and/or chilblains-like lesions may be missed or unreported. Based on our experience with the COVID-19 population in Oregon, we hypothesize that there may be a limited and possibly non-overlapping diagnostic window for COVID-19 infection and chilblains-like lesions. If true, this could result in classic chilblains-like lesions features in the absence of a positive COVID-19 diagnostic test. Here, we present the case of a 48-year-old healthy woman, who presented with chilblains-like lesions on her toes and tested as negative for COVID-19.

**Case report**

A 48-year-old healthy female patient presented to our hospital with chilblains-like lesions on her toes. She had no other underlying diseases and denied recent exposure to cold temperatures. She is a healthcare provider with potential exposure to SARS-CoV-2. The patient reported upper respiratory symptoms four weeks prior to development of lesions, which included mild sore throat, non-productive cough, and chest pain. A viral test was unavailable at that time. Her highest temperature was 99.4°F. Concurrent with the onset of cutaneous manifestations, she and her husband both experienced intermittent diarrhea over a period of 3 days without any recurrent respiratory symptoms or fever. Two 9-year old children in the home were asymptomatic. The patient began developing small blisters on both her feet, starting with a single, isolated lesion on the bottom of one toe. Additional lesions developed on the lateral aspects and top of 6 toes, primarily at the distal aspect. The cutaneous lesions slowly progressed from pink macules and papules to violaceous lesions with surrounding pink erythema (Figure 1).

A 3mm punch biopsy was taken on the patient's third left lateral toe in the most prominent area of chilblains-like lesions findings approximately 2 weeks after the onset of lesions and during early stages of lesion resolution. Pathologic findings included parakeratosis, overlying vacuolar alteration of the basal layer with dyskeratosis, fibrinoid degeneration and edema of the papillary dermis (Figure 2). No thrombi were seen. Superficial and deep perivascular lymphocytic infiltrate with extravasated red cells were also present with a final pathologic diagnosis of chilblains/perniosis, consistent with those seen in COVID-associated chilblains-like lesions (“COVID-toes”). Immunohistochemical analysis demonstrated the perivascular lymphocytic infiltrate to be composed predominantly of CD3+ T cells, with very rare CD20+ B cells. The T cells demonstrated an unremarkable CD4:CD8 ratio. Rare CD163+ histiocytes were scattered throughout.

An *in vivo* virtual biopsy with reflectance confocal microscopy (RCM; Vivascope 3000, Caliber I.D., Rochester, NY, USA) was performed on the same toe that was examined histologically. Findings included an irregular epidermis with broadened honeycombed pattern and absence of pagetoid cells. In the dermal-epidermal junction, enlarged and swollen highly reflective papillae as well as dendritic cells (activated Langerhans cells) and bright dots representing inflammatory infiltrate were present. Within two days of the biopsy and virtual biopsy, the patient was tested for SARS-COV-2 (PCR) and antibodies, neither of which yielded a positive result. The timing of the tests or failure of many to mount an antibody-mediated response make it difficult to determine whether this is a COVID-related case or not, since the specificity of available testing is low. No therapeutic intervention was made and upon follow-up the patients symptoms resolved.

Of interesting note, the patient reported that at the same time she and her husband developed the gastrointestinal symptoms, her elderly pet cat also developed an upper respiratory infection with a three-day history of lethargy, loss of appetite



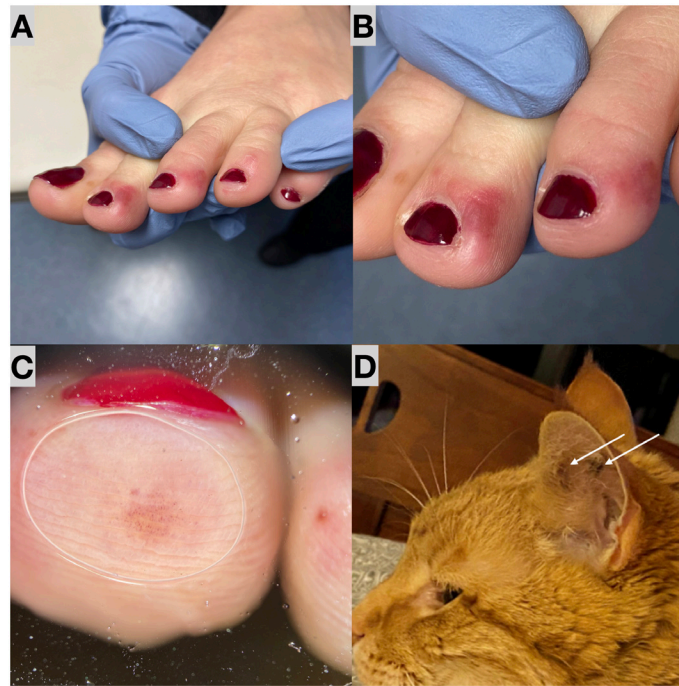

**Figure 1. Initial presentation of patient and her pet cat.** (A) Clinical images taken of the patient's left foot, showing multiple well circumscribed violaceous discolorations with surrounding pink erythema on the distal toes. (B) Closeup of the chilblains-like lesions. (C) Dermoscopy image of the fourth toe showing multiple red globules. (D) Patient-submitted clinical photos of her indoor pet cat with multiple red-purple well-circumscribed slightly raised spots bilaterally that also resolved spontaneously. Additionally, ocular discharge was present.



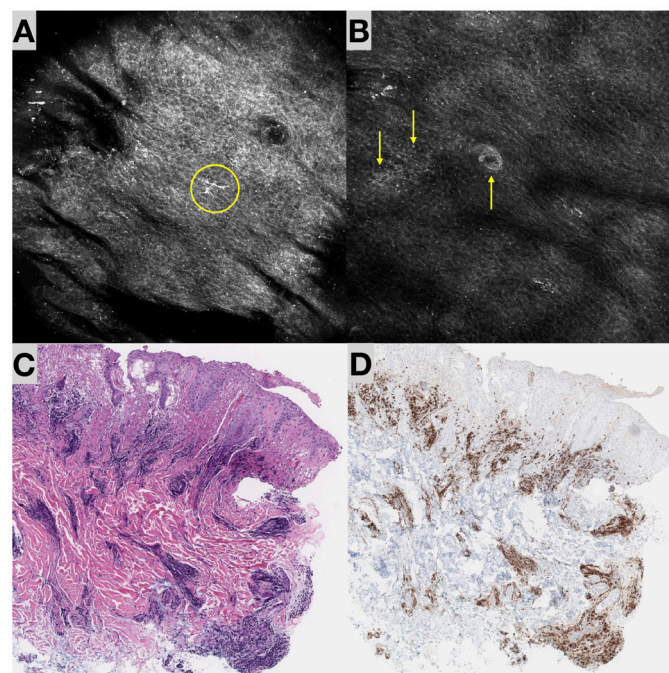

**Figure 2. Biopsy imaging.** (A) Reflectance confocal microscopy (RCM) image (1mm x 1mm) of the biopsied toe showing an enlarged keratinocytes and presence of dendritic cells (activated Langerhans cells in the circle). (B) RCM image (1mm x 1mm) of the epidermis and dermal epidermal junction showing bright white dots representing inflammatory cells (↑) and an enlarged, bright and reflective swollen dermal papillae (↓). (C) Histopathology H&E image at 10x magnification. (D) Histopathology H&E image at 10x magnification stained for CD8, which shows the vast majority of lymphocytes to be T cells with a relatively unremarkable CD4:CD8 ratio, present mostly in a perivascular distribution and in the superficial dermis.



and increased sneezing and coughing, which spontaneously resolved. Additionally, the interior distal aspect of the cat's ears developed multiple red-purple, well-circumscribed, slightly raised spots bilaterally that resembled the patient's cutaneous findings. These lesions resolved within 3 weeks of onset.

## Discussion

Cutaneous lesions associated with coronavirus-induced vasculitis has been previously reported in a cat with feline infectious peritonitis and concurrent feline immunodeficiency virus infection<sup>4</sup>. In this case, the animal presented with a similar two-week history of pyrexia, loss of appetite and weight loss, sneezing, bilateral nasal and ocular discharge to our patient's cat. The cat described in this previous case report presented with multiple well-circumscribed slightly raised, red nodules and positive FCov<sup>4</sup>. Recently at the Bronx Zoo in New York, eight big cats (5 tigers and 3 lions) have tested positive for the COVID-19 virus and are believed to have been infected by an asymptomatic zookeeper. The cats started showing symptoms including a dry cough, with one tiger who did not show any symptoms for coronavirus<sup>5</sup>. A recent publication also suggests that cats may be intermediate hosts of the SARS-Cov-2<sup>6,7</sup>.

This is the first report of reflectance confocal microscopy findings in chilblains-like lesions and the large number of dendritic antigen-presenting cells may be a distinguishing feature in its presentation. Further studies are needed to determine if these RCM findings are exclusive to chilblains-like lesions, due to the negative COVID-19 result, or also found in traditional chilblains. It is not possible to conclude that our patient had

COVID-19-associated chilblains-like lesions because she did not have a positive viral or antibody test and may be a limitation to our findings. However, she did have a pattern of development that is highly suspicious for infection-induced chilblains-like lesions, including a history of respiratory and gastrointestinal symptoms, aged below 50 years, no comorbidities, a previous state of good health, lack of prior history of skin findings consistent with chilblains, lack of cold temperatures in the region, latency between mild systemic symptoms and the morphology of chilblains-like lesions and the development of similar finding in her pet cat.

In a recent article the Hubiche T *et al.* reported positive COVID-19 serology in only 30% of patients who presented with chilblains-like lesions suggesting that chilblains-like lesions are associated with mild or asymptomatic SARS-CoV-2 infection<sup>8</sup>. While our findings in combination may be coincidental, we hypothesize that there may be a delayed immune-mediated reaction to SARS-COV-2 in genetically predisposed patients who may test negative during a certain diagnostic window. Further studies are needed to determine the accurate diagnostic window for COVID-19 diagnosis and possible cutaneous manifestations.

## Consent

Written informed consent was obtained from the patient for the publication of this case report and any associated images.

## Data availability

All data underlying the results are available as part of the article and no additional source data are required.

## References

1. Alramthan A, Aldaraji W: **A case of COVID-19 presenting in clinical picture resembling chilblains disease. First report from the Middle East.** *Clin Exp Dermatol.* 2020; **45**(6): 746–748.  
[PubMed Abstract](#) | [Publisher Full Text](#) | [Free Full Text](#)
2. Nyssen A, Benhadou F, Magnée M, *et al.*: **Chilblains.** *Vasa.* 2020; **49**(2): 133–140.  
[PubMed Abstract](#) | [Publisher Full Text](#)
3. Piccolo V, Neri I, Filippeschi C, *et al.*: **Chilblain-like lesions during COVID-19 epidemic: a preliminary study on 63 patients.** *J Eur Acad Dermatol Venereol.* 2020.  
[PubMed Abstract](#) | [Publisher Full Text](#) | [Free Full Text](#)
4. Cannon MJ, Silkstone MA, Kipar AM: **Cutaneous lesions associated with coronavirus-induced vasculitis in a cat with feline infectious peritonitis and concurrent feline immunodeficiency virus infection.** *J Feline Med Surg.* 2005; **7**(4): 233–6.  
[PubMed Abstract](#) | [Publisher Full Text](#) | [Free Full Text](#)
5. <https://www.nationalgeographic.com/animals/2020/04/tiger-coronavirus-covid19-positive-test-bronx-zoo/>
6. Halfmann PJ, Hatta M, Chiba S, *et al.*: **Transmission of SARS-CoV-2 in Domestic Cats.** *N Engl J Med.* 2020.  
[PubMed Abstract](#) | [Publisher Full Text](#)
7. Gollakner R, Capua I: **Is COVID-19 the first pandemic that evolves into a panzootic?** *Vet Ital.* 2020; **56**(1): 7–8.  
[PubMed Abstract](#) | [Publisher Full Text](#)
8. Hubiche T, Le Duff F, Chiaverini C, *et al.*: **Negative SARS-CoV-2 PCR in patients with chilblain-like lesions.** *Lancet Infect Dis.* 2020; S1473-3099(20)30518-1.  
[PubMed Abstract](#) | [Publisher Full Text](#) | [Free Full Text](#)

# Open Peer Review

Current Peer Review Status:   

---

## Version 2

Reviewer Report 15 October 2020

<https://doi.org/10.5256/f1000research.28794.r70283>

© 2020 Ardigo M. This is an open access peer review report distributed under the terms of the [Creative Commons Attribution License](#), which permits unrestricted use, distribution, and reproduction in any medium, provided the original work is properly cited.



**Marco Ardigo**

Clinical Dermatology, San Gallicano Dermatological Institute IRCCS, Rome, Italy

My comments on RCM evaluation are still not answered by the authors. I was waiting for clarification of the following points:

- Dermal features (important for diagnosis) cannot be seen on confocal microscopy. Please, clarify this point and indicate the effective role of RCM in the evaluation of the case.
- Why the authors underline the absence of pagetoid cells in a non suspected melanocytic lesion? I personally do not think that this is the correct confocal description as this is not a melanocytic lesion... the report of absence of pagetoid cells is not necessary.
- How the authors define activated Langerhans cells based on confocal microscopy observation alone?

I'd love to receive comments on the following queries I already indicated in my first review."

**Competing Interests:** No competing interests were disclosed.

**I confirm that I have read this submission and believe that I have an appropriate level of expertise to state that I do not consider it to be of an acceptable scientific standard, for reasons outlined above.**

Reviewer Report 27 August 2020

<https://doi.org/10.5256/f1000research.28794.r70284>

© 2020 Reich A. This is an open access peer review report distributed under the terms of the [Creative Commons Attribution License](#), which permits unrestricted use, distribution, and reproduction in any medium, provided the original work is properly cited.

**Adam Reich** 

Department of Dermatology, University of Rzeszów, Rzeszów, Poland

None

**Competing Interests:** No competing interests were disclosed.**Reviewer Expertise:** general dermatology**I confirm that I have read this submission and believe that I have an appropriate level of expertise to confirm that it is of an acceptable scientific standard.**

Reviewer Report 27 August 2020

<https://doi.org/10.5256/f1000research.28794.r70285>

© 2020 Żychowska M. This is an open access peer review report distributed under the terms of the [Creative Commons Attribution License](#), which permits unrestricted use, distribution, and reproduction in any medium, provided the original work is properly cited.

**Magdalena Żychowska** 

Department of Dermatology, Institute of Medical Sciences, Medical College of Rzeszow University, Rzeszow, Poland

The revised version is improved and well-written.

**Competing Interests:** No competing interests were disclosed.**Reviewer Expertise:** Dermoscopy, non-invasive skin imaging techniques**I confirm that I have read this submission and believe that I have an appropriate level of expertise to confirm that it is of an acceptable scientific standard.**

---

**Version 1**

Reviewer Report 30 July 2020

<https://doi.org/10.5256/f1000research.27321.r66288>

© 2020 Żychowska M. This is an open access peer review report distributed under the terms of the [Creative Commons Attribution License](#), which permits unrestricted use, distribution, and reproduction in any medium, provided the original work is properly cited.

**Magdalena Żychowska** 

Department of Dermatology, Institute of Medical Sciences, Medical College of Rzeszow University, Rzeszow, Poland

The authors presented an interesting case of chilblains-like lesions in a 48-year-old woman. The case report is well-organized and written in a clear fashion. Furthermore, it includes dermoscopic and confocal findings of chilblains-like lesions.

However, I have several comments and suggestions:

- the abstract could be longer and should include more details regarding the presented case and findings
- if available, please include lab findings (antinuclear antibodies? serology for Mycoplasma/Chlamydia infection? C-reactive protein?)
- I'm not a big supporter of the acronym introduced by the authors just to separate the name of the dermatological lesions from chronic lymphocytic leukemia (CLL).

The dermoscopic and confocal findings presented by the authors may be of some value for future diagnostic process of COVID-19-related lesions, but it should be taken into consideration that the infection was not confirmed in the presented patient and the authors only hypothesize that there may be a delayed immune-mediated reaction. Undoubtedly, further studies, comparing the dermoscopic and confocal features of COVID-19 toes and chilblains-like lesions resulting from other conditions are needed.

**Is the background of the case's history and progression described in sufficient detail?**

Yes

**Are enough details provided of any physical examination and diagnostic tests, treatment given and outcomes?**

Yes

**Is sufficient discussion included of the importance of the findings and their relevance to future understanding of disease processes, diagnosis or treatment?**

Yes

**Is the case presented with sufficient detail to be useful for other practitioners?**

Yes

**Competing Interests:** No competing interests were disclosed.

**Reviewer Expertise:** Dermoscopy, non-invasive skin imaging techniques

**I confirm that I have read this submission and believe that I have an appropriate level of expertise to confirm that it is of an acceptable scientific standard, however I have significant reservations, as outlined above.**

Author Response 12 Aug 2020



**Alexander Witkowski**, Oregon Health & Science University, Portland, USA

To Reviewer Dr. Magdalena Żychowska: All comments addressed, the abstract has been made longer including details regarding the presented case and findings; lab findings unavailable ; CCLL has been removed and it remains Chilblains-like lesions ; new citation added (number 8) and added in the discussion. Thank you for your comments and suggestions

**Competing Interests:** No competing interests were disclosed.

Reviewer Report 27 July 2020

<https://doi.org/10.5256/f1000research.27321.r66287>

© 2020 Reich A. This is an open access peer review report distributed under the terms of the [Creative Commons Attribution License](#), which permits unrestricted use, distribution, and reproduction in any medium, provided the original work is properly cited.



**Adam Reich**

Department of Dermatology, University of Rzeszów, Rzeszów, Poland

The authors demonstrated a case of chilblain-like lesions in a 48-year old woman. This case report is interesting, however, I have several comments, which can possibly be of relevance. Recently, "A COVID toe" has been described as a manifestation of COVID-19 infection. However, most reports are focused on single patients or demonstrate only a case series. Today, it is a matter of debate, whether indeed this is a specific cutaneous manifestation of COVID-19 infection or whether it may also result from other viral infections. In a recent study by Hubiche et al. (Hubiche T et al. Negative SARS-CoV-2 PCR in patients with chilblain-like lesions [published online ahead of print, 2020 Jun 18]. *Lancet Infect Dis*. 2020;S1473-3099(20)30518-1<sup>1</sup>) in only 30% of patients, COVID-19 infection (current or past) could be proofed. It is also important to exclude other causes of chilblains, mainly lupus erythematosus, which is not documented in current report.

The authors also propose a new acronym for chilblains-like lesions with an additional word cutaneous (CCLL) to distinguish it from CLL - chronic lymphocytic leukemia. However, I disagree with such a proposal as adding a word "cutaneous" implicates that there are also extracutaneous manifestations of chilblains-like lesions, which is not the case in the current situation.

Some minor comments:

The authors should avoid to use the term "unique" in the abstract

It is unclear, what the authors meant under the term "blister-like lesions"

## References

1. Hubiche T, Le Duff F, Chiaverini C, Giordanengo V, et al.: Negative SARS-CoV-2 PCR in patients with chilblain-like lesions. *The Lancet Infectious Diseases*. 2020. [Publisher Full Text](#)

**Is the background of the case's history and progression described in sufficient detail?**

Yes

**Are enough details provided of any physical examination and diagnostic tests, treatment given and outcomes?**

Yes

**Is sufficient discussion included of the importance of the findings and their relevance to future understanding of disease processes, diagnosis or treatment?**

Yes

**Is the case presented with sufficient detail to be useful for other practitioners?**

Yes

**Competing Interests:** No competing interests were disclosed.

**Reviewer Expertise:** general dermatology

**I confirm that I have read this submission and believe that I have an appropriate level of expertise to confirm that it is of an acceptable scientific standard, however I have significant reservations, as outlined above.**

Author Response 12 Aug 2020

**Alexander Witkowski**, Oregon Health & Science University, Portland, USA

To Reviewer Prof. Adam Reich: All comments addressed, the term "unique" in the abstract has been removed ; "blister-like lesions" have been changed to blisters as this was the actual presentation ; CCLL has been removed and it remains Chilblains-like lesions ; new citation added (number 8) and added in the discussion. Thank you for your comments and suggestions

**Competing Interests:** No competing interests were disclosed.

Reviewer Report 17 July 2020

<https://doi.org/10.5256/f1000research.27321.r66284>

© 2020 Ardigo M. This is an open access peer review report distributed under the terms of the [Creative Commons Attribution License](#), which permits unrestricted use, distribution, and reproduction in any medium, provided the original work is properly cited.



**Marco Ardigo**

Clinical Dermatology, San Gallicano Dermatological Institute IRCCS, Rome, Italy

This is a report of a case of chilblains-like lesions on a COVID-19+ patient.

Even if the case could be potentially interesting (several cases have been already reported in the literature) and it has been well presented, the use of confocal microscopy in this specific case does not add any new information with no distinctive features.

Few points:

- Dermal features (important for diagnosis) cannot be seen on confocal microscopy.
- Why the authors underline the absence of pagetoid cells in a non suspected melanocytic lesion?
- How the authors define activated Langerhans cells based on confocal microscopy observation alone?

In my view, this case report does not merit to be considered for indexing as it is presented.

**Is the background of the case's history and progression described in sufficient detail?**

Yes

**Are enough details provided of any physical examination and diagnostic tests, treatment given and outcomes?**

Yes

**Is sufficient discussion included of the importance of the findings and their relevance to future understanding of disease processes, diagnosis or treatment?**

No

**Is the case presented with sufficient detail to be useful for other practitioners?**

No

**Competing Interests:** No competing interests were disclosed.

**Reviewer Expertise:** Rare skin diseases and non invasive techniques for skin analysis

**I confirm that I have read this submission and believe that I have an appropriate level of expertise to state that I do not consider it to be of an acceptable scientific standard, for reasons outlined above.**

---

The benefits of publishing with F1000Research:

- Your article is published within days, with no editorial bias
- You can publish traditional articles, null/negative results, case reports, data notes and more
- The peer review process is transparent and collaborative
- Your article is indexed in PubMed after passing peer review
- Dedicated customer support at every stage

For pre-submission enquiries, contact [research@f1000.com](mailto:research@f1000.com)

**F1000Research**