

Dermoscopic features in different dermatopathological stages of cutaneous melanomas

Katarzyna Podolec, Agnieszka Bronikowska, Magdalena Pirowska, Anna Wojas-Pelc

Department of Dermatology, Jagiellonian University Medical College, Krakow, Poland

Adv Dermatol Allergol

DOI: <https://doi.org/10.5114/ada.2019.83221>

Abstract

Introduction: Due to the rising incidence of cutaneous melanoma there is a great need for the development of new diagnostic techniques as well as the improvement of those that are already well known, such as dermoscopy. Since early detection and a proper technique for excising the tumor are crucial for patients' survival, early staging of the tumor is very important.

Aim: To investigate whether there is a significant difference between the presence of selected dermoscopic features compared to the location on the skin and pathology results: Breslow's depth, mitotic index and ulceration.

Material and methods: We examined videodermoscopic images of cutaneous melanomas in 81 patients and compared their features with the histological results such as Breslow's depth, mitotic index and ulceration. In the study, we divided and compared the tumors in groups: *in situ* and invasive, ≤ 1.0 mm and > 1.0 mm thick on the Breslow scale.

Results: In the study we observed statistically significantly higher prevalence of pseudopods (30.5%) and multicomponent pattern (69.5%) in invasive melanomas in comparison to *in situ* melanomas (9.1% and 36.4% respectively). White regression structures were more commonly described in invasive melanomas thicker than 1.0 mm on Breslow's scale. Atypical blood vessels and nodules were more specific to invasive melanomas with ulcerations and mitotic index ≥ 1 . The atypical pigment network was more specific for thin invasive melanomas.

Conclusions: Presence of pseudopods, a multicomponent pattern, white regression structures, atypical blood vessels and nodules on dermoscopy suggest invasive (high stage) melanoma.

Key words: dermoscopy, melanoma, cutaneous malignant melanoma.

Introduction

Due to the rising incidence of cutaneous melanoma in Europe and increasing social awareness, the number of patients who report to dermatologists in order to assess their skin changes is growing rapidly [1, 2]. For examining melanocytic skin lesions, dermoscopes have currently become the first-line diagnostic tools since they allow the *in vivo* examination of structures in the epidermis and superficial dermis which are not accessible for naked-eye examination [3–5].

The first detailed description of the microscopic assessment of the surface of the skin was presented by Saphier, who also introduced the term *dermatoscopy* for the first time in the 1920s. It was not until 1951 in the USA that Goldman first described the dermoscopic image of melanocytic nevi. The rapid development of dermoscopy as a method of assessing melanocytic changes in

the skin occurred in the 1980s, mainly due to the work of Soyer and Pehamberger [6]. The next step was the introduction of videodermoscopy as a technique for recording and comparing images of selected skin lesions, enabling dermatologists to diagnose early stages of cutaneous melanoma [7].

In modern dermatological practice, dermoscopy (epiluminescent microscopy) is considered a non-invasive, easily reproducible and inexpensive method of the *in vivo* assessment of structures and colors within the epidermis and superficial dermis. It allows examination using 10–20× magnification – in traditional handheld dermoscopes – and 10–200× magnification in videodermoscopes [8]. Dermoscopy enables the clinician to examine plural diagnostic features in different skin lesions, which are normally impossible to detect with the naked eye. As a vastly researched technique it is known to have a high specificity of ≈ 65 –90% and sensitivity evaluated

Address for correspondence: Katarzyna Podolec, Department of Dermatology, Jagiellonian University Medical College, 8 Skawinska St, 31-066 Krakow, Poland, phone: +48 501 543 249, e-mail: kasiapodolec@gmail.com, katarzyna.podolec@uj.edu.pl

Received: 9.11.2018, **accepted:** 20.01.2019.

as $\approx 65\text{--}90\%$ [9–11] if performed by a well-experienced clinician [7, 12].

Breslow's depth – described in the 1970s – is a method that allows the pathologist to assess the stage of melanoma by measuring the depth of infiltration in millimeters [13]. At first staging the cutoff was applied for Breslow's depth of 0.76 mm, later updated by the American Joint Committee on Cancer to 1.0 mm (or < 1.0 mm when ulceration is present) [13, 14].

Advanced metastatic melanoma is still considered incurable in most cases, whereas early cutaneous melanomas are curable by means of surgical excision. According to guidelines in patients with cutaneous melanomas stage \leq pT1a, surgical excision within the range 0.5–1 cm [15, 16] is considered curative. In patients with $>$ pT1a melanomas, usually sentinel lymph node biopsy and often subsequent surgery remain unavoidable [15–17]. Even though there are plural emerging therapies introduced in the treatment of metastatic melanomas, it still remains the case that the more advanced the disease the worse the prognosis (overall survival) for the patients [18–20]. This is why an early, accurate diagnosis is crucial for positive outcomes. Nowadays, despite the emergence of diagnostic tools such as reflectance confocal microscopy [21–24], and optical coherence tomography [25], which have been described as being more specific and sensitive than dermoscopy [24, 26, 27], their accessibility is still limited, and dermoscopy remains a first-line diagnostic tool for dermatologists [25, 28].

Aim

In the study, the goal was to decide whether there is a significant difference between the presence or absence

of each of the dermoscopic features listed in Table 1 [29–31], compared to the location on the skin and pathology results: Breslow's depth, mitotic index and ulceration.

Material and methods

In our study, we retrospectively evaluated videodermoscopic images of histopathologically confirmed melanomas in 81 patients that were diagnosed and examined at the Dermatology Department, Jagiellonian University Medical College in Krakow, Poland. The dermoscopic images were acquired using videodermoscopes (Fotofinder, TeachScreen GmbH, Bad Birnbach, Germany). For every lesion a set of at least 3 images was acquired. Entire lesions were photographed using 20 \times magnification. In addition, local features of tumors were photographed using maximum 120 \times magnification. The image data were collected between 2013 and 2017. The evaluation was conducted by two dermatologists with a minimum of 6 years' experience in general dermatology and dermoscopy. For the purpose of blinding the images were anonymized. For all the evaluated tumors, the patients' data were collected, including: age (at the time of diagnosis), sex, location of the primary tumor, Breslow's depth, the histological subtype of melanoma, mitotic index and information on the presence/absence of ulceration.

The examining dermatologists evaluated the lesions assessing the presence or absence of the following dermoscopic features: white regression structures; peppering; blue-white veil; atypical blood vessels/atypical vascular structures; atypical pigment network; atypical dots and globules; irregular streaks; a multicomponent (complex) pattern; pseudopods and nodules. The definitions of listed structures are available in Table 1.

Table 1. Definitions of dermoscopic structures evaluated in the study [29–31]

Pigment network	Light-to-dark brown fishnet-like pattern appearing on pathology melanocytes at dermo-epidermal junction (melanocytes forming lines of network with dermal papillae forming "holes")
Atypical pigment network	Atypical black/gray/brown network with thickened mesh and plural irregularities
Atypical dots and globules	Asymmetrically distributed brown/ black and gray dots (≤ 0.1 mm), round and oval structures (globules) representing the accumulation of melanin (most commonly in melanocytes but sometimes also in melanophages) – most commonly in melanocytic "nests"
Blue-white veil	Unstructured areas in blue-grayish/blue-whiteish color; with ground glass appearance. Represents compact aggregation of melanocytes with concomitant orthokeratosis
Streaks	Atypical, irregular linear structures that are not connected to pigment network
White regression structures	Whiteish depigmentation (lighter than adjacent skin); scar-like structures. Represent regression structures and fibrosis in advanced melanomas
Peppering	Represent regression structures with the presence of melanophages forming a dermoscopic image of black-grayish dots
Nodules	Elevated structures within the lesion (corresponding to large blue, black and brown clods)
Atypical blood vessels/ atypical vascular structures	Pinkish erythema in regression structures/dotted and irregular linear blood vessels
Multicomponent pattern	≥ 3 areas representing different dermoscopic features in a single lesion. Usually combined with asymmetry in malignant lesions

In the study, we evaluated the association between the presence of the dermoscopic structures (listed in Table 1) and histopathological stage of melanoma – by dividing tumors into: *in situ*, thin invasive tumors (using cutoff at ≤ 1.0 mm) and thick invasive tumors (cutoff at > 1.0 mm). We also assessed the predictors in accordance with the mitotic index (0 or ≥ 1) and presence of ulceration.

Dermoscopic images of acral, nail apparatus, spitzoid and amelanotic melanomas were excluded due to differences in the dermoscopic picture of such tumors.

Results

The group of patients consisted of 44 men and 37 women aged (at the day of diagnosis) between 26 and 97 with the average being 61.4 and the median being 63.

Regarding the distribution of the lesions, 14 (17.28%) were found on the head, 37 (45.68%) on the trunk, 16 (19.75%) on the upper limbs and 14 (17.28%) on the lower limbs.

Twenty-two (27.16%) of 81 melanomas were *in situ*, and 59 (72.84%) were invasive. On pathology examina-

Table 2. Frequency of various dermoscopic features depending on the location on the skin (head, trunk, upper and lower limbs)

Parameter		Tumor location										χ^2 ; <i>p</i> -value
		Head		Trunk		Upper limbs		Lower limbs		Total		
		<i>N</i>	%	<i>N</i>	%	<i>N</i>	%	<i>N</i>	%	<i>N</i>	%	
White regression structures	Absent	2	14.29	8	21.62	1	6.25	4	28.57	15	18.52	0.94; 0.402
	Present	12	85.71	29	78.38	15	93.75	10	71.43	66	81.48	
	Total	14	100.00	37	100.00	16	100.00	14	100.00	81	100.00	
Peppering	Absent	3	21.43	19	51.35	9	56.25	9	64.29	40	49.38	5.98; 0.113
	Present	11	78.57	18	48.65	7	43.75	5	35.71	41	50.62	
	Total	14	100.00	37	100.00	16	100.00	14	100.00	81	100.00	
Blue-white veil	Absent	5	35.71	16	43.24	5	31.25	6	42.86	32	39.51	0.82; 0.844
	Present	9	64.29	21	56.76	11	68.75	8	57.14	49	60.49	
	Total	14	100.00	37	100.00	16	100.00	14	100.00	81	100.00	
Atypical blood vessels	Absent	10	71.43	20	54.05	7	43.75	7	50.00	44	54.32	2.48; 0.479
	Present	4	28.57	17	45.95	9	56.25	7	50.00	37	45.68	
	Total	14	100.00	37	100.00	16	100.00	14	100.00	81	100.00	
Atypical pigment network	Absent	8	57.14	8	21.62	8	50.00	3	21.43	27	33.33	8.75; 0.033
	Present	6	42.86	29	78.38	8	50.00	11	78.57	54	66.67	
	Total	14	100.00	37	100.00	16	100.00	14	100.00	81	100.00	
Irregular dots and globules	Absent	7	50.00	7	18.92	5	31.25	5	35.71	24	29.63	5.09; 0.165
	Present	7	50.00	30	81.08	11	68.75	9	64.29	57	70.37	
	Total	14	100.00	37	100.00	16	100.00	14	100.00	81	100.00	
Irregular streaks	Absent	8	57.14	18	48.65	6	37.50	4	28.57	36	44.44	2.92; 0.404
	Present	6	42.86	19	51.35	10	62.50	10	71.43	45	55.56	
	Total	14	100.00	37	100.00	16	100.00	14	100.00	81	100.00	
Multicomponent pattern	Absent	7	50.00	11	29.73	10	62.50	4	28.57	32	39.51	6.36; 0.095
	Present	7	50.00	26	70.27	6	37.50	10	71.43	49	60.49	
	Total	14	100.00	37	100.00	16	100.00	14	100.00	81	100.00	
Pseudopods	Absent	14	100.00	28	75.68	12	75.00	7	50.00	61	75.31	9.42; 0.024
	Present	0	0	9	24.32	4	25.00	7	50.00	20	24.69	
	Total	14	100.00	37	100.00	16	100.00	14	100.00	81	100.00	
Nodules	Absent	12	85.71	23	62.16	12	75.00	11	78.57	58	71.60	3.42; 0.332
	Present	2	14.29	14	37.84	4	25.00	3	21.43	23	28.40	
	Total	14	100.00	37	100.00	16	100.00	14	100.00	81	100.00	

Table 3. Frequency of various dermoscopic features of in situ and invasive melanomas

Variable	Invasive melanoma n (%)	Melanoma <i>in situ</i> n (%)	P-value	OR (95% CI)	Sensitivity	Specificity
White regression structures	48 (81.4)	18 (81.8)	0.962	1.03 (0.29–3.66)		
Peppering	28 (47.5)	13 (59.1)	0.352	1.60 (0.59–4.31)		
Blue-white veil	37 (62.7)	12 (54.5)	0.504	0.71 (0.26–1.92)		
Atypical blood vessels	27 (45.8)	10 (45.5)	0.980	0.99 (0.37–2.64)		
Atypical pigment network	39 (66.1)	15 (68.2)	0.860	1.10 (0.39–3.13)		
Irregular dots and globules	45 (76.3)	12 (54.5)	0.057	0.37 (0.13–1.05)		
Irregular streaks	35 (59.3)	10 (45.5)	0.264	0.57 (0.21–1.53)		
Multicomponent pattern	41 (69.5)	8 (36.4)	0.007	0.25 (0.09–0.70)	83.7	43.8
Pseudopods	18 (30.5)	2 (9.1)	0.047	0.23 (0.05–1.08)	90.0	32.8
Nodules	20 (33.9)	3 (13.6)	0.072	0.31 (0.08–1.17)		

tion in 6 (7.5%) tumors ulceration was detected and in 23 (28.4%) lesions the mitotic index was ≥ 1 .

Comparison of the prevalence of the listed dermoscopic features (Table 1) between male and female patients showed a statistically significantly higher prevalence of atypical blood vessels and a multicomponent pattern in female patients (62.2 and 73% respectively; $p < 0.005$).

Assessing the relation between evaluated dermoscopic structures and different locations of primary tumors (head, trunk, lower limbs, and upper limbs) (Table 2) we found that pseudopods were most commonly present on the lower limbs (50%), less commonly on the trunk and upper limbs (24.32% and 25% respectively; $p = 0.024$). An atypical network was described in 66.67% of all tumors, ranging between 78.57% and 78.38% on the lower limbs and trunk, and 42.86% and 50% on the head and upper limbs (Figure 1).

In situ melanomas showed a significantly lower frequency of pseudopods and multicomponent pattern

(9.1% and 36.4%) in comparison with invasive tumors – with 30.5% and 69.5% positive for pseudopods and multicomponent pattern (Table 3).

Tumors thicker than 1.0 mm showed a higher prevalence of white regression structures with 22.7% sensitivity, though 100% specificity. An atypical network was observed in 46.7% of tumors > 1.0 mm thick and in 71.2% of thinner tumors, though the difference was not statistically significant (Figure 2). In 60% of melanomas > 1.0 mm thick and 21.2% of melanomas ≤ 1.0 mm nodules were described in dermoscopy.

The study also showed a negative correlation between the positive mitotic index and an atypical network, and positive correlation between $MI \geq 1$ and nodules as well as a positive correlation for presence of ulceration and atypical blood vessels/vascular structures and nodules on dermoscopy.

Discussion

The last three decades have brought rapid development of diagnostic tools in dermato-oncology. Due to

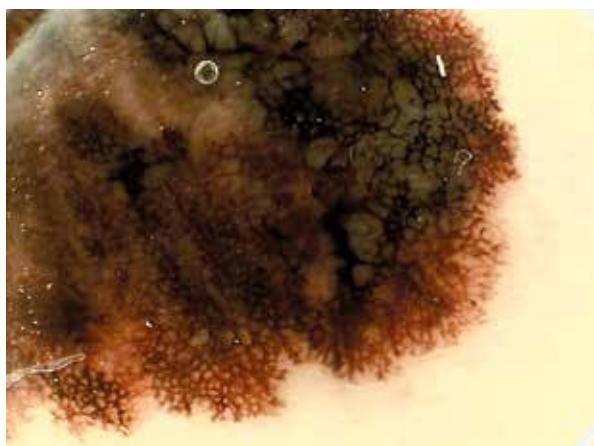

Figure 1. Atypical network and pseudopods in invasive melanoma of the lower limb

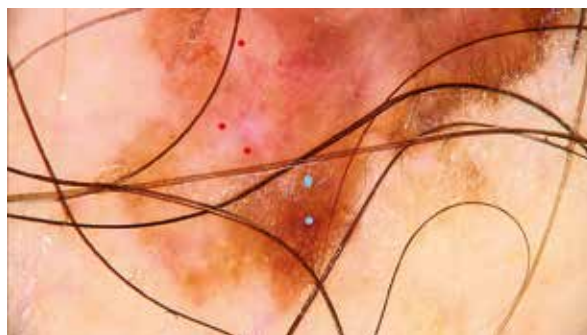

Figure 2. Atypical network (blue dots), white regression structures and atypical blood vessels (red dots) in invasive melanoma of the trunk

Table 4. Frequency of dermoscopic features in melanomas ≤ 1.0 mm and > 1.0 mm on Breslow's depth

Variable	Breslow ≤ 1.0 mm n (%)	Breslow > 1.0 mm n (%)	P-value	OR (95% CI)	Sensitivity	Specificity
White regression structures	51 (77.3)	15 (100.0)	0.041	–	22.7	100.0
Peppering	35 (53.0)	6 (40.0)	0.362	0.59 (0.19–1.85)	–	–
Blue-white veil	38 (57.6)	11 (73.3)	0.260	2.03 (0.58–7.03)	–	–
Atypical blood vessels/atypical vascular structures	28 (42.4)	9 (60.0)	0.217	2.04 (0.65–6.38)	–	–
Atypical pigment network	47 (71.2)	7 (46.7)	0.069	0.35 (0.11–1.11)	–	–
Atypical dots and globules	45 (68.2)	12 (80.0)	0.366	1.87 (0.48–7.32)	–	–
Streaks	40 (60.6)	5 (33.3)	0.055	0.33 (0.10–1.06)	–	–
Multicomponent pattern	39 (59.1)	10 (66.7)	0.588	1.38 (0.43–4.51)	–	–
Pseudopods	19 (28.8)	1 (6.7)	0.073	0.18 (0.02–1.44)	–	–
Nodules	14 (21.2)	9 (60.0)	0.003	5.57 (1.70–18.31)	39.1	89.7

Table 5. Mean Breslow's depth in melanomas divided into groups depending on the presence/absence of dermoscopic features

Variable	Traits absent ¹ Mean Breslow \pm SD	Traits present ¹ Mean Breslow \pm SD	P-value ²	OR (95% CI)	Cutpoint	Sensitivity	Specificity
White regression structures	0.35 \pm 0.30	1.10 \pm 2.64	0.255	2.41 (0.74–7.87)	–	–	–
Peppering	0.80 \pm 0.93	1.12 \pm 3.26	0.095	1.06 (0.86–1.31)	–	–	–
Blue-white veil	0.77 \pm 1.42	1.08 \pm 2.88	0.335	1.07 (0.85–1.35)	–	–	–
Atypical blood vessels/atypical vascular structures	0.62 \pm 0.88	1.37 \pm 3.40	0.457	1.25 (0.85–1.82)	–	–	–
Atypical pigment network	1.86 \pm 3.96	0.51 \pm 0.64	0.040	0.55 (0.32–0.95)	0.375	70.3	59.3
Atypical dots and globules	0.85 \pm 1.62	1.01 \pm 2.68	0.399	1.03 (0.82–1.29)	–	–	–
Streaks	1.47 \pm 3.50	0.55 \pm 0.60	0.821	0.69 (0.43–1.12)	–	–	–
Multicomponent pattern	0.77 \pm 1.45	1.08 \pm 2.87	0.176	1.07 (0.85–1.35)	–	–	–
Pseudopods	1.11 \pm 2.75	0.49 \pm 0.34	0.921	0.68 (0.34–1.38)	–	–	–
Nodules	0.57 \pm 1.03	1.93 \pm 4.11	0.030	1.52 (0.96–2.43)	0.375	60.9	53.4

¹Traits – dermoscopy features: white regression structures, peppering, blue-white veil, atypical blood vessels/atypical vascular structures, atypical pigment network, atypical dots and globules, streaks, multicomponent pattern, pseudopods, nodules. P-value – statistically significant if < 0.05 .

their accessibility, dermoscopy and videodermoscopy are the most commonly used diagnostic techniques in the early diagnosis of cutaneous melanoma [8, 32]. In order to standardize dermoscopic examinations specific diagnostic features, as well as criteria, have been described. The most popular algorithms applied in the dermoscopic diagnosis of melanoma are: pattern analysis [6], ABCD criteria [9, 33, 34], and the 7-point checklist [3, 35]. Knowing the listed criteria allows the early detection of cutaneous melanomas by an experienced dermoscopist in contrast to naked-eye examination. It would be extremely useful if it could also help clinicians to determine the tumor stage or Breslow's depth, in order to simplify the planning of excisions and possible sentinel lymph node biopsies.

In previous studies, there have been a few attempts to examine the possible correlations between the pres-

ence of distinct dermoscopic features and tumor thickness, though the results are contradictory.

In a study on 123 melanomas (including only tumors with a Breslow's depth of > 0.75), González-Álvarez *et al.* observed a correlation of dermoscopic ulcerations and blotches with positive sentinel lymph node biopsy results and the presence of an atypical pigment network with negative sentinel lymph node biopsy results [36]. Pizzichetta *et al.* examined and compared dermoscopic images of *in situ* melanomas and invasive melanomas (subdivided into two groups ≤ 0.75 mm and > 0.75 mm), finding a lower prevalence of atypical pigment network and pseudopods in thick invasive melanomas (> 0.75 mm) in comparison with *in situ* melanomas, as well as greater relative numbers of pseudopods, brown globules, gray-blue areas, and depigmentation in *in situ* lesions com-

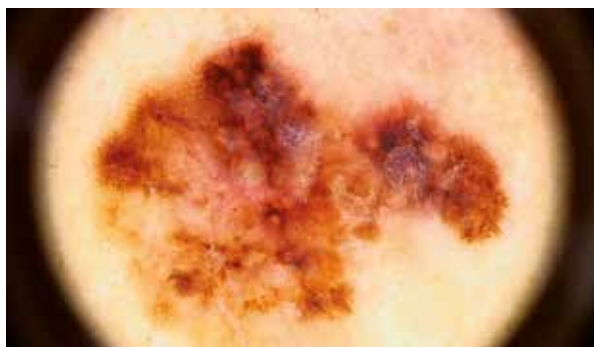

Figure 3. Multicomponent pattern in invasive melanoma of the trunk

pared with invasive melanomas with a Breslow's depth of ≤ 0.75 mm. On the other hand, Menzies *et al.*, researching the morphologic criteria of pseudopods in 80 melanomas (62 invasive and 18 *in situ*) and 159 randomly selected pigmented nonmelanomas, observed higher prevalence of the structures in invasive melanomas in comparison to *in situ* tumors. Pseudopods retained 97% specificity, though only 23% sensitivity [37]. Emiroglu *et al.*, researching only trunk melanomas (71 cases), found no correlation between dermoscopic image and Breslow's depth [38].

In our study using univariate regression analysis, we compared the prevalence of the listed dermoscopic features (Table 1) between male and female patients, and found a significantly higher prevalence of atypical blood vessels and a multicomponent pattern in female patients (62.2% and 73% respectively; $p < 0.005$). The analysis showed no significant differences in different age groups.

The χ^2 analysis was performed to assess the relation between evaluated dermoscopic structures and different locations of primary tumors (head, trunk, lower limbs, and upper limbs) (Table 2). There were no significant differences in the presence of regression, peppering, atypical blood vessels, atypical dots and globules, multicomponent pattern or nodules. Pseudopods were present in 24.69% of all evaluated tumors; most commonly they were observed on the lower limbs (50%), less commonly on the trunk and upper limbs (24.32% and 25% respectively; $p = 0.024$). An atypical network was described in 66.67% of all tumors, ranging between 78.57% and 78.38% on the lower limbs and trunk, and 42.86% and 50% on the head and upper limbs.

In order to analyze possible relationships between the presence of the listed dermoscopic features and histopathologic stage of melanomas, the Mann-Whitey *U* test and Student's *t* test were used. *In situ* melanomas were evaluated separately as well as tumors presenting Breslow's depth ≤ 1 mm and > 1 mm to check for differences in frequency of appearance of distinct dermoscopic structures. No statistically significant differences regarding the prevalence of peppering, blue-white veil, atypical

dots and globules, atypical blood vessels or streaks were noted (Table 4). *In situ* melanomas showed a significantly lower frequency of pseudopods and multicomponent pattern (9.1% and 36.4%) in comparison with invasive tumors (Figure 3) – with 30.5% and 69.5% positive for pseudopods and multicomponent pattern (Table 3).

We have calculated mean Breslow's depth in melanomas divided into groups depending on the presence/absence of dermoscopic features. Tumors with a visible atypical pigment network had a significantly lower mean Breslow's depth in comparison to melanomas presenting no atypical pigment network. Melanomas presenting with nodules, on the other hand, had greater Breslow's depth in comparison to tumors presenting no nodules on dermoscopy (Table 5).

Taking into account the guidelines updated by the American Joint Committee on Cancer (as well as many European, including Polish), we compared thick and thin melanomas assuming a cutoff point at 1.0 mm Breslow's depth. Tumors thicker than 1.0 mm showed a higher prevalence of white regression structures with 22.7% sensitivity, though 100% specificity. An atypical network was observed in 46.7% of tumors > 1.0 mm thick and in 71.2% of thinner tumors, though the difference was not statistically significant. In 60% of melanomas > 1.0 mm thick and 21.2% of melanomas ≤ 1.0 mm nodules were described in dermoscopy. Specificity of this feature was 89.7% in thick melanomas and sensitivity 39.1% ($p = 0.003$; OR = 5.57).

Considering the fact that the mitotic index was removed from AJCC guidelines in 2018, and replaced with ulceration, but is still applied in melanoma staging and grading in many European countries [14, 15, 39], we analyzed the presence of dermoscopic structures in melanomas with a negative mitotic index in comparison to melanomas with MI ≥ 1 . The Mann-Whitey *U* test showed a negative correlation between the positive mitotic index and an atypical network, and a positive correlation between MI ≥ 1 and nodules.

Controlling for ulceration in pathology, we found a positive correlation for atypical blood vessels/vascular structures and nodules with low sensitivity (13.9% and 18.2% respectively; $p < 0.05$) but high specificity.

Conclusions

The presence of an atypical network may point the examining dermatologist towards the diagnosis of thin invasive melanoma, whereas pseudopods, a multicomponent pattern, white regression structures, atypical blood vessels, and nodules suggest invasive (high stage) melanoma. Thus the presence of such dermoscopic structures should alert the examining dermatologist. Dermoscopy is a very useful method in the early diagnosis of cutaneous melanoma, especially in regard to early, non-metastatic

tumors. It may also provide some insight into the metastatic potential of detected tumors.

Conflict of interest

The authors declare no conflict of interest.

References

- Nikolaou V, Stratigos AJ. Emerging trends in the epidemiology of melanoma. *Br J Dermatol* 2014; 170: 11-9.
- Erdmann F, Lortet-Tieulent J, Schüz J, et al. International trends in the incidence of malignant melanoma 1953-2008-are recent generations at higher or lower risk? *Int J Cancer* 2013; 132: 385-400.
- Vestergaard ME, Macaskill P, Holt PE, Menzies SW. Dermoscopy compared with naked eye examination for the diagnosis of primary melanoma: a meta-analysis of studies performed in a clinical setting. *Br J Dermatol* 2008; 159: 669-76.
- Stolz W, Bilek P, Landthaler M, et al. Skin surface microscopy. *Lancet* 1989; 334: 864-5.
- Braun RP, Rabinovitz HS, Oliviero M, et al. Dermoscopy of pigmented skin lesions. *J Am Acad Dermatol* 2005; 52: 109-21.
- Pehamberger H, Steiner A, Wolff K. In vivo epiluminescence microscopy of pigmented skin lesions. I. Pattern analysis of pigmented skin lesions. *J Am Acad Dermatol* 1987; 17: 571-83.
- Carli P, De Giorgi V, Crocetti E, et al. Improvement of malignant/benign ratio in excised melanocytic lesions in the "dermoscopy era": a retrospective study 1997-2001. *Br J Dermatol* 2004; 150: 687-92.
- Sheu SL, Cho HG, Nord KM. Videodermoscopy as a novel tool for dermatologic education. *Cutis* 2017; 100: E25-7.
- Thomas L, Tranchand P, Berard F, et al. Semiological value of ABCDE criteria in the diagnosis of cutaneous pigmented tumors. *Dermatology* 1998; 197: 11-7.
- Russo T, Piccolo V, Ferrara G, et al. Dermoscopy pathology correlation in melanoma. *J Dermatol* 2017; 44: 507-14.
- Argenziano G, Fabbrocini G, Carli P, et al. Epiluminescence microscopy for the diagnosis of doubtful melanocytic skin lesions. *Arch Dermatol* 1998; 134: 1563-70.
- Rao BK, Marghoob AA, Stolz W, et al. Can early malignant melanoma be differentiated from atypical melanocytic nevi by in vivo techniques? *Ski Res Technol* 1997; 3: 8-14.
- Breslow A, Washington G. Thickness, cross-sectional areas and depth of invasion in the prognosis of cutaneous melanoma. <https://www.ncbi.nlm.nih.gov/pmc/articles/PMC1397358/pdf/annsur00406-0132.pdf>. Accessed September 15, 2018.
- Key Changes in the AJCC Eighth Edition Melanoma Staging System – SkinCancer.org. <https://www.skincancer.org/publications/the-melanoma-letter/2018-vol-36-no-1/ajcc-staging-system>. Accessed September 15, 2018.
- Rutkowski P, Wysocki JP, Nasierowska-Guttmejer A, et al. Cutaneous melanoma – guidelines for diagnostics and therapy in 2016. *Dermatol Rev* 2016; 102: 1-18.
- Fleming MD, Galan A, Gastman B, et al. Aim at Melanoma NCCN Guidelines Version 3.2018 Melanoma.; 2018. https://www.nccn.org/professionals/physician_gls/PDF/melanoma.pdf. Accessed September 17, 2018.
- Koseła H, Świtaj T, Rutkowski P, et al. Przypadki kliniczne chorych na zaawansowane czerniaki leczonych ipilimumabem. *Onkol Prakt Klin* 2015; 11: A1-8.
- Crocetti E, Mallone S, Robsahm TE, et al. Survival of patients with skin melanoma in Europe increases further: results of the EUROCARE-5 study. *Eur J Cancer* 2015; 51: 2179-90.
- Survival Rates for Melanoma Skin Cancer, by Stage. <https://www.cancer.org/cancer/melanoma-skin-cancer/detection-diagnosis-staging/survival-rates-for-melanoma-skin-cancer-by-stage.html>. Accessed September 17, 2018.
- Balch CM, Soong SJ, Gershenwald JE, et al. Prognostic factors analysis of 17,600 melanoma patients: validation of the American Joint Committee on Cancer Melanoma Staging System. *J Clin Oncol* 2001; 19: 3622-34.
- Wielowieyska-Szybińska D, Białek-Galas K, Podolec K, Wojas-Pelc A. The use of reflectance confocal microscopy for examination of benign and malignant skin tumors. *Postep Dermatol Alergol* 2014; 31: 380-7.
- Güitera P, Pellacani G, Crotty KA, et al. The impact of in vivo reflectance confocal microscopy on the diagnostic accuracy of lentigo maligna and equivocal pigmented and nonpigmented macules of the face. *J Invest Dermatol* 2010; 130: 2080-91.
- Longo C, Moscarella E, Argenziano G, et al. Reflectance confocal microscopy in the diagnosis of solitary pink skin tumours: review of diagnostic clues. *Br J Dermatol* 2015; 173: 31-41.
- Pellacani G, Pepe P, Casari A, Longo C. Reflectance confocal microscopy as a second-level examination in skin oncology improves diagnostic accuracy and saves unnecessary excisions: a longitudinal prospective study. *Br J Dermatol* 2014; 171: 1044-51.
- De Carvalho N, Welzel J, Schuh S, et al. The vascular morphology of melanoma is related to Breslow index: an in vivo study with dynamic optical coherence tomography. *Exp Dermatol* 2018; 27: 1280-6.
- Borsari S, Pampena R, Benati E, et al. In vivo dermoscopic and confocal microscopy multistep algorithm to detect in situ melanomas. *Br J Dermatol* 2018; 179: 163-72.
- Ferrari B, Pupelli G, Farnetani F, et al. Dermoscopic difficult lesions: an objective evaluation of reflectance confocal microscopy impact for accurate diagnosis. *J Eur Acad Dermatol Venereol* 2015; 29: 1135-40.
- Serban ED, Farnetani F, Pellacani G, Constantin MM. Role of in vivo reflectance confocal microscopy in the analysis of melanocytic lesions. *Acta Dermatovenerol Croat* 2018; 26: 64-7.
- Kittler H, Marghoob AA, Argenziano G, et al. Standardization of terminology in dermoscopy/dermatoscopy: results of the third consensus conference of the International Society of Dermoscopy HHS Public Access. *J Am Acad Dermatol* 2016; 74: 1093-106.
- Micantonio T, Neri L, Longo C, et al. A new dermoscopic algorithm for the differential diagnosis of facial lentigo maligna and pigmented actinic keratosis. *Eur J Dermatol* 2018; 28: 162-8.
- Russo T, Piccolo V, Ferrara G, et al. Dermoscopy pathology correlation in melanoma. *J Dermatol* 2017; 44: 507-14.
- Salerni G, Carrera C, Lovatto L, et al. Benefits of total body photography and digital dermatoscopy ("two-step method of digital follow-up") in the early diagnosis of melanoma in patients at high risk for melanoma. *J Am Acad Dermatol* 2012; 67: e17-27.
- Nachbar F, Stolz W, Merkle T, et al. The ABCD rule of dermatoscopy. High prospective value in the diagnosis of doubtful melanocytic skin lesions. *J Am Acad Dermatol* 1994; 30: 551-9.

34. Rigel DS, Russak J, Friedman R. The evolution of melanoma diagnosis: 25 years beyond the ABCDs. *CA Cancer J Clin* 2010; 60: 301-16.
35. Menzies SW. A method for the diagnosis of primary cutaneous melanoma using surface microscopy. *Dermatol Clin* 2001; 19: 299-305.
36. González-Álvarez T, Carrera C, Bennassar A, et al. Dermoscopy structures as predictors of sentinel lymph node positivity in cutaneous melanoma. *Br J Dermatol* 2015; 172: 1269-77.
37. Menzies SW, Crotty KA, McCarthy WH. The morphologic criteria of the pseudopod in surface microscopy. *Arch Dermatol* 1995; 131: 436-40.
38. Emiroglu N, Cengiz FP, Hofmann-Wellenhof R. Dermoscopic and clinical features of trunk melanomas. *Adv Dermatol Allergol* 2014; 31: 362-7.
39. Gershenwald JE, Scolyer RA, Hess KR, et al. Melanoma staging: evidence-based changes in the American Joint Committee on Cancer eighth edition cancer staging manual. *CA Cancer J Clin* 2017; 67: 472-92.