

# Metachronous skin cancers as an indicator of a posttransplant solid tumor in a kidney recipient

Piotr Centkowski<sup>1</sup>, Eve Chowaniec<sup>1</sup>, Krzysztof Okoń<sup>2</sup>,  
Dariusz Adamek<sup>2</sup>, Marek Kuźniewski<sup>1</sup>, Katarzyna Krzanowska<sup>1</sup>

<sup>1</sup> Department of Nephrology, Jagiellonian University Medical College, Kraków, Poland

<sup>2</sup> Department of Clinical and Experimental Pathomorphology, Jagiellonian University Medical College, Kraków, Poland

We present a case of a 66-year-old female smoker with terminal kidney failure since August 2014 in the course of polycystic kidney disease, 4 years after kidney transplant (May 2015), and receiving triple-drug immunosuppression (tacrolimus + glucocorticoid + mycophenolate mofetil). Additionally, the patient had 5 metachronous skin cancers and concomitant primary pulmonary adenocarcinoma. One year after the transplant surgery, she developed a skin lesion on her right lower leg (irregular, beige-white, of 1.5 cm in diameter), which was excised in July 2016. Histopathologic examination confirmed cutaneous squamous cell carcinoma (SCC). Other clinically overt skin lesions appeared in August 2017 (on the right forearm, 2.4 cm × 1.5 cm) and July–August 2018

(on the left elbow, **FIGURE 1A–1D**; on the right hand, 1.1 cm × 0.9 cm). All these lesions were excised with free margins, and histopathologic results confirmed basal cell carcinoma, SCC in situ, and well-differentiated (G1) SCC. The lesions were located at sites exposed to ultraviolet radiation. In September 2018, another skin lesion developed, in the left shoulder area. The tumor grew rapidly, and in February 2019, it reached the size of 10 cm × 10 cm × 5 cm. It was surgically removed, and a histopathologic examination revealed a keratoacanthoma (**FIGURE 1A–1D**). During the follow-up, the patient was in good general condition. As the patient was on triple immunosuppressive therapy, she was closely monitored for cancer, but no other proliferative lesions were revealed.



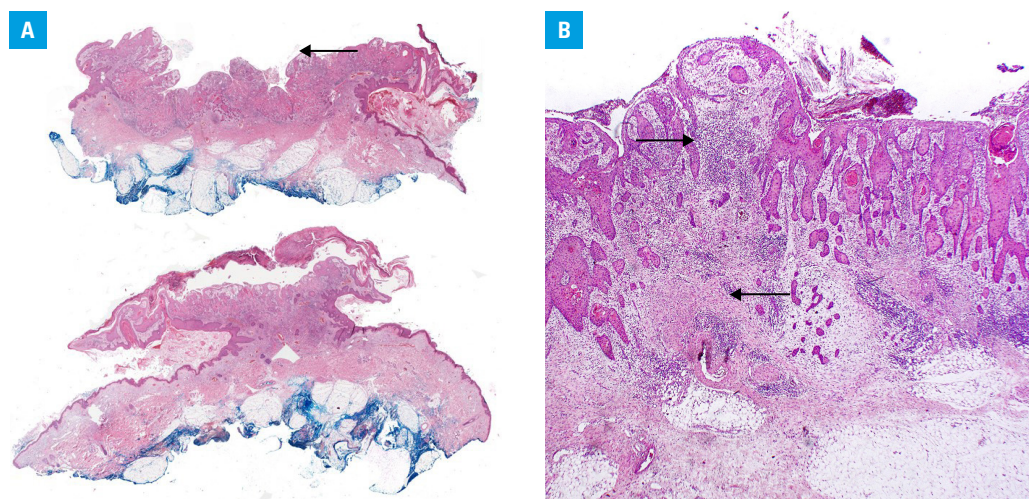

**FIGURE 1** Keratoacanthoma: **A** – a crater-like growth pattern may be noted (arrows); hematoxylin and eosin staining, magnification ×100; **B** – endophytic proliferation of the squamous epithelium accompanied by fibrosis and chronic inflammatory infiltrate (arrows); hematoxylin and eosin staining, magnification ×400

Correspondence to:  
Katarzyna Krzanowska, MD, PhD,  
Department of Nephrology,  
Jagiellonian University Medical  
College, ul. Jakubowskiego 2,  
30-688 Kraków, Poland,  
phone: +48 12 424 78 00,  
email: kasiakrzanowska@op.pl  
Received: October 6, 2019.  
Revision accepted:  
October 24, 2019.  
Published online: November 4, 2019.  
Pol Arch Intern Med. 2020;  
130 (1): 70–71  
doi:10.20452/pamw.15047  
Copyright by Medycyna Praktyczna,  
Kraków 2020

## FIGURE 1

Keratoacanthoma:

**C** – a very well differentiated squamous keratinizing epithelium (arrows) with mild nuclear atypia; hematoxylin and eosin staining, magnification  $\times 200$ ;  
**D** – original image of the lesion; elevated borders and a depressed center filled with keratin may be noted.



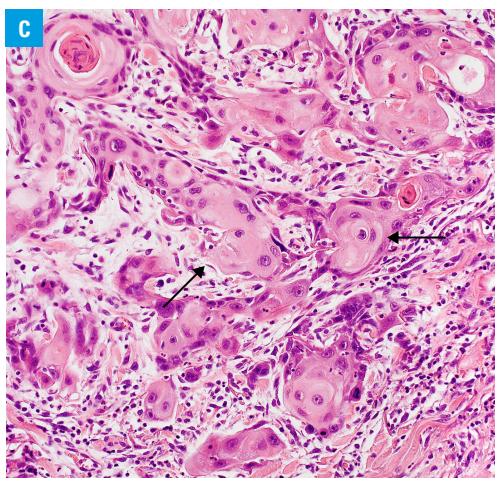

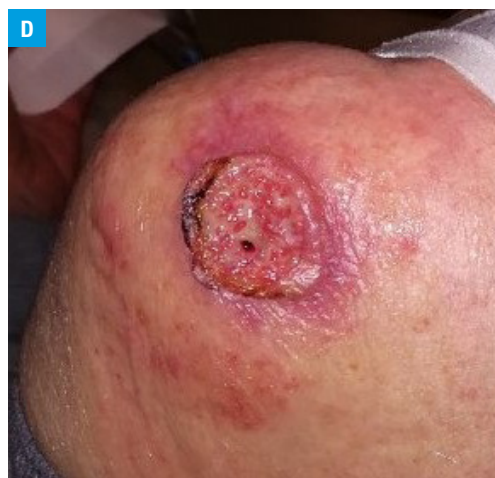

In early April 2019, the patient developed bronchitis followed by bronchopneumonia. As there was no improvement of pneumonia, a lung computed tomography scan was performed, which revealed numerous coin lesions in both lungs. Due to the advanced stage of the process, diagnostic procedures were limited to cytology of pleural fluid and talc pleurodesis. Histopathology revealed lung adenocarcinoma with the p40(–), TTF-1(+++) pattern. The patient died 2 weeks later due to respiratory insufficiency.

Basal cell carcinoma, cutaneous SCC, and keratoacanthoma are common nonmelanoma skin cancers. It was reported that immunosuppressive agents used after an organ transplant reduce the antitumor effect of immune cells, thus increasing the risk of skin cancer, as compared with healthy population.<sup>1</sup> Of note, the symptom of spontaneous pain or pain on touching, which is not common in the general population, is a significant indicator of the invasive form of SCC.<sup>2,3</sup> In our case, a primary pulmonary adenocarcinoma developed in a smoking patient 4 years post-transplant. The presence of a keratoacanthoma in transplant recipients should prompt physicians to perform cancer screening, because this tumor is associated with a higher risk of posttransplant malignancy and death.<sup>4,5</sup>

## ARTICLE INFORMATION

**CONFLICT OF INTEREST** None declared.

**OPEN ACCESS** This is an Open Access article distributed under the terms of the Creative Commons Attribution-NonCommercial-ShareAlike 4.0 International License (CC BY-NC-SA 4.0), allowing third parties to copy and redistribute the material in any medium or format and to remix, transform, and build upon the material, provided the original work is properly cited, distributed under the same license, and used for noncommercial purposes only. For commercial use, please contact the journal office at pamw@mp.pl.

**HOW TO CITE** Centkowski P, Chowaniec E, Okoń K, et al. Metachronous skin cancers as an indicator of a posttransplant solid tumor in a kidney recipient. *Pol Arch Intern Med.* 2020; 130: 70-71. doi:10.20452/pamw.15047

## REFERENCES

- 1 Mittal A, Colegio OR. Skin cancers in organ transplant recipients. *Am J Transplant.* 2017; 17: 2509-2530. [↗](#)
- 2 Oh CC, Hofbauer GFL, Serra AL, et al. Painful skin lesions and squamous cell carcinoma predict overall mortality risk in organ transplant recipients: a cohort study. *Br J Dermatol.* 2017; 176: 1179-1186. [↗](#)
- 3 Bouwes Bavinck JN, Harwood CA, Genders RE, et al. Pain identifies squamous cell carcinoma in organ transplant recipients: the SCOPE-ITSCC PAIN study. *Am J Transplant.* 2014; 14: 668-676. [↗](#)
- 4 Marcil I, Stern RS. Risk of developing a subsequent nonmelanoma skin cancer in patients with a history of nonmelanoma skin cancer: a critical review of the literature and meta-analysis. *Arch Dermatol.* 2000; 136: 1524-1530. [↗](#)
- 5 Kang W, Sampaio MS, Huang E, Bunnapradist S. Association of pretransplant skin cancer with posttransplant malignancy, graft failure and death in kidney transplant recipients. *Transplantation.* 2017; 101: 1303-1309. [↗](#)