

Endovascular management of carotid and vertebral artery dissections with new generation double-mesh stent and protection systems – single-center early and midterm results

Paweł Latacz¹, Marian Simka², Paweł Brzegowy³, Agnieszka Słowik¹, Tadeusz Popiela³

¹Department of Neurology, Jagiellonian University Medical College, Krakow, Poland

²Department of Anatomy, University of Opole, Opole, Poland

³Chair of Radiology, Jagiellonian University Medical College, Krakow, Poland

Adv Interv Cardiol 2019; 15, 3 (57): 321–327

DOI: <https://doi.org/10.5114/aic.2019.84409>

Abstract

Introduction: Symptomatic dissections (SD) of cervical arteries are still a therapeutic problem. Although endovascular management (EM) is currently a preferred method of treatment of SD, complications associated with this method of treatment in published reports are quite frequent (3–16%).

Aim: In this retrospective study we analyzed the results of EM with novel, double-mesh stent and protection systems (PS) for SD of the internal carotid (IC) or vertebral arteries (VA) that coexisted with hemodynamically significant stenosis or aneurysmatic dilatation of the dissected artery.

Material and methods: We evaluated the results of EM in 19 patients (men 15, median age: 55, range: 25–83), presenting with SD of the IC or VA with coexisting stenosis and/or aneurysmatic dilatation of the artery in segments C1–C5 of IC or V0–V4 of VA. Twelve patients had a stroke, 6 TIA, and 3 patients a headache and/or a neck pain with Horner syndrome. Stents and PS were tailored according to the location, length of dissection and coexisting stenotic or aneurysmatic lesions.

Results: There were no new strokes, in-hospital deaths or other serious morbidities during the procedure and postprocedural hospital stay. There were no fatalities during 6–40 months of follow-up. In control angiographies performed after interventions all patients demonstrated a patent target artery, complete coverage of the dissection and aneurysm by stents and no new lesions in the area of the previous dissection.

Conclusions: The results of this study indicate that EM of SD of IC and VA with the new stents and PS is safe and effective with good early and midterm results.

Key words: carotid artery, dissection, protection system, double-mesh stent.

Summary

Interventional treatment of carotid dissection is related, according to available literature, with a complication rate of up to 13%, and the incidence of occlusion in the C2–C5 segment of the carotid artery, after the use of stents dedicated to the treatment of intracranial aneurysms, can reach 10–18% (during 6–12 months of follow-up). In order to reduce the incidence of periprocedural complications, there were used protection systems (distal and proximal) and a new generation of flexible, double-mesh stents, allowing them to be introduced into the C4–C4 segment of the carotid artery or distal part of the vertebral artery. This study shows that the use of protection systems and the new double-mesh stents is a safe method with good early and midterm results (up to 40 months), with the effect of a flow-diverter stent.

Introduction

Carotid dissection is a relatively rare disorder and occurs in 3 individuals out of 100,000 people per year [1–3]. It can be asymptomatic, but in 20% of patients, primarily

those younger than 45 years, it results in cerebral events including strokes [4]. Most often dissection affects the internal carotid artery and is asymptomatic or associated with minor neurologic sequelae, such as cervical pain,

Corresponding author:

Paweł Latacz MD, PhD, Department of Neurology, Jagiellonian University Medical College, 3 Botaniczna St, 31-503 Krakow, Poland, phone: +48 501 730 853, e-mail: pawlat@me.com

Received: 2.01.2019, **accepted:** 21.03.2019.

headache or Horner's syndrome. Cerebral ischemic events are less common. In most cases the clinical course of carotid dissection is benign and symptoms resolve after pharmacological treatment. There is, however, a group of patients presenting with the signs of cerebral ischemia, which is usually due to embolization or significant stenosis of the dissected artery. These patients, regardless of the cause of dissection (associated with atherosclerosis, post-traumatic or iatrogenic), constitute a large therapeutic challenge, especially if the dissection is localized in the cavernous (C4) or more distal segments of the internal carotid artery. Prior to introduction of endovascular management of such lesions, a full neurological recovery was only seen in a small percentage of patients [5]. Currently endovascular angioplasty and stenting is becoming a preferred method of treatments of carotid dissections [1–4, 6]. In a large meta-analysis published in 2016, endovascular management was found to be more effective than open surgical repair, with an acceptable frequency of serious adverse events [7, 8]. We analyzed our experience in the management of carotid and vertebral dissections to assess the effectiveness of stenting with use of new-generation stents and protection systems [9].

Aim

In this retrospective study we analyzed the efficacy and safety of treatment of symptomatic dissections of the internal carotid or vertebral arteries that coexisted with hemodynamically significant stenosis or aneurysmatic dilatation of the dissected artery with use of the new-generation double-mesh stents (which can be used as a flow-diverting device excluding aneurysmatic dilatation) with protection systems.

Material and methods

From May 2015 to February 2018 a total of 19 patients (15 men, age range: 25–83, median: 55 years) were

scheduled for endovascular treatment according to the algorithm in our hospital (Figure 1) with symptomatic dissection of the internal carotid or vertebral arteries with coexisting stenosis and/or aneurysmatic dilatation of the artery. The detailed inclusion and exclusion criteria are outlined in Table I.

Spontaneous dissection occurred in 16 patients (including one with vertebral artery occlusion), traumatic disease in 2 patients and 1 in the iatrogenic mechanism.

In the analyzed patients, 12 (63%) patients suffered a stroke (in 2 patients in the course of the dissection there was acute occlusion of the internal carotid artery (ICA), 6 (32%) patients had transient cerebral ischemia and in 3 (16%) there was head or neck pain with Horner syndrome symptoms).

As a preliminary imaging examination, an ultrasound examination was used, then the presence of lesions in all patients was confirmed by angiotomographic (CT) examination. The study was aimed at assessing the aorta and cervical arteries, including segments not available for the ultrasound examination.

The aortic arch was of type I in 12 cases, type II in 7, and type III in 2 patients. Bilateral stenosis of the carotid artery was found in 3 (16%), and occlusion was confirmed in 2 patients. Clinical characteristics of patients are given in Table II.

The primary endpoint was the proportion of patients who had new a stroke (different from the preprocedural event or exacerbation of preprocedural stroke) or a stroke-related death. We included all types of strokes, both ipsi- and contralateral, as well as minor, major and fatal strokes. The secondary endpoint was the proportion of patients who had reocclusion or death that was not caused by the stroke. In addition, we assessed technical feasibility of endovascular repair of carotid and vertebral dissections, and also safety and feasibility of stent im-

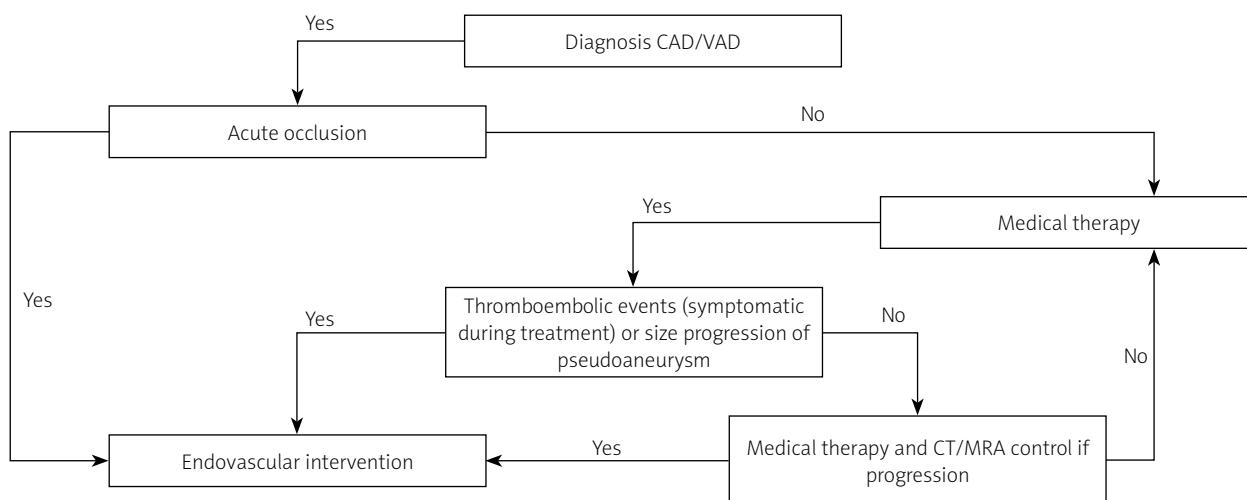

Figure 1. Algorithm management of patients with dissection of carotid and vertebral arteries in our hospital

CAD – carotid artery dissection, VAD – vertebral artery dissection.

plantation in the intracranial portion of the internal carotid artery.

Standard preprocedural management of patients comprised multidisciplinary assessment, including neurological, neuroradiological and vascular consultations. Potential risks and benefits associated with the planned procedure were discussed with patients, and all of them gave their written informed consent. Details of the endovascular procedure are described in the next part of this paper. Neurological assessment was performed at least once before the procedure and on postprocedural day 1–2. Follow-ups were performed on the day of the procedure, and then after 1, 3, 6 and every 6 months (on an outpatient basis). Control CT angiographies or arteriography were performed 3 or 6, 12 and 24 months after endovascular repair. In all patients dual antiplatelet therapy was initiated 3–1 days before the day of the procedure. Periprocedurally, patients received unfractionated heparin at a dose of 100 U/kg. Patients were discharged home 3–5 days (except for patients with acute stroke) after the procedure, with the recommendation of dual antiplatelet therapy (aspirin + clopidogrel or ticagrelor) for at least 30 days, optimally for 3–6 months, or, in patients presenting with dissections which were longer than 60 mm, up to 12 months (Table III).

Endovascular techniques

The femoral artery was the preferred access site and it was used in 17 (89%) patients, while radial access was used in 2 patients. Stents and protection systems were tailored according to the specific patient and angioarchitecture of the dissection, particularly to its location, length and coexisting stenotic or aneurysmatic lesions (Table III).

Usually, for the management of carotid dissections, we used the Precise (Cordis, Fremont, CA, USA), the RoadSaver (Terumo, Tokyo, Japan) or the Carotid Wallstent (Boston Scientific, Natick, MA, USA) stents. As a protection system we used either the Mo.Ma Ultra 8F (Medtronic, Minneapolis, MN, USA) proximal device and Cello catheter (Covidien, ev3 Endovascular, Inc., Plymouth, MN, USA), or distal protection filters, such as the Spider-FX Embolic Protection Device (Covidien, ev3 Endovascular, Inc., Plymouth, MN, USA) and the Emboshield NAV⁶ Embolic Protection System (Abbott Vascular, Abbott Park, IL, USA). In the case of distal lesions or large aneurysms of a cervical portion of the carotid artery we used the following stents: the RoadSaver and the Leo-Baby (Balt Extrusion, France) self-expanding stents. Since a stenosis associated with dissection is simply the result of a false lumen and intimal flap, self-expanding closed-cell stents (RoadSaver or Leo-Baby stents) are usually sufficient to address lesions located in the upper part of the neck. We used protection systems in all patients.

Table I. Inclusion and exclusion criteria for patients with dissection

Inclusion criteria
1. Dissection in the common, internal or vertebral carotid artery with significant stenosis and/or pseudoaneurysm with neurological symptoms as a result of hypoperfusion or ischemia in the thromboembolic mechanism
2. Progression of stenosis within the dissection or a size of the false aneurysm found in the control imaging studies (ultrasound examine, angiotomography (CT), digital subtraction angiography (DSA))
3. Recurrent thromboembolic events with a starting point in the dissection located in the common, internal carotid artery (in the segment from C1 to C5) or in the vertebral artery in segments from V0 to V3, occurring despite the optimal clotting therapy
4. The technical possibility of a common, internal or vertebral carotid angioplasty procedure
Exclusion criteria
1. The condition of the patient's limbs or the presence of an accompanying disease in which a revascularization procedure would be inappropriate; an accompanying disease which is a contraindication to the procedure
2. Extensive ipsilateral or disabling stroke, ischemic ipsilateral stroke progressing to hemorrhagic one within 60 days, or decreased brain, dementia, multiple lacunar infarct
3. Healing dissection, dissection without critical stenosis and no signs of progression or asymptomatic dissection during anticoagulation treatment
4. Recognized allergy or hypersensitivity to acetylsalicylic acid, clopidogrel and ticagrelor
5. Hypersensitivity to contrast agents that do not give satisfactory treatment before surgery
6. Pregnant and reproductive women who do not use effective contraception
7. Target change in a chronic total occlusion of considerable length and/or a continuous, heavy calcification or very winding common and internal carotid arteries
8. An active inflammatory process at the site of the planned injection

Table II. Demographic, clinical and diagnostic data, and endovascular interventions (*n* = 19)

Parameter	<i>N</i> (%) or mean \pm SD
Age [years]	55.7 \pm 16.6
Patient older than 80 years	3 (16)
Male patients	15 (79)
Risk factors:	
Stable coronary heart disease	4 (21)
Arterial hypertension	6 (32)
Diabetes mellitus	3 (16)
Dyslipidemia	7 (37)
Cigarette smoking	3 (16)
Renal impairment	2 (10)
Peripheral artery disease	2 (10)
History of percutaneous coronary angioplasty	4 (21)
History of coronary artery bypass graft surgery	2 (10)
History of myocardial infarction	2 (10)

Table III. Location of dissections

No.	Loc. of DIS	% of stenosis	Affected segment of artery	Length of DIS [mm]	PA	Device	DAPT	Time of DAPT	Type of control
1	L ICA	99	C1-C2	25	Yes	S, RS	A, C	6	U, CT
2	R ICA	90	C1	22	Yes	S, RS	A, C	6	U
3	R ICA	85	C1-C2	27	Yes	E, RS	A, C	6	U
4	R ICA	85	C1	25	Yes	E, RS	A, C	3	C
5	L ICA	100 (A)	C3	40	Yes	M, P, P, CW	A, C	12	C, D
6	L ICA	99	C1-C2	59	Yes	S, RS, CW	A, C	12	C, D
7	L ICA	90	C1-C5	106	Yes	M, P, LB	A, C	12	C, D
8	L ICA	99	C1-C3	52	Yes	M, P, P	A, C	6	U, C
9	R ICA	80	C3	32	Yes	C, P, P	A, C	6	C
10	R ICA	99	C1-C3	52	Yes	S, RS	A, C	6	U, D
11	R ICA	100 (A)	C1-C3	72	Yes	S, RS	A, C	12	U, D
12	L VA	70	V3 and V1	31 and 27	Yes	S, LB, RS	A, C	6	C, D
13	R ICA	99	C1-C3	99	No	M, RS 2×	A, C	12	D, C
14	R ICA	40	C3	28	Yes	M, RS	A, T	6	C, D
15	L ICA	99	C1-C3	90	No	M, RS 2×	A, T	12	C, D
16	R ICA	99	C-C3	80	Yes	S, LB, RS	A, T	6	C, D
17	L ICA	60	C1, C3	60	Yes	S, RS 2×	A, T	6	C
18	R ICA	50	C2-C3	28	Yes	S, RS	A, T	6	C, D
19	L ICA	100 (A)	C1-C4	106	Yes	C, RS 2×	A, T	12	C, D

Loc. of DIS – location of dissection, ICA – internal carotid artery, VA – vertebral artery, C1 – cervical segment of ICA, C2 – petrous segment of ICA, C3 – lacerum segment of ICA, C5 – clinoid segment of ICA, V1 – preforaminal segment of vertebral artery, V3 – suboccipital part of vertebral artery, DIS – dissection, PA – pseudoaneurysm, DAPT – dual antiplatelet therapy. (A) – acute occlusion with neurologic symptoms, device – protection system, type of stents (S – SpiderFX Embolic Protection Device, E – Emboshield NAV6 Embolic Protection System, M – Mo.Ma 8F, C – Cello, P – Precise stent, CW – Carotid Wallstent stent, RS – RoadSaver stent, LB – Leo-Baby), A – acetylsalicylic acid, C – clopidogrel, T – ticagrelor, type of control (U – ultrasound, C – CT angio, D – angiography).

Results

Eighteen patients presented with dissections of the internal carotid artery and 1 patient with a dissected vertebral artery. Length of lesions varied from 22 to 156 mm (mean: 60.1 ± 38.7 mm). In 16 patients dissections coexisted with aneurysmatic dilatation of the artery, with maximal diameter of such an aneurysm 3–18 mm (mean: 6.6 ± 2.6 mm). Details are presented in Table III. Out of these 19 patients, in 8 (42%) patients, considering morphology of the lesion and overall clinical picture, we performed endovascular interventions without an attempt to treat them conservatively (this included 2 patients in whom we performed urgent endovascular procedures due to acute occlusion of the internal carotid artery, other patients were managed as quick as possible, usually within 7–30 days from the first symptoms). The remaining 11 (58%) patients were initially managed conservatively and the decision to address the dissection endovascularly resulted from clinical worsening due to:

recurrent cerebral embolism in 6 patients, progression of stenosis in 3 patients and progression of pseudoaneurysm in 2 of them (Figure 2).

In 8 patients it was possible to repair the dissection using only one stent, in 10 patients we used two stents and in 1 patients three stents (Table III).

In 8 patients, proximal protection was used, in 6 patients Mo.Ma (Medtronic, Minneapolis, MN, USA), in 2 the Cello system (Covidien, ev3 Endovascular, Inc., Plymouth, MN, USA), in 9 patients the SpiderFX distal protection system Embolic Protection Device (Covidien, ev3 Endovascular, Inc., Plymouth, MN, USA), and in 2 the Emboshield NAV6 Embolic Protection System (System (Abbott Vascular, Abbott Park, IL, USA). Out of 19 patients in whom a protection system was used, in 7 of them filters captured embolic debris (in 3 patients a lot of debris).

When the proximal protection system was used, mean duration of the proximal protection was 9.26 ± 2.3 min, and all patients well tolerated the protection. In

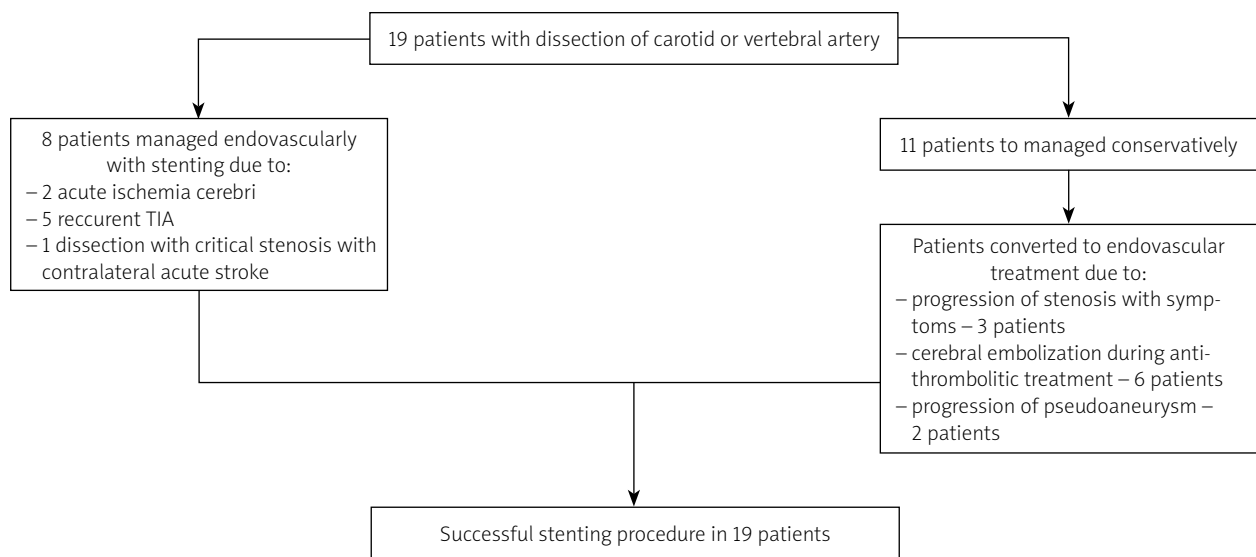

Figure 2. Treatment plan and qualification for interventional treatment of patients with carotid or vertebral arteries dissection

15 patients presenting with pseudoaneurysms, a total of 19 double-mesh RoadSaver stents were implanted as flow-diverting devices (Table III), in order to cover the entire dissection and exclude blood flow from aneurysmatic lesions.

There were no technical failures or adverse events associated with endovascular procedures. Also, there were no in-hospital deaths, new neurological events or other serious morbidities during the procedure and postprocedural hospital stay. Patients presenting with neurological deficits prior to intervention improved after endovascular repair and this improvement was maintained at hospital discharge. There were no fatalities during 6–40 months of follow-up.

In the follow-up imaging tests, the correct apposition, complete coverage of the lesions, and full closure of the pseudoaneurysm (effect of the flow-diverter stent) were confirmed.

Discussion

Conservative management of dissected carotid arteries, comprising anticoagulation or antiplatelet therapy, results in quite good clinical outcomes. Although reported recanalization rates with hemodynamically sufficient flow through the affected artery are at the level of 50% and reocclusions are frequent [10, 11], Kremer *et al.* reported a 0.7% annual rate of recurrent ipsilateral stroke in patients with a permanently occluded dissected carotid artery and 0.3% in patients with a recanalized artery [12]. In the CADISS study that evaluated results of treatment in 250 patients with cervical dissection, there was 2% incidence of recurrent strokes [13]. Multiple dissections and dissection of the carotid artery were associated with poorer prognosis [14, 15].

Yet, a failed medical treatment in selected patients is an indication for endovascular repair of the dissection

[16–18]. It is currently assumed that standard indications for endovascular intervention comprise recurrent ischemic events, high-grade stenosis within dissection with significantly limited flow, expanding pseudoaneurysm associated with dissection and occlusion or high-grade stenosis of the contralateral internal carotid artery. Still, endovascular management of cervical dissections can be associated with high rates of serious adverse events. The incidence of these complications in published reports was as high as 3–16% [7, 18, 19]. Adverse events were less frequent in patients with traumatic dissections [19]. Rates of serious adverse events associated with endovascular management of cervical dissection are significantly higher than those in patients undergoing carotid or vertebral artery stenting for atherosclerotic stenosis. Interestingly, although cerebral embolism is the most frequent cause of serious adverse events associated with cervical dissections, protection systems were used rather infrequently during endovascular repair of these lesions. In the study published by Cohen *et al.* only 13% of the patients were managed under distal protection [20]. Malek *et al.* [21] did not use protection at all, and in the work of Edgell *et al.* it was emphasized that the introduction of the protection system may lead to progression of dissection [22]. In our study, the system of protection was used in all patients, and in 42% of the patients the proximal protection system (PSP) was used.

In contrast to the above-cited studies, in our patients endovascular repair of the dissections was uneventful.

Martinelli *et al.* obtained similarly good results in a study where all patients were treated endovascularly under distal protection [23]. In our work both types of protection were used: proximal and distal. The PSP is the system of choice, protecting cerebral tissue from embolization from the very beginning of the procedure, and

was used mainly in the case of long lesions, including 2 and more segments. In other cases, a distal protection was used, mainly the Spider system (Medtronic), which allows for the use of any guidewire. In both groups of patients, no neurological events occurred, neither during hospital stay nor during follow-up.

Additionally, in our work, in 15 patients we used a new generation of double-mesh stents. Their uniqueness, in comparison with previously used stents, included low profile and high flexibility, allowing the device to be inserted into segments previously unavailable for other types of stents. Also, such a double mesh stent acted as a flow-diverter stent allowing a thrombotic closure of the aneurysm. Other authors reported the use of other stents in the segments C2-C5 [7, 24]. This translated into a relatively high percentage of reocclusions of these stents, due to their low radial force, and unpredictable effects of geometry changes of these stent that were dedicated to the treatment of lesions in the arteries, which are not subject to shape changes [7, 24]. The used RoadSaver stents, as stents dedicated to the treatment of atherosclerotic lesions, had adequate radial force, and additionally, due to the dense braid mesh, they exhibit the function of a flow-diverter stent, which allows them to be used in lesions with coexisting aneurysm [25]. In our material, all patients had occluded aneurysms and patent stents during follow-up to 40 months.

The results of our study, despite the limitations (small number of patients, retrospective study), are encouraging. During the observation period stents were patent, despite their considerable length, and patients were free from neurological symptoms. In cases when in spite of optimal conservative therapy, neurological symptoms are present, or when there is hypoperfusion of the brain, endovascular treatment may be a reasonable alternative, especially in high-risk patients. The use of a new generation of stents, with the property of flow-diverter stents and protection systems, can minimize the occurrence of adverse events during the procedure, which until now has been the most serious limitation of endovascular procedures. In addition, antiplatelet therapy reduces the risk of peri- and postoperative events, reducing the frequency of anticoagulant therapy and avoiding related complications [23].

Conclusions

Anticoagulant therapy is still the treatment of choice in patients with dissection of cervical arteries, especially in the asymptomatic group. In the cases when anticoagulation is contraindicated or there are recurrent ischemic episodes, despite appropriate medical treatment, endovascular treatment with the use of novel stents, and protection systems (especially proximal), provides good short- and midterm results. Despite small number of patients, our data suggest that endovascular treatment in such cases can be considered as an alternative treatment.

Conflict of interest

The authors declare no conflict of interest.

References

1. Lee VH, Brown RD Jr, Mandrekar JN, et al. Incidence and outcome of cervical artery dissection. *Neurology* 2006; 67: 1809-12.
2. Giroud M, Fayolle H, Andre N, et al. Incidence of internal carotid artery dissection in the community of Dijon. *J Neurol Neurosurg Psychiatry* 1994; 57: 1443.
3. Schievink WI, Mokri B, Whisnant JP. Internal carotid artery dissection in a community: Rochester, Minnesota, 1987-1992. *Stroke* 1993; 24: 1678-80.
4. Bogousslavsky J, Pierre P. Ischaemic stroke in patients under age 45. *Neurol Clin* 1993; 10: 113-24.
5. Lucas C, Moulin T, Deplanque D, et al. Stroke patterns of internal carotid artery dissection in 40 patients. *Stroke* 1998; 29: 2646-8.
6. Misztal M, Kwiatkowska W, Ohly P, et al. Internal carotid artery dissection: symptomatology, diagnosis and treatment. *Kardiologia Pol.* 2011; 69: 958-62.
7. Moon K, Albuquerque FC, Cole T, et al. Stroke prevention by endovascular treatment of carotid and vertebral artery dissections. *J Neurointerv Surg* 2017; 9: 952-7.
8. Duijsens HM, Spaander F, van Dijk LC, et al. Endovascular treatment in patients with acute ischemic stroke and apparent occlusion of the extracranial internal carotid artery on CTA. *J Neurointerv Surg* 2015; 7: 709-14.
9. Brzezicki G, Rivet D, Reavy-Cantwell J. Pipeline embolization device for treatment of high cervical and skull base carotid artery dissections: clinical case series. *J NeuroInterv Surg* 2016; 8: 722-8.
10. Dziewas R, Konrad C, Dräger B, et al. Cervical artery dissection – clinical features, risk factors, therapy and outcome in 126 patients. *J Neurol* 2003; 250: 1179-84.
11. Baracchini C, Tonello S, Meneghetti G, et al. Neurosonographic monitoring of 105 spontaneous cervical artery dissections: a prospective study. *Neurology* 2010; 75: 1864-70.
12. Kremer C, Mosso M, Georgiadis D, et al. Carotid dissection with permanent and transient occlusion or severe stenosis: long-term outcome. *Neurology* 2003; 60: 271-5.
13. The CADISS investigators. Antiplatelet treatment compared with anticoagulation treatment for cervical artery dissection (CADISS): a randomised trial. *Lancet Neurol* 2015; 14: 361-7.
14. Béjot Y, Aboa-Ebolé C, Debette S, et al. Characteristics and outcomes of patients with multiple cervical artery dissection. *Stroke* 2014; 45: 37-41.
15. Béjot Y, Daubail B, Debette S, et al. Incidence and outcome of cerebrovascular events related to cervical artery dissection: the Dijon Stroke Registry. *Int J Stroke* 2014; 9: 879-82.
16. Biondi A, Katz JM, Vallabh J, et al. Progressive symptomatic carotid dissection treated with multiple stents. *Stroke* 2005; 36: e80-2.
17. Donas KP, Mayer D, Guber I, et al. Endovascular repair of extracranial carotid artery dissection: current status and level of evidence. *J Vasc Interv Radiol* 2008; 19: 1693-8.
18. Kurre W, Bansemir K, Aguilar Pérez M, et al. Endovascular treatment of acute internal carotid artery dissections: technical considerations, clinical and angiographic outcome. *Neuroradiology* 2016; 58: 1167-79.
19. Ohta H, Natarajan SK, Hauck EF, et al. Endovascular stent therapy for extracranial and intracranial carotid artery dissection: single-center experience. *J Neurosurg* 2011; 115: 91-100.

20. Cohen JE, Gomori JM, Itshayek E, et al. Single-center experience on endovascular reconstruction of traumatic internal carotid artery dissections. *J Trauma Acute Care Surg* 2012; 72: 216-21.
21. Malek AM, Randall T, Higashida, et al. Endovascular management of extracranial carotid artery dissection achieved using stent angioplasty. *AJNR Am J Neuroradiol* 2000; 21: 1280-92.
22. Edgell RC, Abou-Chebl A, Yadav JS. Endovascular management of spontaneous carotid artery dissection. *J Vasc Surg* 2005; 42: 854-60.
23. Martinelli O, Venosi S, BenHamida J, et al. Therapeutical options in the management of carotid dissection. *Ann Vasc Surg* 2017; 41: 69-76.
24. Brzezicki G, Rivet DJ, Reavey-Cantwell J. Pipeline Embolization Device for treatment of high cervical and skull base carotid artery dissections: clinical case series. *J Neurointerv Surg* 2016; 8: 722-8.
25. Nerla R, Micari A, Castriota F, et al. Carotid artery stenting with a new-generation double-mesh stent in three high-volume Italian centres: 12-month follow-up results. *EuroIntervention* 2018; 14: 1147-9.