

MAST CELLS AND CANCER: ENEMIES OR ALLIES?

GRZEGORZ DYDUCH, KAROLINA KACZMARCZYK, KRZYSZTOF OKOŃ

Department of Pathomorphology, Jagiellonian University, Krakow, Poland

Mast cells are a component of cancer microenvironment the role of which is complex and poorly understood. Mast cells promote cancer growth by stimulation of neoangiogenesis, tissue remodeling and by modulation of the host immune response. The mediators of cancer promotion include protease-activated receptors, mitogen activated protein kinases, prostaglandins and histamine. Histamine may induce tumor proliferation and immunosuppression through H1 and H2 receptors, respectively. The mast cell-derived modulators of immune response include also interleukin 10 (IL-10), tumor necrosis factor α (TNF- α) and CD30L. Possibly stimulation of angiogenesis is the most important. Mast cells release potent proangiogenic factors such as vascular endothelial growth factor (VEGF), basic fibroblast growth factor (bFGF), transforming growth factor β (TGF- β), TNF- α and IL-8, and mast cells' enzymes, like metalloproteinases (MMPs), tryptase and chymase participate in vessels' formation. The anti-cancer actions of mast cells include direct growth inhibition, immunologic stimulation, inhibition of apoptosis and decreased cell mobility; the mediators of these processes include chymase, tryptase, TNF- α , IL-1 and IL-6. The very same mediators may exert both pro- or anti-cancer effects depending on concentration, presence of cofactors or location of secreting cells. In fact, peri- and intra-tumoral mast cells may have dissimilar effects. Understanding of the role of mast cells in cancer could lead to improved prognostication and development of therapeutic methods targeting the mast cells.

Key words: mast cells, cancer, microenvironment, angiogenesis.

Introduction

Virchow already suspected that inflammation and cancer are intimately connected; at that time there were no tools for confirming this view, as well as that of Paget who coined the "seed and soil" theory. Until recently, the cancer study has thus concentrated on analyzing the cancer cells themselves. The bulk of information available is huge and our understanding of the phenomena behind neoplastic transformation is expanding. Only in the 1980s the concept of microenvironment was introduced. Since when, we have become increasingly aware of interactions between the cancer and its environment. The cancer microenvironment includes fibroblasts and myofibroblasts, extracellular matrix, preexistent and newly forming vessels, as well as inflammatory cells. The function of the inflammation may be extremely complex: beside the very obvious im-

munologic reaction against the cancer cells, the participants of an inflammatory and reparative process are truly necessary for cancer progression. In fact, cancer was regarded as a "non healing wound" [1-3]. While we are able to produce a sketchy picture of the function of lymphoid cells or macrophages, understanding of other participants is scarce or lacking. One of such forgotten cells of cancer-stromal interaction is the mast cell (MC) (Fig. 1).

The MCs may be responsible themselves for this relative negligence. The MCs are usually a minor component of the tissue, and quite difficult to detect. A characteristic feature used for MC detection is the expression of proteinases, such as tryptase and chymase. The expression of chymase gives a further insight as some MCs are more equal than others, in fact some express tryptase only, while others both tryptase and chymase; this may influence their function [3-5].

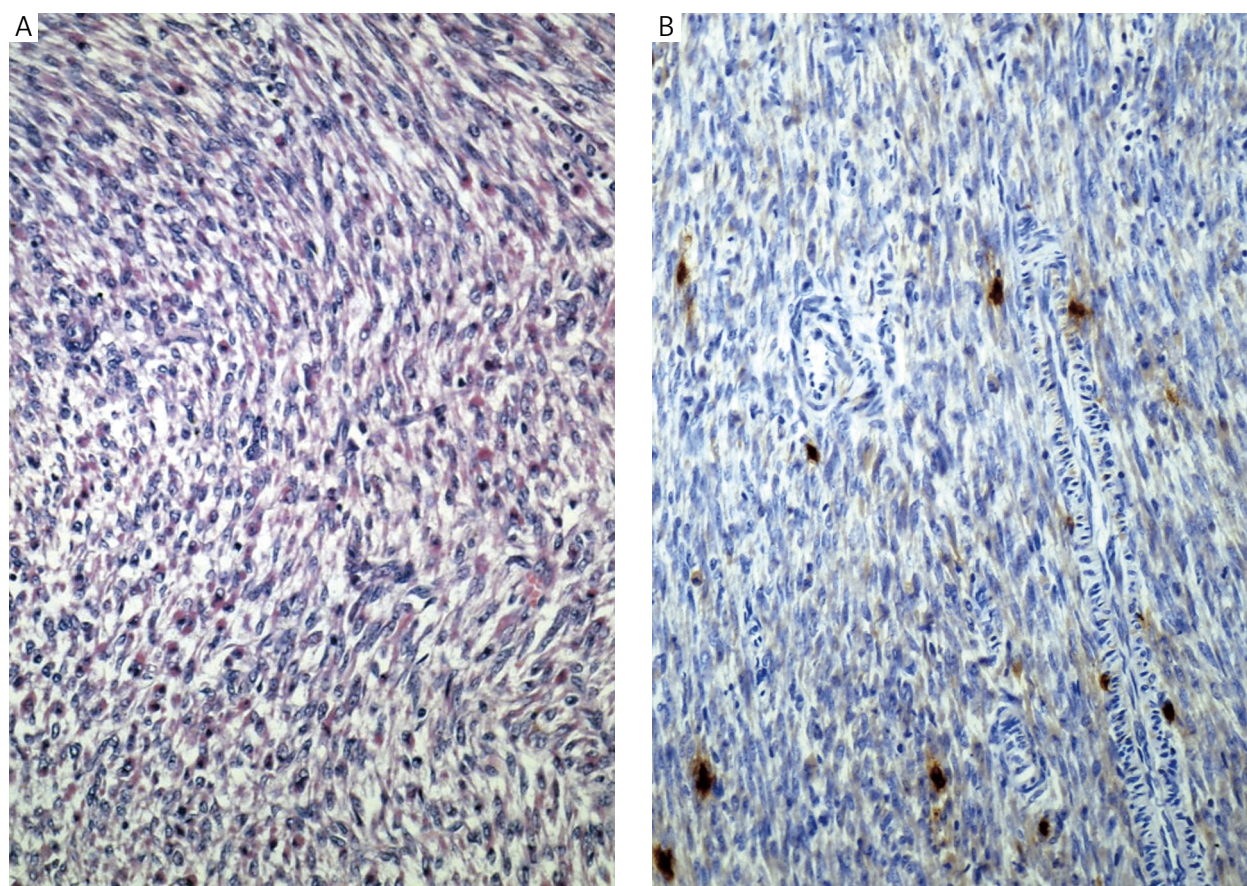

Fig. 1. Mast cells are quite frequently seen as a component of uterine smooth muscle tumors. These cells may interfere with the mitotic count essential for the assessment of the tumor biology. A) HE, magnification 200 \times , B) immunohistochemistry for tryptase, magnification 200 \times

The MC is a ubiquitous bone-marrow derived cell, a silent inhabitant of most tissues and organs. Its role becomes important in the very first phases of inflammation and becomes extraordinary in the allergic process. The relationship between inflammation, mast cells and cancer might be quite complicated, featuring both promotion and inhibition of the tumor growth (Fig. 2).

Mast cells as cancer promoters

The cancer stimulating mechanisms operated by MCs include participation in immunosuppression, the release of proangiogenic and mitogenic factors and involvement in the degradation of the extracellular matrix [6].

The MCs may also directly influence growth of the cancer cells [7-11]. Yoshii *et al.* showed that tryptase may be responsible for stimulation of cancer growth, specifically through the protease activated receptor (PAR-2), MAP kinase activation and prostaglandin E2 release.

The best known mast cell product is histamine and it can play a role in tumor progression. Bowrey *et al.* showed that tumor histamine content correlates positively with the mast cell count in breast carcinomas

[12]; this suggests that mast cells are indeed the principal source of the tumor histamine. Histamine can induce tumor proliferation through H1 receptors and suppress the immune system through H2 receptors. Both may be involved in human carcinogenesis [13]. The presence of H3 and H4 histamine receptors in human breast carcinoma cells were also described [14]. Activation of H2 receptor by histamine increases cell proliferation in NMU-induced mammary tumor [15]. What is more, Medina *et al.* [14] showed a direct correlation of endogenous histamine levels with malignant behavior of mammary cells. Histamine modulated the proliferation in MDA-MB-231 breast cancer cells in a dose-dependent manner. Histamine also plays a role in the growth-inducing activity of mast cell culture media on thyroid carcinoma cells [16]. Stabilization of mast cells could decrease neurofibroma growth [17]. Mast cells were shown to be required for generation of neurofibromas in neurofibromatosis type 1, both in humans and in animal models [18]. Yoshida *et al.* [19] studied histamine-positive cells and plasma histamine levels in NF1 patients with different types of neurofibromas. In cutaneous neurofibromas and diffuse plexiform neurofibromas there were many histamine-positive cells, though, in nodular plexiform neurofi-

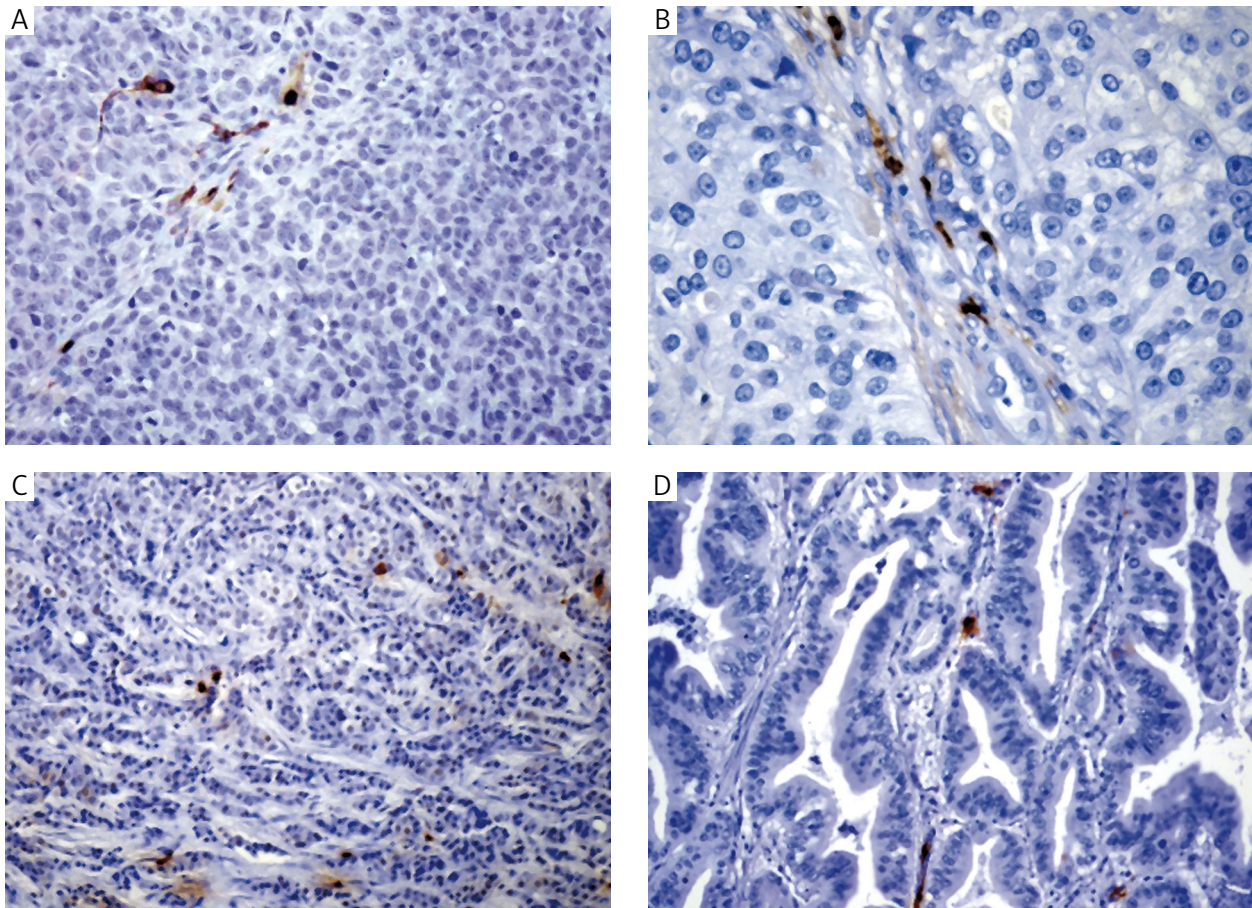

Fig. 2. Tryptase positive cells in the stroma of: malignant melanoma (A); renal urothelial carcinoma (B), breast carcinoma (C), and colorectal adenocarcinoma (D)

bromas there were only a few. It was suggested that the number of histamine-positive cells depends on the size of the tumor and in smaller tumors located superficially, the histamine-positive cell counts might be higher.

Mast cells may also contribute to cancer growth by modulation of the immune response. Secretion of histamine, interleukin 10 (IL-10) and tumor necrosis factor α (TNF- α) leads to suppression of the cellular immunity. Mast cell interaction with regulatory T-cell (T_{reg}) modulates the function of both cell types. T_{reg} inhibits mast cell progenitors and suppresses degranulation of mature mast cells. Mast cells in turn inhibit expression of IL-10 by T_{reg} and promote differentiation of pro-inflammatory ΔT_{reg} [20]. In hepatocellular carcinoma, mast cell count in combination with T_{reg} number could predict the outcome more effectively than the mast cell count alone [21]. In colorectal carcinoma, mast cells may play a critical role to reverse the anti-inflammatory function of the regulatory T-cells [22]. Mast cells also induce CD8+ T cells activation and proliferation; in endometrial carcinoma, tryptase-positive mast cell counts correlate to CD8+ count and these parameters increase with cancer progression [23]. Hart *et al.* [24] suggest that mast cells contribute to

the development of basal cell carcinoma by initiating immunosuppression. They claim that a higher number of mast cells in non-sun-exposed skin leads to basal cell carcinoma development. Histamine might also protect against ionizing radiation, with obvious therapeutic implications [25]; on the other hand, MDA-MB-231 breast cancer cells were sensitized to radiation by histamine [14]. There are reports that Hodgkin's lymphoma patients with many mast cells in their tumor tissue have a worse prognosis. Mast cells produce functionally active CD30 ligand (CD30L) and the poorer prognosis has been proposed to be caused by stimulation of Reed-Sternberg cells by CD30L [26]. In a pancreatic β -cell tumor model, activation of Myc *in vivo* triggered rapid recruitment of mast cells to the tumor site. Such a recruitment was necessary for macroscopic tumor expansion [27].

Possibly the most important factor by which mast cells may influence cancer growth is stimulation of angiogenesis. Mast cells seem to stimulate angiogenesis mainly in the early phase of tumor development, while at later stages tumor cells become self-sufficient with regard to production of proangiogenic factors [28]. Secreting mast cells can induce and enhance angiogenesis via multiple interacting pathways. They release

potent proangiogenic factors such as vascular endothelial growth factor (VEGF), basic fibroblast growth factor (bFGF), transforming growth factor β (TGF- β), TNF- α and IL-8 [29–31]. Tryptase also has proangiogenic action with its ability to degrade connective tissue matrix and ability to activate PAR-2 receptors expressed on endothelial cells [7, 32]. Chymase was also shown to be pro-angiogenic [33]. Mast cells secrete also professional extracellular matrix digesters, such as MMP-2, and they convert pro-MMP-9 (inactive form) into MMP-9 (active form) [28, 34]. Proteinases and heparin released by mast cells stimulate heparin-binding pro-angiogenic factors located on cell surfaces and in the extracellular matrix. Histamine, VEGF, and lipid-derived mediators induce microvascular hyperpermeability. Mast cells recruit macrophages and lymphocytes, activate platelets and other non-mast cells which secrete pro-angiogenic factors. ECM remodeling and changes in microenvironment may in turn change the number, function and phenotype of mast cell population [30]. All of the above-mentioned functions of mast cells may influence cancer progression and metastatic spread.

Mast cells as cancer fighters

The anti-neoplastic actions might include direct inhibition of cell growth, increased inflammatory anti-tumor reaction, induction of apoptosis and decreased cell mobility. The opposite effects of the same mast cell might depend on its ability to degranulate or secrete specific mediators in response to a variance of stimuli. Tryptase causes tumor cells disruption and chondroitin sulphate may inhibit tumor cells dissemination and metastasis formation [21]. Mast cells might also be able to recruit both M1 and M2 macrophages, which are well known to have opposite effects on tumor growth. Another important factor is the heterogeneity of mast cells, especially the presence of both chymase positive and chymase negative cells; these may differ in their products and also in response to stimuli [35].

Some mediators released by mast cells show an inhibitory effect on tumor growth and angiogenesis, specifically TNF- α , IL-1 and IL-6 have been reported to suppress melanoma growth. Additionally, phenotype and secretory patterns of mast cells can be altered by microenvironmental factors which result in the release of specific mediators. For example, low pH promotes IL-4 and IL-6 production without concomitant histamine release. Some mediators that have well-established proangiogenic functions may paradoxically inhibit progression of the tumor. It is postulated that histamine can increase prostacyclin synthesis by endothelial cells, and prostacyclin is a potent antimetastatic factor [6]. Some studies have shown the direct tumor cytotoxicity of mast cells. Activation of TLR2 on mast cells and subsequent release of IL-6 re-

sults in the inhibition of tumor growth both *in vitro* and *in vivo*. Recruitment of NK cells and CD3+ T cells by mast cells has also been observed [36]. In a mouse melanoma model, recruitment of eosinophils by tryptase and promotion of their survival by mast cell derived IL-5 leads to tumor regression [37].

Clinical impact

The clinical significance of tumor-related mast cells remains only partially understood. Among many functions of mast cells promoting tumor growth, their contribution to neoangiogenesis seems to be most important. The participation of mast cells in the progression of cancer and in neoangiogenesis has been shown in several cancer types; specifically pulmonary carcinoma [38], colorectal carcinoma [11, 32], neurofibromas [39], prostatic carcinoma [40–42] and various skin tumors including basal cell carcinoma and melanomas [6, 8, 43]. Ribatti *et al.* measured angiogenesis and microvessel counts in human endometrial carcinoma [44]. The number of microvessels was highly correlated with MC tryptase-positive cell counts, moreover these parameters raised with tumor progression. A similar outcome in the uterine cervix carcinoma [45] and in pulmonary adenocarcinoma [46] was observed.

Carlini *et al.* showed that patients with the non small cell pulmonary carcinoma and a high chymase positive mast cell count inside the tumors had higher vascular density. It has also been shown that the patients with higher peritumoral mast cell count had a higher chance of survival [38]. Mauro *et al.* performed a similar analysis of colorectal carcinoma. They reported a correlation between mast cell counts and vascular density, and a higher survival rate for patients with lower mast cell counts at the tumoral/stromal interface [11]. Ribatti *et al.* [47] found the density of mast cells to parallel microvessel density in progression of gastric carcinoma. This relationship was seen for both chymase and tryptase.

Location (perhaps) matters!

The issue of MCs' clinical impact is further complicated by the existence of both intratumoral and peritumoral mast cells (Fig. 3) with a possibly divergent significance. Most studies suggest that peritumoral mast cells are more numerous than intratumoral; it was also observed that intratumoral mastocytes contain less granules; this might indicate a more extensive secretion [11, 32, 38].

A high intratumoral mast cell count was identified as a good prognostic factor in prostatic cancer by Fleischmann *et al.* [40] and Nonomura *et al.* [42]. It was an independent factor only in the latter study, though. Johansson *et al.* [41] confirmed these results. The same

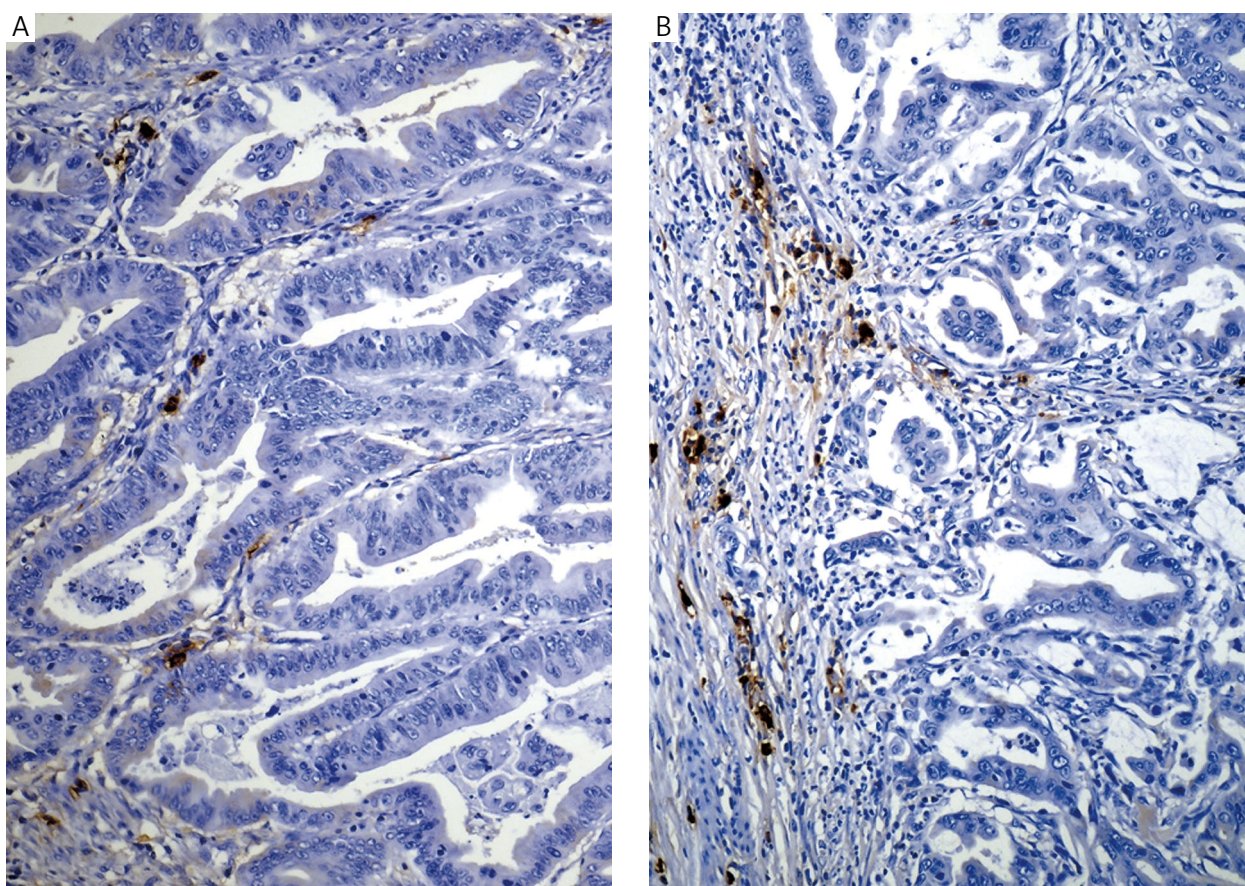

Fig. 3. Tryptase-positive cells in the stroma of colorectal adenocarcinoma (A), and an even higher number of tryptase-positive cells at the tumor interface (B). Immunohistochemistry, magnification 200×

study showed that a patient with a high peritumoral mast cells count fare significantly worse. The two populations of mast cells would thus have opposite effects on survival.

It was postulated that mast cells accumulate around melanomas and promote their growth, specifically by the release of proangiogenic factors. In fact, peritumoral mast cell counts correlate strongly with microvessel density, presence of the metastases and prognosis [9, 31, 48, 49]. Melanoma cells may attract mast cells by producing mast cell chemotactic/mitogenic factors such as IL-3 or FGF-2. The recruitment of mast cells, and subsequent release of heparin, bFGF, histamine, or TNF- α favors tumor progression, featuring a self-perpetuating regulatory loop [48, 50].

In addition to the clinical significance of mast cells, their participation in the process of carcinogenesis is of particular interest; however this topic is not well explored.

Mast cells may promote the growth of cancer cells directly (vide supra). Mast cells have also been shown to regulate proliferation of blood vessels, and to participate in induction of angiogenic switch, necessary for a fully malignant phenotype. Wilk *et al.* [51] have seen a stepwise increase of tryptase-positive and chymase-positive mast cells from normal mucosa, to cervical in-

traepithelial neoplasia, and ultimately to invasive cervical carcinoma. A similar progression of mast cell numbers was described for oral dysplasia and cancer [52]. In addition, mast cells were also shown to participate in the progression of cutaneous tumors. Our group has suggested a possible role of MCs in progression from melanocytic nevus to melanoma [53].

Possible therapeutic impact

As any important factor in cancer pathogenesis, tumor-associated mast cells may represent a target for treatment. Bowrey *et al.* [12] used cimetidine in breast cancer patients. This compound blocks histamine receptors, but is also known to inhibit activation of mast cells. The study showed only a minimal and non significant effect on tumor growth. As tryptase and chymase are important for cancer progression, inhibition of these proteinases might be promising. Compounds targeting tryptase are underdeveloped, and although designed as anti-allergic, might have an antitumor effect as well [54, 55].

Some of the currently known “targeted” therapeutic methods may target mast cells as well. This may be voluntary or an unexpected effect. The c-kit tyrosine kinase is targeted by imatinib and other com-

pounds. SCF/c-Kit signaling is crucial for mast cells [56]. The former is selectively inhibiting the receptor altered in gastrointestinal stromal tumors, but not the wild form present on mast cells. Other formulations, as antiangiogenic sunitinib, sorafenib or nilotinib may have a broader spectrum of action. What is more, the non-neoplastic cancer-accompanying cells might be less prone to develop mutation-driven resistance. Such antitumor effect mediated by mast cell inhibition was shown in neurofibromas [18], both in the experimental model of neurofibromatosis and in single human subjects.

The net effect on cancer development may be difficult to assess, with unexpected results due to the complexity of regulatory networks.

References

- Allen M, Louise Jones J. Jekyll and Hyde: the role of the microenvironment on the progression of cancer. *J Pathol* 2011; 223: 162-176.
- Bianchi G, Borgonovo G, Pistoia V, Raffaghello L. Immunosuppressive cells and tumour microenvironment: focus on mesenchymal stem cells and myeloid derived suppressor cells. *Histol Histopathol* 2011; 26: 941-951.
- Weinberg RA. The biology of cancer. Garland Science, New York 2007.
- Beil WJ, Pammer J. In situ detection of the mast cell proteases chymase and tryptase in human lung tissue using light and electron microscopy. *Histochem Cell Biol* 2001; 116: 483-493.
- Buckley MG, McEuen AR, Walls AF. The detection of mast cell subpopulations in formalin-fixed human tissues using a new monoclonal antibody specific for chymase. *J Pathol* 1999; 189: 138-143.
- Ch'ng S, Wallis RA, Yuan L, et al. Mast cells and cutaneous malignancies. *Mod Pathol* 2006; 19: 149-159.
- Blair RJ, Meng H, Marchese MJ, et al. Human mast cells stimulate vascular tube formation. Tryptase is a novel, potent angiogenic factor. *J Clin Invest* 1997; 99: 2691-2700.
- Diaconu NC, Kaminska R, Naukkarinen A, et al. The increase in tryptase- and chymase-positive mast cells is associated with partial inactivation of chymase and increase in protease inhibitors in basal cell carcinoma. *J Eur Acad Dermatol Venereol* 2007; 21: 908-915.
- Duncan LM, Richards LA, Mihm MC Jr. Increased mast cell density in invasive melanoma. *J Cutan Pathol* 1998; 25: 11-15.
- He S, Peng Q, Walls AF. Potent induction of a neutrophil and eosinophil-rich infiltrate in vivo by human mast cell tryptase: selective enhancement of eosinophil recruitment by histamine. *J Immunol* 1997; 159: 6216-6225.
- Mauro LV, Bellido M, Morandi A, et al. Association between mast cells of different phenotypes and angiogenesis in colorectal cancer. *Mol Med Report* 2008; 1: 895-902.
- Bowrey PF, King J, Magarey C, et al. Histamine, mast cells and tumour cell proliferation in breast cancer: does preoperative cetimetidine administration have an effect? *Br J Cancer* 2000; 82: 167-170.
- Conti P, Castellani ML, Kempuraj D, et al. Role of mast cells in tumor growth. *Ann Clin Lab Sci* 2007; 37: 315-322.
- Medina V, Cricco G, Nuñez M, et al. Histamine-mediated signaling processes in human malignant mammary cells. *Cancer Biol Ther* 2006; 5: 1462-1471.
- Rivera ES, Cricco GP, Engel NI, et al. Histamine as an autocrine growth factor: an unusual role for a widespread mediator. *Semin Cancer Biol* 2000; 10: 15-23.
- Melillo RM, Guarino V, Avilla E, et al. Mast cells have a protumorigenic role in human thyroid cancer. *Oncogene* 2010; 29: 6203-6215.
- Riccardi VM. Mast-cell stabilization to decrease neurofibroma growth. Preliminary experience with ketotifen. *Arch Dermatol* 1987; 123: 1011-1016.
- Yang FC, Ingram DA, Chen S, et al. Nf1-dependent tumors require a microenvironment containing Nf1+/- and c-kit-dependent bone marrow. *Cell* 2008; 135: 437-448.
- Yoshida Y, Adachi K, Yamamoto O. Local mast cell histamine and plasma histamine levels in neurofibromatosis type 1. *Acta Derm Venereol* 2010; 90: 637-639.
- Khazaie K, Blatner NR, Khan MW, et al. The significant role of mast cells in cancer. *Cancer Metastasis Rev* 2011; 30: 45-60.
- Ribatti D, Crivellato E. Mast cells, angiogenesis and cancer. *Adv Exp Med Biol* 2011; 716: 270-288.
- Blatner NR, Bonertz A, Beckhove P, et al. In colorectal cancer mast cells contribute to systemic regulatory T-cell dysfunction. *Proc Natl Acad Sci U S A* 2010; 107: 6430-6435.
- Ribatti D, Nico B, Finato N, et al. Tryptase-positive mast cells and CD8-positive T cells in human endometrial cancer. *Pathol Int* 2011; 61: 442-444.
- Hart PH, Grimbaldston MA, Finlay-Jones JJ. Sunlight, immunosuppression and skin cancer: role of histamine and mast cells. *Clin Exp Pharmacol Physiol* 2001; 28: 1-8.
- Medina V, Cricco G, Mohamad N, et al. Histamine is a selective protector against cellular damage produced by ionizing radiation. *Inflamm Res* 2005; 54 Suppl 1: S17-8.
- Glimelius I, Edström A, Fischer M, et al. Angiogenesis and mast cells in Hodgkin lymphoma. *Leukemia* 2005; 19: 2360-2362.
- Soucek L, Lawlor ER, Soto D, et al. Mast cells are required for angiogenesis and macroscopic expansion of Myc-induced pancreatic islet tumors. *Nat Med* 2007; 13: 1211-1218.
- Coussens LM, Raymond WW, Bergers G, et al. Inflammatory mast cells up-regulate angiogenesis during squamous epithelial carcinogenesis. *Genes Dev* 1999; 13: 1382-1397.
- Feoktistov I, Ryzhov S, Goldstein AE, et al. Mast cell-mediated stimulation of angiogenesis: cooperative interaction between A2B and A3 adenosine receptors. *Circ Res* 2003; 92: 485-492.
- Norrby K. Mast cells and angiogenesis. *APMIS* 2002; 110: 355-371.
- Tóth-Jakatics R, Jimi S, Takebayashi S, et al. Cutaneous malignant melanoma: correlation between neovascularization and peritumor accumulation of mast cells overexpressing vascular endothelial growth factor. *Hum Pathol* 2000; 31: 955-960.
- Yoshii M, Jikuhara A, Mori S, et al. Mast cell tryptase stimulates DLD-1 carcinoma through prostaglandin- and MAP kinase-dependent manners. *J Pharmacol Sci* 2005; 98: 450-458.
- Muramatsu M, Katada J, Hattori M, et al. Chymase mediates mast cell-induced angiogenesis in hamster sponge granulomas. *Eur J Pharmacol* 2000; 402: 181-191.
- Baram D, Vaday GG, Salamon P, et al. Human mast cells release metalloproteinase-9 on contact with activated T cells: juxta-crine regulation by TNF-alpha. *J Immunol* 2001; 167: 4008-4016.
- Theoharides TC, Conti P. Mast cells: the Jekyll and Hyde of tumor growth. *Trends Immunol* 2004; 25: 235-241.
- Oldford SA, Haidl ID, Howatt MA, et al. A critical role for mast cells and mast cell-derived IL-6 in TLR2-mediated inhibition of tumor growth. *J Immunol* 2010; 185: 7067-7076.
- Maltby S, Khazaie K, McNagny KM. Mast cells in tumor growth: angiogenesis, tissue remodelling and immune-modulation. *Biochim Biophys Acta* 2009; 1796: 19-26.
- Carlini MJ, Dalurzo MCL, Lastiri JM, et al. Mast cell phenotypes and microvessels in non-small cell lung cancer and its prognostic significance. *Hum Pathol* 2010; 41: 697-705.
- Carr NJ, Warren AY. Mast cell numbers in melanocytic naevi and cutaneous neurofibromas. *J Clin Pathol* 1993; 46: 86-87.

40. Fleischmann A, Schlomm T, Köllermann J, et al. Immunological microenvironment in prostate cancer: high mast cell densities are associated with favorable tumor characteristics and good prognosis. *Prostate* 2009; 69: 976-981.
41. Johansson A, Rudolfsson S, Hammarsten P, et al. Mast cells are novel independent prognostic markers in prostate cancer and represent a target for therapy. *Am J Pathol* 2010; 177: 1031-1041.
42. Nonomura N, Takayama H, Nishimura K, et al. Decreased number of mast cells infiltrating into needle biopsy specimens leads to a better prognosis of prostate cancer. *Br J Cancer* 2007; 97: 952-956.
43. Grimaldeston MA, Pearce AL, Robertson BO, et al. Association between melanoma and dermal mast cell prevalence in sun-unexposed skin. *Br J Dermatol* 2004; 150: 895-903.
44. Ribatti D, Finato N, Crivellato E, et al. Neovascularization and mast cells with tryptase activity increase simultaneously with pathologic progression in human endometrial cancer. *Am J Obstet Gynecol* 2005; 193: 1961-1965.
45. Benítez-Bribiesca L, Wong A, Utrera D, et al. The role of mast cell tryptase in neoangiogenesis of premalignant and malignant lesions of the uterine cervix. *J Histochem Cytochem* 2001; 49: 1061-1062.
46. Takanami I, Takeuchi K, Naruke M. Mast cell density is associated with angiogenesis and poor prognosis in pulmonary adenocarcinoma. *Cancer* 2000; 88: 2686-2692.
47. Ribatti D, Guidolin D, Marzullo A, et al. Mast cells and angiogenesis in gastric carcinoma. *Int J Exp Pathol* 2010; 91: 350-356.
48. Ribatti D, Vacca A, Ria R, et al. Neovascularisation, expression of fibroblast growth factor-2, and mast cells with tryptase activity increase simultaneously with pathological progression in human malignant melanoma. *Eur J Cancer* 2003; 39: 666-674.
49. Ribatti D, Ennas MG, Vacca A, et al. Tumor vascularity and tryptase-positive mast cells correlate with a poor prognosis in melanoma. *Eur J Clin Invest* 2003; 33: 420-425.
50. Reed JA, McNutt NS, Bogdany JK, et al. Expression of the mast cell growth factor interleukin-3 in melanocytic lesions correlates with an increased number of mast cells in the perilesional stroma: implications for melanoma progression. *J Cutan Pathol* 1996; 23: 495-505.
51. Wilk M, Liszka Ł, Paleń P, et al. Intensity of angiogenesis and mast cell infiltration in cervical intraepithelial and invasive lesions – are they correlated? *Pathol Res Pract* 2010; 206: 217-222.
52. Mohtasham N, Babakoochi S, Salehinejad J, et al. Mast cell density and angiogenesis in oral dysplastic epithelium and low- and high-grade oral squamous cell carcinoma. *Acta Odontol Scand* 2010; 68: 300-304.
53. Dyduch G, Okoń K, Pescarini E. Mast cells in melanocytic skin lesions. An immunohistochemical and quantitative study. *Pol J Pathol* 2011; 62: 139-144.
54. Erin EM, Leaker BR, Zacharasiewicz A, et al. Effects of a reversible beta-tryptase and trypsin inhibitor (RWJ-58643) on nasal allergic responses. *Clin Exp Allergy* 2006; 36: 458-464.
55. Groot Kormelink T, Abudukelimu A, Redegeld FA. Mast cells as target in cancer therapy. *Curr Pharm Des* 2009; 15: 1868-1878.
56. Pittoni P, Piconese S, Tripodo C, et al. Tumor-intrinsic and – extrinsic roles of c-Kit: mast cells as the primary off-target of tyrosine kinase inhibitors. *Oncogene* 2011; 30: 757-769.

Address for correspondence

Grzegorz Dyduch MD, PhD
 Department of Pathomorphology
 Jagiellonian University
 ul. Grzegórzecka 16
 31-531 Kraków
 phone: +48 12 619 96 12
 e-mail: grzegorzdyduch@gmail.com