

Cardiac magnetic resonance imaging in a woman suspected of hypertrophic cardiomyopathy based on genotyping

Paweł Petkow-Dimitrow¹, Lidia Tomkiewicz-Pająk^{2,3}, Marek Karpiński³,
Renata Rajtar-Salwa⁴, Małgorzata Urbańczyk⁵, Ewa Wypasek^{3,6,7}

¹ 2nd Department of Cardiology, Jagiellonian University Medical College, Kraków, Poland

² Department of Cardiac and Vascular Disease, Jagiellonian University Medical College, Institute of Cardiology, Kraków, Poland

³ John Paul II Hospital, Kraków, Poland

⁴ 2nd Department of Cardiology and Cardiovascular Interventions, University Hospital, Kraków, Poland

⁵ Magnetic Resonance Imaging Laboratory, John Paul II Hospital, Kraków, Poland

⁶ Institute of Cardiology, Jagiellonian University Medical College, Kraków, Poland

⁷ Faculty of Medicine and Health Sciences, Andrzej Frycz Modrzewski Krakow University, Krakow, Poland

Hypertrophic cardiomyopathy (HCM) is a common genetic cardiac disease with a diverse clinical phenotype and imaging results; therefore, genotyping is of key importance in establishing a proper diagnosis.¹ To illustrate these diagnostic challenges, we report a case of a 61-year-old woman referred for family (including genetic) screening after diagnosing her daughter with a fully developed phenotype of HCM and typical echocardiographic findings at the age of 30 years. An MYBPC3 c.2541 C>G, p.(Tyr847*) mutation in the myosin-binding protein C gene was detected in the proband (FIGURE 1A).

The MYBPC3 p.Tyr847* mutation was discovered in 2004. In the ClinVar database, it has been reported several times in HCM patients from different countries as pathogenic or likely pathogenic. In the mother of the proband, echocardiography failed to show typical abnormalities, partly due to problems with proper visualization and measurements (the maximum wall thickness was about 12–13 mm without left ventricular outflow tract obstruction). The patient was asymptomatic.

Electrocardiography (FIGURE 1B) showed no signs typical of HCM (according to the European Society of Cardiology guidelines).¹ On two 24-hour Holter examinations, 3 consecutive ventricular beats were recorded (a short episode of nonsustained ventricular tachycardia with a heart rate of 138 bpm). No sudden death was reported in family history. To improve the quality of imaging, we used cardiac magnetic resonance (CMR) imaging with gadolinium contrast. It demonstrated left ventricular hypertrophy suggestive of HCM: diastolic maximum wall thickness in the inferior wall of 15 mm and late gadolinium hyperenhancement in the segment with maximum thickness (FIGURE 1C and 1D). Left ventricular ejection fraction calculated from high-quality CMR images was normal (79%). On a treadmill exercise test, the patient achieved a workload of 7 metabolic equivalents at a maximum heart rate of 86%. Maximum oxygen uptake was normal (96% of the predicted value). The test was terminated due to fatigue. The asymptomatic status corresponded with normal results of exercise

Correspondence to:
Paweł Petkow-Dimitrow, MD, PhD,

2nd Department of Cardiology,
Jagiellonian University Medical

College, ul. Kopernika 17,
31-501 Kraków, Poland,

phone: +48 12 424 71 70,

email: dimitrow@mp.pl

Received: August 21, 2018.

Revision accepted:

September 21, 2018.

Published online:

September 27, 2018.

Conflict of interest: none declared.

Pol Arch Intern Med 2018;

128 (10): 617-618

doi:10.20452/pamw.4338

Copyright by Medycyna Praktyczna,

Kraków 2018

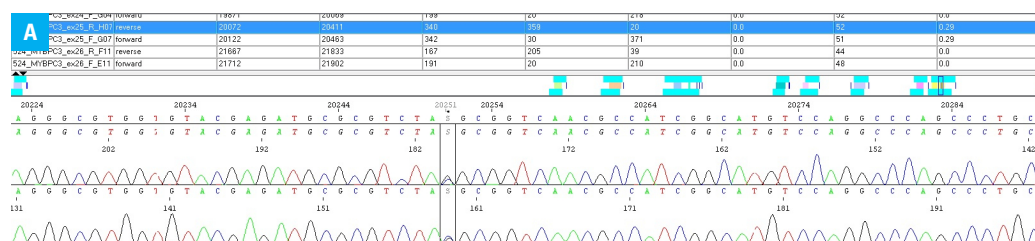

FIGURE 1 Examinations in a patient suspected of hypertrophic cardiomyopathy: **A** – direct sequencing of gene encoding

FIGURE 1 Examinations in a patient suspected of hypertrophic cardiomyopathy (HCM): **B** – electrocardiograms showing no signs typical of HCM; **C** – cardiac magnetic resonance (CMR) image: hypertrophied myocardial segment with late gadolinium enhancement (arrow; long-axis view); **D** – CMR image: hypertrophied myocardial segment with late gadolinium enhancement (arrow; short axis-view)



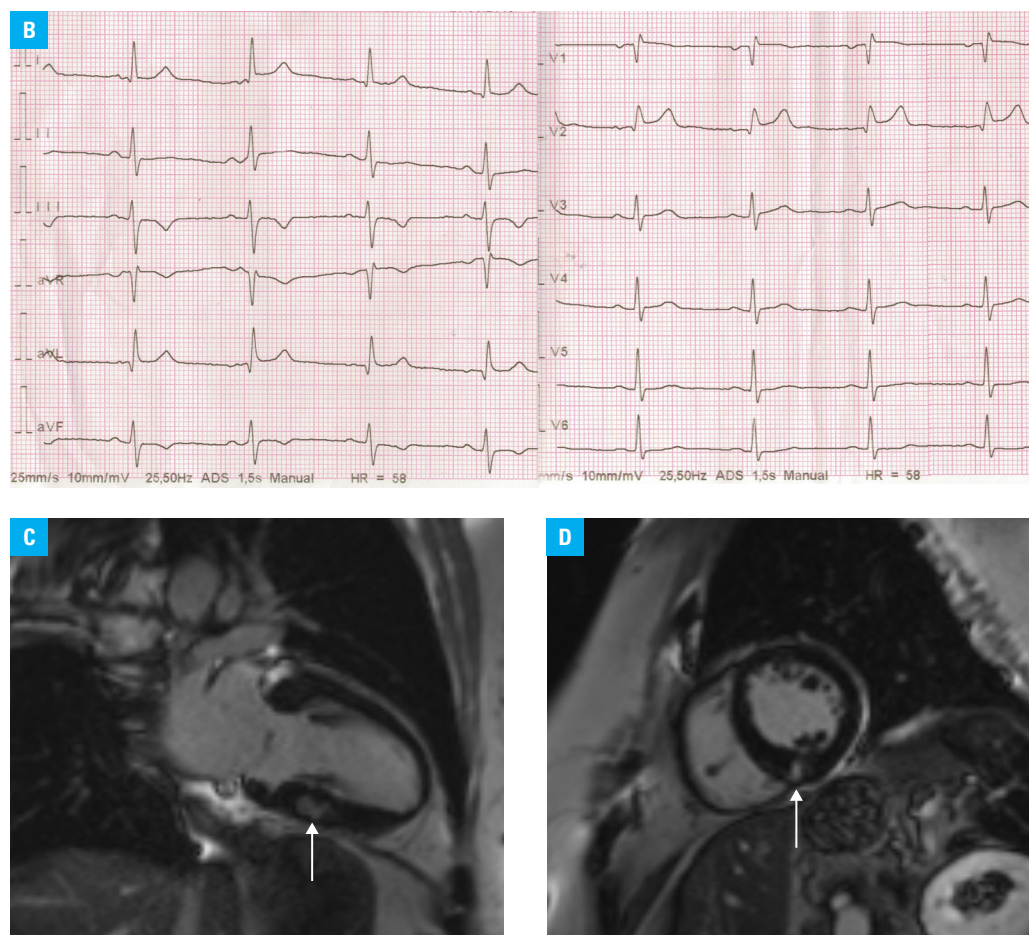

test (96% of the predicted value of maximum oxygen uptake).

The relevance of CMR and exercise testing in a differential diagnosis of HCM was reported previously.² CMR imaging is helpful in 20% of HCM patients in whom echocardiography is inconclusive, especially when showing borderline left ventricular hypertrophy.³ CMR imaging allows also a visualization of pathological late gadolinium enhancement (potential arrhythmogenic substrate).⁴ To our knowledge, only one paper reported the use of CMR imaging in a single patient with this mutation, but no typical features of the late gadolinium hyperenhancement pattern were described.⁵ In conclusion, CMR imaging may be helpful when diagnosis is uncertain, for example, when the proband's mother is suspected of HCM and HCM is confirmed in the proband using genetic testing. However, this case shows that genotyping should be performed in case of inconclusive imaging findings.

OPEN ACCESS This is an Open Access article distributed under the terms of the Creative Commons AttributionNonCommercialShareAlike 4.0 International License ([CC BY-NC-SA 4.0](https://creativecommons.org/licenses/by-nc-sa/4.0/)), allowing third parties to copy and redistribute the material in any medium or format and to remix, transform, and build upon the material, provided the original work is properly cited, distributed under the same license, and used for

noncommercial purposes only. For commercial use, please contact the journal office at pamw@mp.pl.

REFERENCES

- 1 Elliott PM, Anastakis A, Borger MA, et al.; ESC Committee for Practice Guidelines (CPG). 2014 ESC Guidelines on diagnosis and management of hypertrophic cardiomyopathy: the Task Force for the Diagnosis and Management of Hypertrophic Cardiomyopathy of the European Society of Cardiology (ESC). *Eur Heart J*. 2014; 35: 2733-2779. [\[Link\]](#)
- 2 Krysztofiak H, Petkow Dimitrow P. Differentiating physiology from pathology in elite athletes: left ventricular hypertrophy versus hypertrophic cardiomyopathy. *Kardiol Pol*. 2016; 74: 705-716.
- 3 Rickers C, Wilke NM, Jerosch-Herold M, et al. Utility of cardiac magnetic resonance imaging in the diagnosis of hypertrophic cardiomyopathy. *Circulation*. 2005; 112: 855-861. [\[Link\]](#)
- 4 Hennig A, Salel M, Sacher F, et al. High-resolution three-dimensional late gadolinium-enhanced cardiac magnetic resonance imaging to identify the underlying substrate of ventricular arrhythmia. *Europace*. 2018; 20: f179-f191.
- 5 Weissler-Snir A, Hindieh W, Gruner C, et al. Lack of phenotypic differences by cardiovascular magnetic resonance imaging in MYH7 (β -myosin heavy chain)- versus MYBPC3 (myosin-binding protein C)-related hypertrophic cardiomyopathy. *Circ Cardiovasc Imaging*. 2017; 10: e005311.