

Tumor of the Turkish saddle with endocrine disorders as the first manifestation of gastric adenocarcinoma

Joanna Paleń¹, Anna Kurzyńska¹, Małgorzata Trofimiuk-Müldner¹,
Anna Grochowska², Alicja Hubalewska-Dydejczyk¹, Elwira Przybylik-Mazurek¹

¹ Clinical Department of Endocrinology, Jagiellonian University Medical College, Kraków, Poland

² Department of Radiology, Jagiellonian University Medical College, Kraków, Poland

A 65-year-old woman was admitted to the department of endocrinology due to an abnormal intrasellar and suprasellar mass found a month earlier. A pathological mass (20 × 14 × 16 mm in diameter) was revealed by magnetic resonance imaging, which was performed because of a sudden onset of diplopia, ptosis of the left palpebra, and cranial nerve palsy. On admission, physical examination revealed cachexia and paresis of the oculomotor (III) and abducens (VI) nerves. Hormonal tests were performed (Supplementary material, *Table S1*). Because of weight loss of 10 kg in the preceding 3 months, tumor markers (CEA, CA 125, CA 19–9, and CA 15–3) were also measured. Owing to a significant elevation of these markers, we performed ¹⁸F-fluorodeoxyglucose positron emission tomography integrated with computed

tomography (¹⁸F-FDG PET/CT) (**FIGURE 1A** and **1B**), showing enlarged and metabolically active lymph nodes on both sides of the diaphragm, and focal lesions in the liver and pituitary gland. This raised a suspicion of the lympho- or myeloproliferative disease or malignancy arising from the gastrointestinal tract. A histological examination of a supraclavicular lymph node revealed metastases of adenocarcinoma. Gastroscopy showed neoplastic infiltration of the mucosa of the esophagus, cardia, and main body of the stomach. A histological examination confirmed adenocarcinoma G2. The patient was first referred for stereotactic radiotherapy of the pituitary tumor. Unfortunately, she died a few months later due to cancer dissemination.

Metastases to the sella turcica area and pituitary gland are rare and represent about 1% of

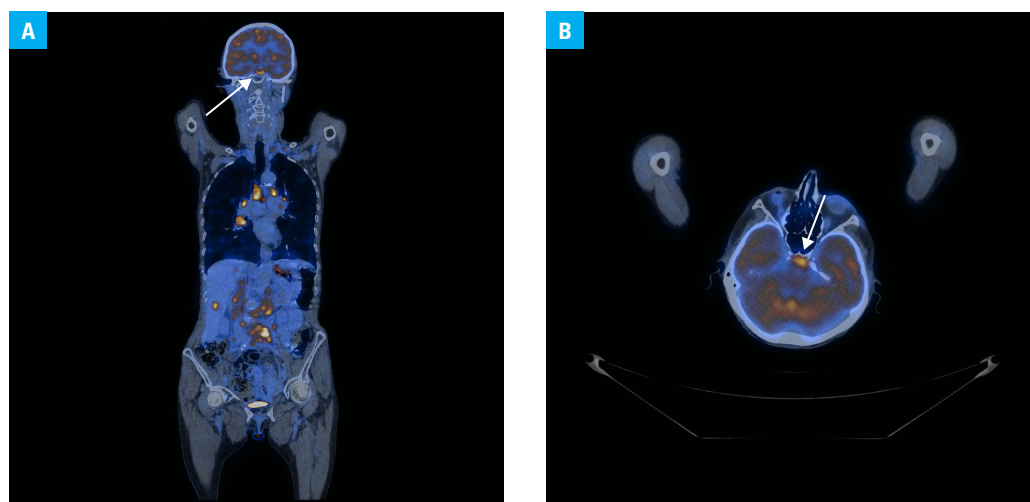

FIGURE 1 ¹⁸F-fluorodeoxyglucose positron emission tomography integrated with computed tomography: **A** – enlarged and metabolically active lymph nodes on both sides of the diaphragm (arrow) and focal changes in the liver and pituitary gland (arrow); **B** – a metabolically active pathological mass in the pituitary gland

Correspondence to:
Elwira Przybylik-Mazurek, MD, PhD,
Katedra i Klinika Endokrynologii,
Uniwersytet Jagielloński, Collegium
Medicum, ul. Mikołaja Kopernika 17,
31-501 Kraków, Poland,
phone: +48 12 424 75 00, email:
elwira.przybylik-mazurek@uj.edu.pl
Received: November 9, 2017.
Revision accepted:
December 9, 2017.
Published online: January 26, 2018.
Conflict of interests: none declared.
Pol Arch Intern Med. 2018;
128 (1): 64-65
doi:10.20452/pamw.4192
Copyright by Medycyna Praktyczna,
Kraków 2018

all metastases to the brain. Pituitary metastases were found in 1.9%¹ and 5.1%² of the patients with cancer on autopsy. In the majority of cases, the primary sites were breast and lung cancers.³ Gastrointestinal tumors constitute 6.4% of all pituitary metastases.⁴ Most of these reports were accidental autopsy findings with no symptoms, although about 30% of pituitary metastases were the first manifestation of an unknown primary tumor, as in our patient.¹

Generally, pituitary metastases are located in the posterior lobe, and the most commonly observed symptom is diabetes insipidus.^{1,2} Anterior hypopituitarism, visual loss, paresis of the cranial nerves, or headaches are less frequently reported. A rare finding is Cushing syndrome or acromegaly as the result of hyperfunction. Also single cases of adrenocorticotrophic hormone (ACTH)-dependent syndrome originating from primary tumors with ectopic ACTH secretion were reported.⁵ Coexisting hyperprolactinemia (prolactin >200 ng/ml) is most likely caused by prolactinoma rather than a stalk compression, although Kalamnos et al² reported cases where high prolactin levels were due to compression,² as in our case.

Pituitary metastasis can mimic primary benign pituitary adenoma. He et al¹ reported that the involvement of the posterior lobe, presence of diabetes insipidus or cranial nerve paresis rather than hypopituitarism, older age, and fast onset of symptoms coexisting with systemic symptoms (weakness, weight loss) can indicate malignancy. Surgery, radiotherapy, and chemotherapy can diminish the size of pituitary metastasis and relieves symptoms. However, the outcomes are poor. Most patients have distant metastases at the time of diagnosis and most of them die within a year from diagnosis.^{1,2,4,5} The main aim of the therapy is improvement of the quality of life.

SUPPLEMENTARY MATERIAL Supplementary material is available with the article at www.pamw.pl.

OPEN ACCESS This is an Open Access article distributed under the terms of the Creative Commons Attribution-NonCommercial-ShareAlike 4.0 International (CC BY-NC-SA 4.0) License (<https://creativecommons.org/licenses/by-nc-sa/4.0/>), allowing third parties to copy and redistribute the material in any medium or format and to remix, transform, and build upon the material, provided the original work is properly cited, distributed under the same license, and used for noncommercial purposes only. For commercial use, please contact the journal office at pamw@mp.pl.

REFERENCES

- 1 He W, Chen F, Dalm B, et al. Metastatic involvement of the pituitary gland: a systematic review with pooled individual patient data analysis. *Pituitary*. 2015; 18: 159-168. [↗](#)

- 2 Komninos J, Vlassopoulou V, Protopapa D, et al. Tumors metastatic to the pituitary gland: case report and literature review. *J Clin Endocrinol Metab*. 2004; 89: 574-580. [↗](#)
- 3 Goulart CR, Upadhyay S, Ditzel Filho LFS, et al. Newly diagnosed sellar tumors in patients with cancer: a diagnostic challenge and management dilemma. *World Neurosurg*. 2017; 106: 254-265. [↗](#)
- 4 Ravník J, Smigoc T, Bunc G, et al. Hypophyseal metastases: A report of three cases and literature review. *Neurol Neurochir Pol*. 2016; 50: 511-516. [↗](#)
- 5 Chandra V, McDonald LW, Anderson RJ. Metastatic small cell carcinoma of the lung presenting as pituitary apoplexy and Cushing's syndrome. *J Neurooncol*. 1984; 2: 59-66. [↗](#)