

# Assessment of remodeling in chronic obstructive pulmonary disease using imaging methods

Jerzy Soja<sup>1,2</sup>, Piotr Łoboda<sup>3</sup>, Sławomir Mikrut<sup>4</sup>, Adam Ćmiel<sup>5</sup>,  
Iwona Gross-Sondej<sup>2</sup>, Karolina Górka<sup>1,2</sup>, Łukasz Kasper<sup>1,2</sup>, Anna Andrychiewicz<sup>2</sup>,  
Grażyna Pulka<sup>6</sup>, Michał Reid<sup>1</sup>, Krzysztof Sładek<sup>1,2</sup>

1 2nd Department of Internal Diseases, Jagiellonian University, Medical College, Kraków, Poland

2 Department of Pulmonology, University Hospital in Krakow, Kraków, Poland

3 Division of Radiology, Department of Allergology and Immunology, University Hospital in Krakow, Kraków, Poland

4 Faculty of Mining Surveying and Environmental Engineering, AGH University of Science and Technology, Kraków, Poland

5 Faculty of Applied Mathematics, AGH University of Science and Technology, Kraków, Poland

6 Department of Allergology and Immunology, University Hospital in Krakow, Kraków, Poland

## KEY WORDS

chronic obstructive pulmonary disease, computed tomography, endobronchial ultrasound, remodeling

## ABSTRACT

**INTRODUCTION** While spirometry plays a key role in diagnosing chronic obstructive pulmonary disease (COPD), imaging methods including endobronchial ultrasound (EBUS) and chest computed tomography (CT) appear to be useful for investigating structural changes in the lungs.

**OBJECTIVES** The aim of this study was to evaluate remodeling in COPD patients using EBUS and chest CT.

**PATIENTS AND METHODS** The study included 33 patients with COPD, 15 patients with severe asthma, and 15 control subjects. All subjects underwent pulmonary function tests and bronchoscopy with EBUS to measure the total thickness of the bronchial wall and its layers. Additionally, in COPD patients, a chest CT was performed to measure total bronchial wall thickness.

**RESULTS** The total bronchial wall thickness measured by EBUS in patients with COPD ( $1.192 \pm 0.079$  mm) was significantly smaller than that in asthmatic patients ( $1.433 \pm 0.230$  mm,  $P = 0.001$ ) and significantly greater than in control subjects ( $1.099 \pm 0.095$  mm,  $P = 0.04$ ), and was positively correlated with residual volume (RV) / total lung capacity ( $r = 0.5$ ,  $P = 0.02$ ), RV ( $r = 0.6$ ,  $P = 0.007$ ), and RV (%) ( $r = 0.5$ ,  $P = 0.05$ ). The thickness of the bronchial wall layers in patients with COPD were as follows:  $L_1 = 0.135 \pm 0.018$  mm,  $L_2 = 0.151 \pm 0.026$  mm, and  $L_{3-5} = 0.906 \pm 0.065$  mm. There was no correlation between the thickness of the bronchial wall layers and forced expiratory volume in 1 second.

**CONCLUSIONS** The results of this study show that EBUS is a useful method for evaluating bronchial wall layers not only in asthma but also in COPD, and suggest that the pattern of remodeling differs in each of these diseases.

## Correspondence to:

Jerzy Soja, MD, PhD, Uniwersytet Jagielloński, Collegium Medicum, ul. Skawińska 8, 31-066 Kraków, Poland, phone: +48 12 430 52 66, fax: +48 12 430 52 66, e-mail: jerzy.soja@uj.edu.pl

Received: June 3, 2015.

Revision accepted: August 7, 2015.

Published online: August 7, 2015.

Conflict of interest: none declared.

Pol Arch Med Wewn. 2015;

125 (9): 659-665

Copyright by Medycyna Praktyczna,

Kraków 2015

**INTRODUCTION** Chronic obstructive pulmonary disease (COPD) is characterized by progressive and not fully reversible airflow limitation in the airway.<sup>1,2</sup> It results from an abnormal inflammatory reaction of the respiratory tract to harmful substances and dust, predominantly tobacco smoke, and leads to different degrees of airway obstruction.<sup>3</sup> In COPD, like in bronchial asthma, remodeling of the bronchial wall is observed; however, the remodeling itself differs significantly

between these 2 diseases.<sup>4,5</sup> In COPD, thickening of the basement membrane is minimal, while hypertrophy of the mucosal glands is prominent.<sup>6</sup> Epithelial damage, smooth muscle hypertrophy and hyperplasia, angiogenesis, and deposition of elastin and proteoglycans are more pronounced in asthma than in COPD.<sup>7</sup> Most data regarding remodeling in COPD are derived from studies of histopathological specimens obtained during bronchoscopy or after surgical lung resection.<sup>8-10</sup>

However, imaging methods such as endobronchial ultrasound (EBUS) and computed tomography (CT) of the chest are emerging as possible alternative techniques for assessing remodeling in these patients.<sup>11-13</sup> EBUS allows to distinguish 5 layers of the bronchial wall in the trachea and cartilaginous bronchi. Our previous study performed in asthmatics showed the utility of EBUS for the assessment of bronchial wall remodeling. It has been shown that bronchial wall thickness correlates with disease severity.<sup>14</sup> In a study by Kita et al,<sup>15</sup> the relationship between airway wall structure and bronchial hyperresponsiveness in asthmatic patients was evaluated. Percentage wall thickness measured by EBUS and the thickness of the second layer were significantly greater in asthmatic patients when compared with nonasthmatic subjects. The provocative concentration of methacholine causing the forced expiratory volume in 1 second (FEV<sub>1</sub>) to drop by 20% or more (PC<sub>20</sub>) was negatively correlated with the thickness of the second layer.

The aim of this study was to evaluate remodeling in COPD based on EBUS and chest CT.

**PATIENTS AND METHODS** The study included 33 patients with COPD (9 women, 24 men; mean age, 66.8 ± 8.8 years; mean FEV<sub>1</sub>, 57.8% ± 22.3%), 15 control subjects (4 women, 11 men; mean age, 46.1 ± 11.9 years; mean FEV<sub>1</sub>, 105.0% ± 14.6%), and 15 patients with severe asthma (12 women, 3 men; mean age, 48.1 ± 12.2 years; mean FEV<sub>1</sub>, 63.3% ± 21.6%). All patients were enrolled in the study between September 2010 and July 2013.

The diagnosis of COPD and asthma was established according to the guidelines of the Global Initiative for Chronic Obstructive Lung Disease (GOLD) and Global Initiative for Asthma (GINA), respectively. In the control group, bronchofiberscopy was performed to diagnose hemoptysis and persistent cough, or to exclude a neoplastic process. Our study was a prospective controlled trial. The protocol was approved by the Bioethics Committee of Jagiellonian University (Kraków, Poland). Informed consent was obtained from all patients.

In all patients, spirometry (Jaeger MasterLab, Jaeger-Toennies GmbH, Höchberg, Germany) was performed before and after a short-acting β<sub>2</sub>-agonist was administered to assess bronchial reversibility. Each patient with COPD had a body plethysmography (Jaeger Master Screen PFT, Höchberg, Germany) performed to measure total lung capacity (TLC), residual volume (RV), and RV/TLC, and a chest CT to measure total bronchial wall thickness in the posterior basal segment (B10).

All tomographic examinations were performed with a 64-row multidetector computed tomography scanner (Aquilion TSX-101A, Toshiba Medical Systems Corporation, Japan) in the helical scanning mode, without an intravenous administration of a contrast medium. After taking a deep breath by a patient, the scanning was performed

in a caudocranial direction. CT parameters were as follows: collimation of 64 × 0.5, helical pitch of 53, and 0.5-second per rotation with a standard radiation dose (150 ± 50 mAs and 120 kVp). A free open-source software (Slicer 3D, Boston, Massachusetts, United States) was used to measure the total bronchial wall thickness in B10, and 1-mm images were obtained with a high-resolution reconstruction algorithm that were subsequently analyzed with a lung window setting with a width of 1500 Hounsfield units (HU) and a level of -500 HU. A semiautomatic method was used in which an observer chose an appropriate bronchus, and the bronchial wall thickness was measured by a computer. To detect the bronchial wall, we chose a recommended method of phase congruency. It is believed that this method is more accurate than the traditionally used "full-width at half-max" method in detecting bronchial boundaries, and especially in differentiating the bronchial wall from adjacent vessels.

Finally, bronchoscopy with EBUS was performed in all patients to measure bronchial wall thickness and its layers. Bronchofiberscopy was performed under local anaesthesia (lidocaine, 2%) and mild sedation with fentanyl (0.05 to 0.1 mg IV) and midazolam (2.5 to 5 mg IV). Ultrasonography was performed with a bronchofiberscope (BF1T180; Olympus; Tokyo, Japan), a 20-MHz ultrasonographic probe, and a processor (EU-ME1, Olympus, Tokyo, Japan). The ultrasound examination prolonged bronchoscopy by approximately 4 minutes. No complications after bronchoscopy with EBUS were observed. The ultrasound probe was placed in the lumen of segment 10 of the right bronchus (B10). Our method allowed us to discriminate 5 bronchial wall layers in COPD. Similarly to our previous study,<sup>14</sup> we analyzed the inner layers of the bronchial wall (layer 1 [L<sub>1</sub>] and layer 2 [L<sub>2</sub>]) separately, including the mucosa, submucosa, and smooth muscle, while the outer layers (layers 3 to 5 [L<sub>3-5</sub>]) that corresponded to cartilage were analyzed together (FIGURES 1 and 2).

The images selected from the video recorded during bronchoscopy were saved as bitmaps. Subsequently, the selected digital sequences of frames were imported to a dedicated software (Feature Extraction Software [FES], AGH, Kraków, Poland) for further analysis. FES was designed to process images, especially to convert data from the raster to vector format using the subpixel precision method. The FES software allowed us to measure the distance between 2 points on an image and to convert it to millimeters. The borders of the layers were marked manually.

An independent researcher chose 5 frames on which the laminar structure of the bronchial wall was best visualized. The 5 measurements of each layer (L<sub>1</sub>, L<sub>2</sub>, L<sub>3-5</sub>) were performed, and the mean values were treated as the final result.

All calculations were performed with a StatSoft, Inc. (2011) STATISTICA 10 data analysis software system. Categorical variables were presented as numbers and percentages. Continuous

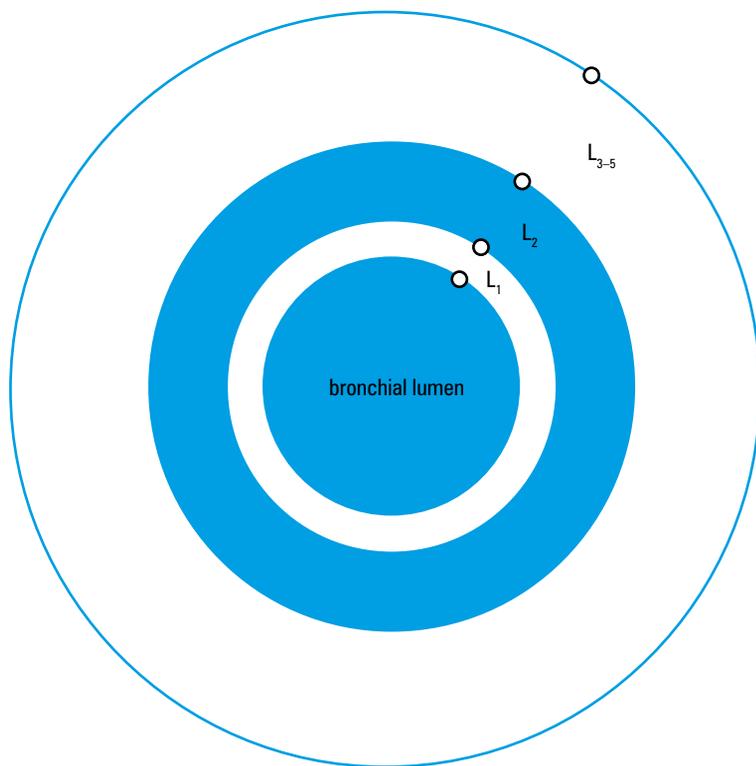

**FIGURE 1** Diagram of the bronchial wall layers

variables were expressed as mean  $\pm$  standard deviation or median and lower and upper quartiles, as appropriate. Normality (when needed) was assessed by the Shapiro–Wilk test. The Bland–Altman plot was used to analyze the agreement between CT scan and EBUS measurements.<sup>16</sup> The Kruskal–Wallis analysis of variance and the Mann–Whitney test were used for preliminary group comparisons.

We also used the general linear model for response variables, including qualitative and quantitative variables (covariates) and their interactions. This approach allowed us to eliminate the effect of age and sex differences among the studied groups on the results of the statistical analysis. The correlations between variables were estimated with the Spearman rank-order correlation. A  $P$  value of less than 0.05 was considered statistically significant.

**RESULTS** The study was performed in 35 patients with COPD; however, only 33 patients were included in the final analysis because the ultrasound images for 2 patients were not adequate for a reliable assessment of the bronchial wall. Bronchoscopy with EBUS was additionally performed in 15 control subjects and 15 patients with severe asthma. The severity of COPD and severe asthma was comparable ( $P = 0.8$ ). The  $FEV_1$  values in these 2 groups were statistically lower than in control subjects ( $P < 0.001$ ). The mean age of patients with COPD was significantly higher than in patients with asthma and controls ( $P < 0.001$ ). As regards sex distribution, men predominated in the COPD group (72.7%), while women predominated in the severe-asthma group (80%), which reflects the distribution in the general population. In COPD patients, the mean duration of the



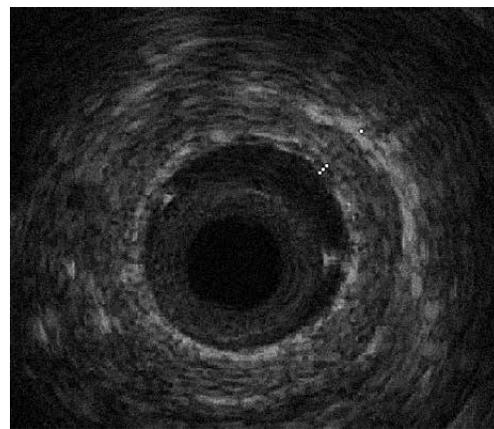

**FIGURE 2** Measurement of  $L_1$ ,  $L_2$ , and  $L_{3-5}$  thickness by endobronchial ultrasound

disease was  $9.3 \pm 7.8$  years and the mean pack-years was  $39.5 \pm 31.1$ . The proportion of smokers was significantly greater in the COPD group (97%) than in the severe-asthma group (13.3%,  $P < 0.001$ ). There was no significant difference in the number of patients with COPD using inhaled corticosteroids compared with those with severe asthma (90.9% vs 100%,  $P = 0.576$ ). The mean daily dose of fluticasone was comparable between patients with COPD and those with severe asthma ( $738.3 \pm 397.9 \mu\text{g}$  and  $924 \pm 280.7 \mu\text{g}$ , respectively,  $P = 0.105$ ). Additionally, 11 patients with COPD (33.3%) and 8 patients with severe asthma (53.3%,  $P = 0.32$ ) were taking oral corticosteroids. There was no significant difference between the mean daily dose of methylprednisolone in patients with COPD and those with severe asthma ( $8.4 \pm 4.2 \text{ mg}$  and  $7.5 \pm 4 \text{ mg}$ , respectively,  $P = 0.657$ ).

The analysis of the EBUS and CT measurements did not show significant differences ( $P = 0.1$ ), although the total bronchial wall thickness assessed using EBUS was slightly greater than that assessed with CT ( $1.192 \pm 0.079 \text{ mm}$  vs  $1.173 \pm 0.064 \text{ mm}$ ).

In our study, the total bronchial wall thickness in patients with COPD ( $1.192 \pm 0.079 \text{ mm}$ ) was significantly smaller than in patients with severe asthma ( $1.433 \pm 0.230 \text{ mm}$ ,  $P = 0.001$ ) and significantly greater than in control subjects ( $1.099 \pm 0.095 \text{ mm}$ ,  $P = 0.04$ ). Total bronchial wall thickness in patients with COPD positively correlated with RV ( $r = 0.6$ ,  $P = 0.007$ ), RV (%) ( $r = 0.5$ ,  $P = 0.05$ ), and RV/TLC ( $r = 0.5$ ,  $P = 0.02$ ), as measured with EBUS. Also in chest CT, total bronchial wall thickness positively correlated with RV ( $r = 0.5$ ,  $P = 0.04$ ). The thickness of the bronchial wall layers in patients with COPD was as follows:  $L_1 = 0.135 \pm 0.018 \text{ mm}$ ,  $L_2 = 0.151 \pm 0.026 \text{ mm}$ , and  $L_{3-5} = 0.906 \pm 0.065 \text{ mm}$ . The thickness of  $L_1$  and  $L_2$  in patients with COPD was significantly smaller than that in asthmatic patients ( $P = 0.05$  and  $P = 0.003$ , respectively) and comparable to control subjects (FIGURES 3 and 4). The thickness of  $L_{3-5}$ , corresponding to cartilage, was significantly greater in patients with severe asthma than in patients with COPD ( $P = 0.002$ ) and control subjects ( $P < 0.001$ ). The difference between the thickness

**FIGURE 3** Thickness of  $L_1$  in patients with chronic obstructive pulmonary disease (COPD), patients with severe asthma, and controls



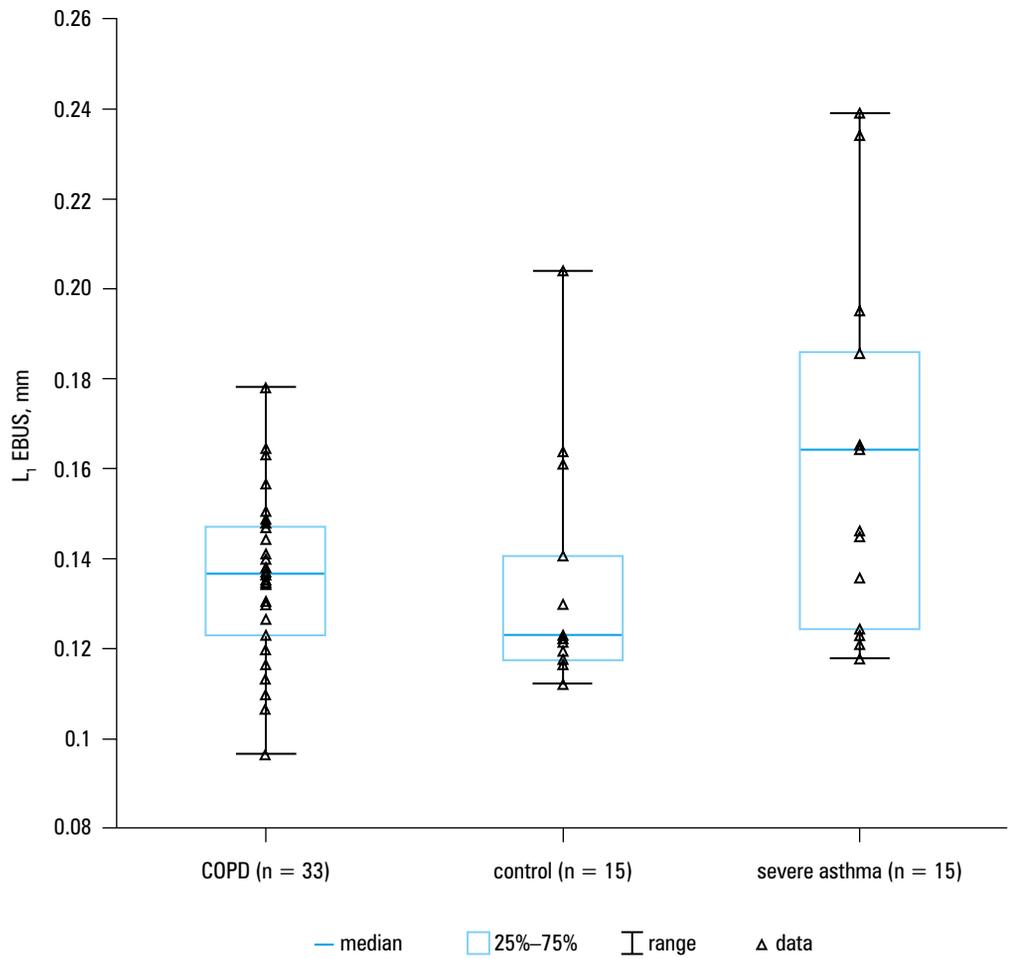

**FIGURE 4** Thickness of  $L_2$  in patients with chronic obstructive pulmonary disease (COPD), patients with severe asthma, and controls



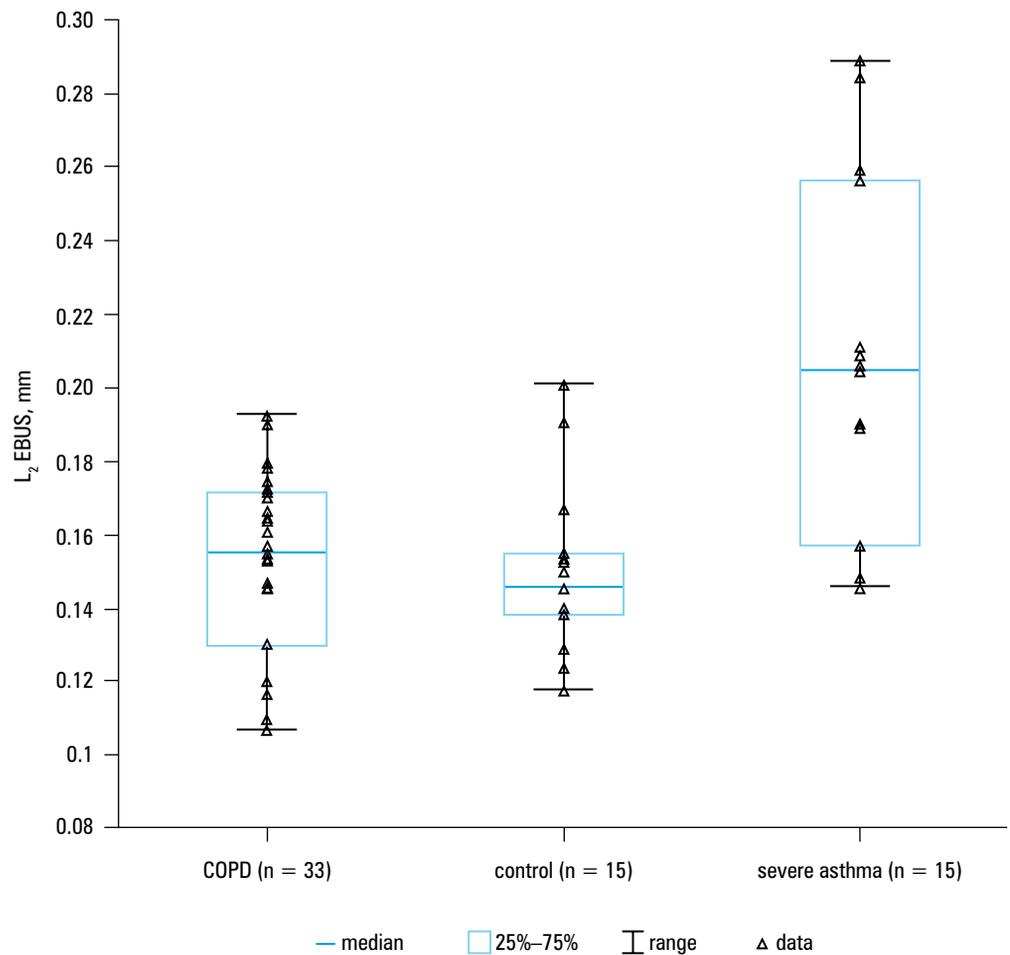

of  $L_{3-5}$  in patients with COPD and in control subjects showed borderline significance ( $P = 0.06$ ). There was no correlation between bronchial wall layers and  $FEV_1$ .

**DISCUSSION** COPD is a heterogeneous disease characterized by pathological changes in distal and proximal bronchi, lung parenchyma, and bronchial vessels.<sup>17,18</sup>

The diagnosis of COPD according to the GOLD guidelines is established on the basis of spirometry but this approach has some limitations, particularly when it comes to early diagnosis.<sup>19</sup> Thus, there is an ongoing search for new methods that would enable a more precise evaluation of the severity of obstructive diseases. An interesting alternative seems to be the use of imaging methods, notably chest CT.<sup>20-22</sup>

So far, none of the imaging methods have enabled a direct evaluation of small bronchi in COPD. An indirect method is the evaluation of air trapping in CT scans. However, in COPD, the evaluation of air trapping and its clinical impact is limited due to the coexistence of emphysema, unlike in asthma.<sup>23</sup>

Our study was the first attempt to use the ultrasound method to assess total bronchial wall thickness and its particular layers in COPD. Earlier, we showed the utility of EBUS in the assessment of remodeling in asthma.<sup>14</sup> In patients with COPD, bronchial wall thickness was significantly smaller than in asthmatics and significantly greater than in controls. A similar tendency was observed in a study by Kościuch et al<sup>24</sup> using chest CT. Also, Shimizu et al,<sup>25</sup> who tested groups of patients with comparable severity of lung disorders, identified significantly thicker bronchial walls at the third to fifth generation in patients with asthma as compared with patients with COPD and the control group. Bronchial wall thickness in COPD patients and in the control group did not differ significantly.

In patients with COPD, there was no correlation between total bronchial wall thickness and  $FEV_1$ . However, other studies yielded different results. Nakano et al<sup>26</sup> reported that a decreased  $FEV_1$  (% predicted) was associated with an increased airway wall area. Also, the study of Patel et al<sup>27</sup> showed that  $FEV_1$  (% predicted) was independently associated with airway wall thickness at a lumen perimeter of 10 and 20 mm.

In our study, total bronchial wall thickness in EBUS positively correlated with RV and RV (%), which are higher in patients with COPD. Also, a positive correlation was observed between total bronchial wall thickness in EBUS and the RV/TLC ratio, which is an indicator of hyperinflation. Our findings are confirmed by the study of Nakano et al,<sup>26</sup> who showed that airway thickening expressed as wall area percentage correlates with  $FEV_1$  and RV/TLC, but not with diffusing capacity of the lung for carbon monoxide.

In our study, bronchial wall layers were assessed in patients with COPD for the first time.

The thickness of  $L_1$  and  $L_2$  in patients with COPD was significantly smaller than in patients with severe asthma and did not differ when compared to control subjects. The thickness of  $L_{3-5}$ , corresponding to cartilage, was significantly greater in patients with severe asthma than in patients with COPD and the control group. No correlation between bronchial wall layers and  $FEV_1$  was found, contrary to the results in asthmatic patients.

Our study has several limitations. Firstly, the study was limited to measuring the bronchial wall thickness in segmental and subsegmental airways (greater than 2 mm) rather than in small bronchi. However, Nakano et al<sup>28</sup> showed that bronchial wall thickening observed in CT closely correlates with small airway dimensions in histological specimens and thus may indirectly indicate small airway disease. Secondly, the number of patients enrolled in the study was small, but this was due to the lack of consent for CT with high radiation exposure or for invasive techniques such as bronchoscopy with EBUS.

In conclusion, the results of our study showed for the first time that EBUS can be used to evaluate remodeling in COPD. A smaller total thickness of the bronchial wall and its layers and a lack of correlation with  $FEV_1$  was found in COPD patients, which is in contrast with the results observed earlier in asthmatics. This discrepancy confirms there is a difference in the pattern of remodeling that occurs in these obstructive diseases.

**Contribution statement** JS and KS conceived the idea for the study and contributed to the design of the research project. IGS, KG, ŁK, AA, GP, and MR were involved in data acquisition. JS and KS performed the bronchoscopy with EBUS. SM measured the total bronchial wall thickness and its layers from the images obtained during bronchoscopy. PŁ measured the total bronchial wall thickness in chest CT scans. AĆ analyzed the data. All authors edited and approved the final version of the manuscript.

**Acknowledgments** This study was supported by the grant No. N N402 466237 from the Ministry of Science and Higher Education, Poland. The Principal Investigator was KS.

## REFERENCES

- 1 Baraldo S, Turato G, Saetta M. Pathophysiology of the small airways in chronic obstructive pulmonary disease. *Respiration*. 2012; 84: 89-97.
- 2 Kaźmierczak M, Ciebada M, Pękala-Wojciechowska A, et al. Correlation of inflammatory markers with echocardiographic parameters of left and right ventricular function in patients with chronic obstructive pulmonary disease and cardiovascular diseases. *Pol Arch Med Wewn*. 2014; 124: 290-297.
- 3 Abramson MJ, Perret JL, Dharmage SC, et al. Distinguishing adult-onset asthma from COPD: a review and a new approach. *Int J Chron Obstruct Pulmon Dis*. 2014; 9: 945-962.
- 4 Śladek K. [Remodelling in obstructive diseases and treatment]. *Pol Merkur Lekarski*. 2010; 29: 227-230. Polish.
- 5 Postma DS, Reddel HK, ten Hacken NH, van den Berge M. Asthma and chronic obstructive pulmonary disease: similarities and differences. *Clin Chest Med*. 2014; 35: 143-156.
- 6 Kosciuch J, Krenke R, Gorska K, et al. Comparison of airway wall remodeling in asthma and COPD: biopsy findings. *Respir Care*. 2012; 57: 557-564.

- 7 Jeffery PK. Remodeling in asthma and chronic obstructive lung disease. *Am J Respir Crit Care Med.* 2001; 164: 28-38.
- 8 Bourdin A, Serre I, Flamme H, et al. Can endobronchial biopsy analysis be recommended to discriminate between asthma and COPD in routine practice? *Thorax.* 2004; 59: 488-493.
- 9 Zhang Y, Xiao W, Jiang Y, et al. Levels of components of the urokinase-type plasminogen activator system are related to chronic obstructive pulmonary disease parenchymal destruction and airway remodelling. *J Int Med Res.* 2012; 40: 976-985.
- 10 Hogg JC, McDonough JE, Gosselink JV, Hayashi S. What drives the peripheral lung-remodeling process in chronic obstructive pulmonary disease? *Proc Am Thorac Soc.* 2009; 6: 668-672.
- 11 Vignola AM, Paganin F, Capiu L, et al. Airway remodelling assessed by sputum and high-resolution computed tomography in asthma and COPD. *Eur Respir J.* 2004; 24: 910-917.
- 12 Camiciottoli G, Bigazzi F, Paoletti M, et al. Pulmonary function and sputum characteristics predict computed tomography phenotype and severity of COPD. *Eur Respir J.* 2013; 42: 626-635.
- 13 Dournes G, Laurent F, Coste F, et al. Computed tomographic measurement of airway remodeling and emphysema in advanced chronic obstructive pulmonary disease. Correlation with pulmonary hypertension. *Am J Respir Crit Care Med.* 2015; 191: 63-70.
- 14 Soja J, Grzanka P, Sladek K, et al. The use of endobronchial ultrasonography in assessment of bronchial wall remodeling in patients with asthma. *Chest.* 2009; 136: 797-804.
- 15 Kita T, Fujimura M, Kurimoto N, et al. Airway wall structure assessed by endobronchial ultrasonography and bronchial hyperresponsiveness in patients with asthma. *J Bronchology Interv Pulmonol.* 2010; 17: 301-306.
- 16 Bland JM, Altman DG. Statistical methods for assessing agreement between two methods in clinical measurement. *Lancet.* 1986; 1: 307-310.
- 17 Davidson W, Bai TR. Lung structural changes in chronic obstructive pulmonary diseases. *Curr Drug Targets Inflamm Allergy.* 2005; 4: 643-649.
- 18 Paredi P, Barnes PJ. The airway vasculature: recent advances and clinical implications. *Thorax.* 2009; 64: 444-450.
- 19 Raghavan N, Mclvor RA. Emerging concepts and therapies for chronic obstructive pulmonary disease. *Pol Arch Med Wewn.* 2013; 123: 303-308.
- 20 Nimura Y, Kitasaka T, Honma H, et al. Assessment of COPD severity by combining pulmonary function tests and chest CT images. *Int J Comput Assist Radiol Surg.* 2013; 8: 353-363.
- 21 Nishio M, Matsumoto S, Tsubakimoto M, et al. Paired inspiratory/expiratory volumetric CT and deformable image registration for quantitative and qualitative evaluation of airflow limitation in smokers with or without COPD. *Acad Radiol.* 2015; 22: 330-336.
- 22 Nakano Y, Muller NL, King GG, et al. Quantitative assessment of airway remodeling using high-resolution CT. *Chest.* 2002; 122: 271S-275S.
- 23 COPD Gene CT Workshop Group: Barr RG, Berkowitz EA, Bigazzi F, et al. A combined pulmonary-radiology workshop for visual evaluation of COPD: study design, chest CT findings and concordance with quantitative evaluation. *COPD.* 2012; 9: 151-159.
- 24 Kosciuch J, Krenke R, Gorska K, et al. Airway dimensions in asthma and COPD in high resolution computed tomography: can we see the difference? *Respir Care.* 2013; 58: 1335-1342.
- 25 Shimizu K, Hasegawa M, Makita H, et al. Airflow limitation and airway dimensions assessed per bronchial generation in older asthmatics. *Respir Med.* 2010; 104: 1809-1816.
- 26 Nakano Y, Muro S, Sakai H, et al. Computed tomographic measurements of airway dimensions and emphysema in smokers. Correlation with lung function. *Am J Respir Crit Care Med.* 2000; 162: 1102-1108.
- 27 Patel BD, Coxson HO, Pillai SG, et al. International COPD Genetics Network. Airway wall thickening and emphysema show independent familial aggregation in chronic obstructive pulmonary disease. *Am J Respir Crit Care Med.* 2008; 178: 500-505.
- 28 Nakano Y, Wong JC, de Jong PA, et al. The prediction of small airway dimensions using computed tomography. *Am J Respir Crit Care Med.* 2005; 171: 142-146.

# Ocena remodelingu w przewlekłej obturacyjnej chorobie płuc przy wykorzystaniu metod obrazowych

Jerzy Soja<sup>1,2</sup>, Piotr Łoboda<sup>3</sup>, Sławomir Mikrut<sup>4</sup>, Adam Ćmiel<sup>5</sup>,  
Iwona Gross-Sondej<sup>2</sup>, Karolina Górka<sup>1,2</sup>, Łukasz Kasper<sup>1,2</sup>, Anna Andrychiewicz<sup>2</sup>,  
Grażyna Pulka<sup>6</sup>, Michał Reid<sup>1</sup>, Krzysztof Sładek<sup>1,2</sup>

1 II Katedra Chorób Wewnętrznych, Uniwersytet Jagielloński, Collegium Medicum, Kraków

2 Oddział Kliniczny Pulmonologii, Szpital Uniwersytecki w Krakowie, Kraków

3 Zakład Radiologii, Szpital Uniwersytecki w Krakowie, Kraków

4 Wydział Geodezji Górniczej i Inżynierii Środowiska, Akademia Górniczo-Hutnicza im. Stanisława Staszica w Krakowie, Kraków

5 Wydział Matematyki Stosowanej, Akademia Górniczo-Hutnicza im. Stanisława Staszica w Krakowie, Kraków

6 Oddział Kliniczny Alergii i Immunologii, Szpital Uniwersytecki w Krakowie, Kraków

## SŁOWA KLUCZE

przebudowa ściany oskrzeli, przewlekła obturacyjna choroba płuc, tomografia komputerowa, ultrasonografia wewnątrzoskrzelowa

## STRESZCZENIE

**WPROWADZENIE** Spirometria odgrywa kluczową rolę w diagnostyce przewlekłej obturacyjnej choroby płuc (POChP), podczas gdy metody obrazowe, w tym ultrasonografia wewnątrzoskrzelowa (*endobronchial ultrasound* – EBUS) i tomografia komputerowa (TK) klatki piersiowej, wydają się przydatne w badaniu zmian strukturalnych w płucach.

**CELE** Celem badania była ocena przebudowy ściany oskrzeli (remodeling) u chorych na POChP w oparciu o EBUS i TK klatki piersiowej.

**PACJENCI I METODY** Do badania włączono 33 chorych na POChP, 15 pacjentów z ciężką astmą i 15 osób z grupy kontrolnej. U wszystkich chorych zostały wykonane badania czynności płuc oraz bronchoskopia z EBUS w celu pomiaru całkowitej grubości ściany oskrzeli i jej poszczególnych warstw. Dodatkowo u chorych na POChP została wykonana TK klatki piersiowej z pomiarem całkowitej grubości ściany oskrzeli.

**WYNIKI** Całkowita grubość ściany oskrzeli oceniana w badaniu EBUS była znacznie mniejsza u chorych na POChP ( $1,192 \pm 0,079$  mm) niż u pacjentów z astmą ( $1,433 \pm 0,230$  mm;  $p = 0,001$ ) i znacznie większa niż w grupie kontrolnej ( $1,099 \pm 0,095$  mm;  $p = 0,04$ ) oraz dodatnio korelowała ze stosunkiem objętości zalegającej (*residual volume* – RV) do całkowitej pojemności płuc ( $r = 0,6$ ;  $p = 0,02$ ), RV ( $r = 0,6$ ;  $p = 0,007$ ) i RV (%) ( $r = 0,5$ ;  $p = 0,05$ ). U chorych na POChP grubość warstw ściany oskrzeli wyniosła:  $L_1 = 0,135 \pm 0,018$  mm,  $L_2 = 0,151 \pm 0,026$  mm,  $L_{3-5} = 0,906 \pm 0,065$  mm. Nie stwierdzono korelacji pomiędzy grubością warstw ściany oskrzeli i natężoną objętością wydechową pierwszosekundową.

**WNIOSKI** Wyniki badania wykazały, że EBUS jest przydatną metodą w ocenie warstw ściany oskrzeli nie tylko u chorych na astmę oskrzelową, ale także na POChP, i sugeruje odmienny charakter przebudowy ściany oskrzeli w obu chorobach.

Adres do korespondencji:  
dr hab. med. Jerzy Soja, II Katedra Chorób Wewnętrznych, Uniwersytet Jagielloński, Collegium Medicum, ul. Skawińska 8, 31-066 Kraków, tel.: 12 430 52 66, fax: 12 430 52 66, e-mail: jerzy.soja@uj.edu.pl  
Praca wpłynęła: 03.06.2015.  
Przyjęta do druku: 07.08.2015.  
Publikacja online: 07.08.2015.  
Nie zgłoszono sprzeczności interesów.

Pol Arch Med Wewn. 2015; 125 (9): 659-665  
Copyright by Medycyna Praktyczna, Kraków 2015