

Complete recovery of a patient with cardiogenic shock due to parvovirus B19 fulminant myocarditis after treatment with extracorporeal membrane oxygenation and intravenous immunoglobulin

Rafał Drwiła¹, Paweł Rubiś², Bogusław Kapelak³, Lucyna Rudnicka-Sosin⁴, Sabine Pankuweit⁵, Andrzej Gackowski⁶

¹ Department of Intensive Therapy, John Paul II Hospital, Kraków, Poland

² Department of Cardiac and Vascular Diseases, John Paul II Hospital, Kraków, Poland

³ Department of Cardiovascular Surgery and Transplantology, John Paul II Hospital, Kraków, Poland

⁴ Department of Pathology, John Paul II Hospital, Kraków, Poland

⁵ Department of Cardiology, University Hospital Giessen and Marburg GmbH, Marburg, Germany

⁶ Department of Coronary Disease and Heart Failure, Institute of Cardiology, Jagiellonian University, Medical College, John Paul II Hospital, Kraków, Poland

Fulminant myocarditis (FM) is a rare subtype of acute myocarditis characterized by a rapid onset, dramatic course, and poor outcome.¹ Epidemiological data are scarce but only 27 of 1098 patients (2.5%) with more than 14 infiltrating lymphocytes in cardiac biopsy samples met the criteria of FM in the Marburg Myocarditis Registry.² The World Heart Federation consensus introduced a cut-off value of 50 infiltrating cells/mm² or higher as a diagnostic criterion.³ The etiology is noninfectious and infectious with predominance of cardiotropic viruses. Mechanical circulatory support including intraaortic balloon pump (IABP), extracorporeal membrane oxygenation (ECMO), and ventricular assist devices has become the cornerstone of treatment for circulatory collapse.⁴ A treatment of FM has not been precisely defined. Intravenous immunoglobulins are used in biopsy-confirmed viral myocarditis and immunosuppression in autoimmune reactive myocarditis.⁵

A previously fit and well 30-year-old physical worker was admitted to our intensive care unit in a critical state because of acute chest discomfort and cardiopulmonary collapse of an unknown origin. Initial electrocardiography showed ST-segment elevation in leads V₁–V₃ and deep ST-segment depression in leads V₅–V₆. The patient was referred for urgent coronary angiography but it did not reveal any abnormalities. Because of persistent hypotension of 80/40 mmHg, IABP was

inserted. Chest X-ray showed overt congestion (FIGURE 1A). The initial transthoracic echocardiography revealed extreme dysfunction of moderately dilated left ventricle (left ventricular ejection fraction [LVEF], 10%; left ventricular end-diastolic diameter [LVEDd], 61 mm). Right ventricular systolic function was normal and no signs of acute pulmonary embolism, cardiac tamponade, or valvular pathology were noted (FIGURE 1B). Baseline



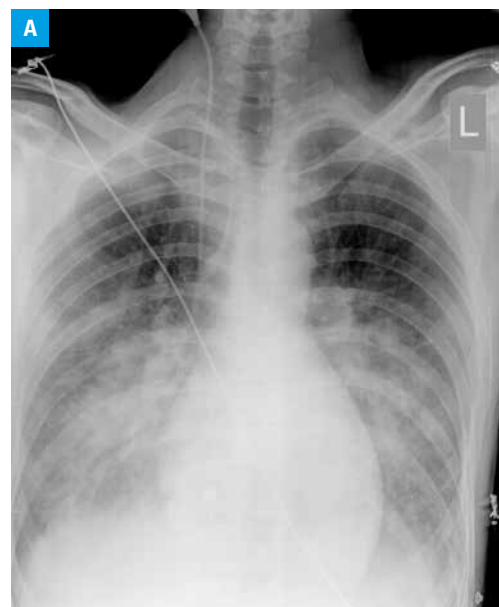

Correspondence to:
Paweł Rubiś, MD, Oddział
Kliniczny Chorób Serca i Naczyń,
Krakowski Szpital Specjalistyczny
im. Jana Pawła II, ul. Piłsudskiego
80, 31-202 Kraków, Poland,
phone: +48-12-614-22-87, fax:
+48-12-614-423-43-76, e-mail:
pawelrub@poczta.onet.pl

Received: January 1, 2015.

Revision accepted: February 4, 2015.

Published online: February 10, 2015.

Conflict of interest: none declared.

Pol Arch Med Wewn. 2015;

125 (3): 199-201

Copyright by Medycyna Praktyczna,

Kraków 2015

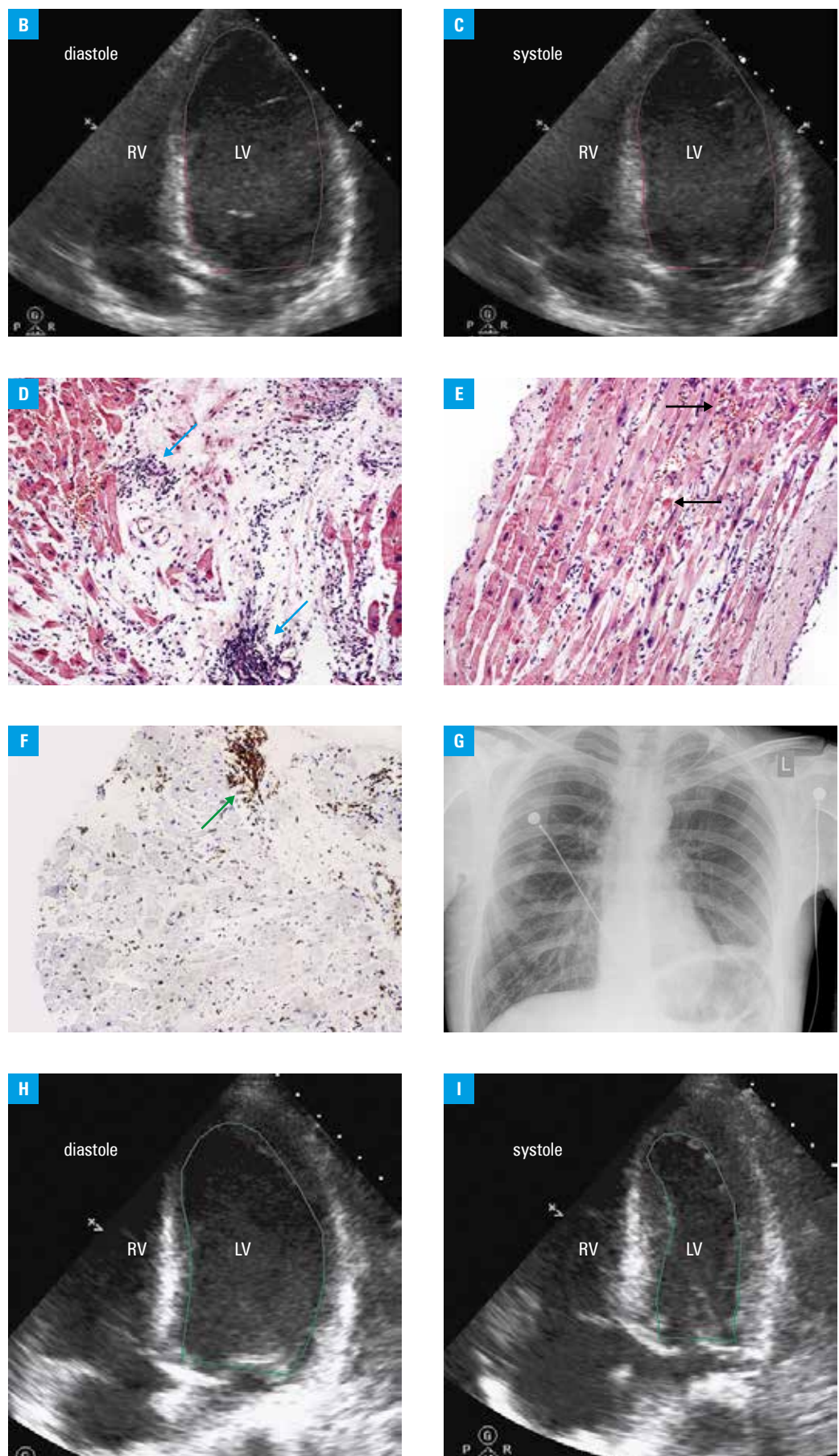

FIGURE 1 **A** – initial A-P chest X-ray with overt pulmonary congestion and enlarged cardiac silhouette; **BC** – admission transthoracic echocardiogram (TTE) documenting severe left ventricular (LV) dysfunction (LV ejection fraction [LVEF], 10%); **D** – LV endomyocardial biopsy sample (hematoxylin and eosin staining) showing lymphocytic infiltrates (blue arrows); **E** – destruction of cardiomyocytes and reactive fibrosis (black arrows), **F** – immunohistochemistry: CD3⁺ T cell infiltrates (green arrow); **G** – a marked decrease of pulmonary congestion and reduction of the cardiac silhouette size; **HI** – TTE on day 9 of hospitalization: near-to-normal LV contractility (EF, 50%)

laboratory tests were as follows: white blood cell count, 23 G/l; C-reactive protein (CRP), 120 mg/l (upper normal limit [UNL], <5); alanine transaminase, 106 U/l (UNL, <41); aspartate transaminase, 251 U/l (UNL, <40); international normalized ratio, 1.92 (UNL, 0.85–1.15); creatinine kinase (CK), 4583 U/l (UNL, <190); CK-MB, 126 U/l (UNL, <24); and high-sensitivity troponin T (hs-TnT), 4.03 ng/ml (UNL, <0.014). IABP was replaced by the venoarterial ECMO system. A working diagnosis of fulminant myocarditis was made, and the patient was scheduled for urgent endomyocardial biopsy, which was performed under fluoroscopic and echocardiographic guidance. Hematoxyline and eosin staining showed infiltration of mononuclear cells (**FIGURE 1D**, arrows), destruction of cardiomyocytes, and reactive fibrosis (**FIGURE 1E**, arrows). Immunohistochemistry indicated the infiltrating cells to be CD3⁺ T cells and CD68⁺ macrophages (**FIGURE 1F**, arrow). Histopathological and immunohistochemistry studies confirmed the diagnosis of myocarditis. Based on real-time polymerase chain reaction and in situ hybridization, the offending factor was diagnosed to be parvovirus B19. An intravenous immunoglobulin treatment with Pentaglobin[®] was administered for 3 days. The patient's clinical status and chest X-ray results were gradually improving (**FIGURE 1G**). On day 16, ECMO was safely removed. On day 28, the patient was transferred to a cardiac unit, and after 4 days, he was discharged home in a good clinical condition. Final echocardiography revealed normalization of the left ventricular cavity (LVEDd, 52 mm; LVESd, 32 mm) and improvement of LVEF to 50% (**FIGURE 1H**). The remaining parameters also normalized (CRP levels, 3.8 mg/l; CK, 78 U/l; CK-MB, 26 U/l; and hs-TnT, 0.028 ng/ml).

REFERENCES

- 1 Caforio AL, Pankuweit S, Arbustini E, et al. European Society of Cardiology Working Group on Myocardial and Pericardial Diseases. Current state of knowledge on aetiology, diagnosis, management, and therapy of myocarditis: a position statement of the European Society of Cardiology Working Group on Myocardial and Pericardial Diseases. *Eur Heart J*. 2013; 34: 2636-2648.
- 2 Pankuweit S, Moll R, Baandrup U, et al. Prevalence of the parvovirus B19 genome in endomyocardial biopsy specimens. *Hum Pathol*. 2003; 34: 497-503.
- 3 Maisch B, Bultman B, Factor S. World Heart Federation consensus conference's definition on inflammatory cardiomyopathy (myocarditis): report from two expert committees on histology and viral cardiomyopathy. *Heartbeat*. 1999; 4: 3-4.
- 4 Mody KP, Takayama H, Landes E, et al. Acute mechanical circulatory support for fulminant myocarditis complicated by cardiogenic shock. *J Cardiovasc Transl Res*. 2014; 7: 156-164.
- 5 Frustaci A, Russo MA, Chimenti C. Randomized study on the efficacy of immunosuppressive therapy in patients with virusnegative inflammatory cardiomyopathy: the TIMIC study. *Eur Heart J*. 2009; 30: 1995-2002.