

Is determination of transition zone volume by transrectal ultrasound in patients with clinically benign prostatic enlargement sufficiently reliable in the clinical setting?

Tomasz Szopinski¹, Tomasz Golabek¹, Andrzej Borówka², Piotr Chłosta¹

¹Department of Urology, Jagiellonian University Medical College, Krakow, Poland

²1st Department of Urology of the Postgraduate Medical Education Centre, European Health Centre, Otwock, Poland

Videosurgery Miniinv 2014; 9 (3): 398–403

DOI: 10.5114/wiitm.2014.43128

Abstract

Introduction: Controversies exist regarding the accuracy of transrectal ultrasound (TRUS) determination of transition zone volume (TZV) when compared with enucleated adenoma weight.

Aim: To determine the accuracy and reliability of measurements of the TZV by TRUS, by comparing preoperative radiological findings with the enucleated prostate adenoma volume, measured by fluid displacement volumetry (FDV), after retropubic prostatectomy performed by the Millin method, and, moreover, to evaluate changes in the surgical capsule size in the intermediate postoperative period.

Material and methods: We measured TZV preoperatively using TRUS and postoperatively with FDV in 112 patients who underwent retroperitoneal prostatectomy for benign prostatic hyperplasia (BPH).

Results: The TRUS volume correlated well with specimen volumes ($r = 0.945$, $p < 0.0001$). The median (quartile 1, quartile 3) absolute error was 7.35 ml (4.15 ml, 9.28 ml) and the median percent error was 9.12% (4.75%, 14.98%). Percent error, but not absolute error, was significantly related to TRUS TZV ($p < 0.001$ and 0.217, respectively). Adenomas > 80 cc were associated with lower percent error. The median volume of the residual prostate tissue measured 3.5 years after prostatectomy was 92.65 cc (65.75 cc, 109.58 cc), whereas the median volume of the surgical capsule, depending on the equation used for its calculation, was 24.80 cc (16.25 cc, 37.37 cc) and 31.43 cc (23.14 cc, 43.32 cc).

Conclusions: The TRUS TZV correlated well with values determined by FDV. It can be reliably used in clinical management of BPH.

Key words: simple prostatectomy, transition zone volume, transrectal ultrasound, benign prostatic enlargement.

Introduction

Although the transition zone (TZ) of the prostate accounts for less than 5% to 10% of the prostate gland volume, its significance for both benign and malignant pathologies cannot be underestimated [1, 2]. It is the exclusive site of origin of benign prostatic hyperplasia with a minor contribution from the periurethral glands [1, 3]. The transition zone also

has clinical relevance in patients with prostate cancer and its evaluation may be useful for diagnosis, staging, and treatment planning [4, 5].

Moreover, the measurements of the transition zone volume (TZV), which corresponds to the volume of the adenoma, often determine the modality of treatment for benign prostatic hyperplasia (BPH), including minimally invasive techniques and surgical approach [6].

Address for correspondence

Tomasz Gołabek MD, PhD, Department of Urology, Jagiellonian University Medical College, 18 Grzegorzewska St, 31-531 Krakow, Poland, phone: +48 690 999 122, e-mail: elementare@op.pl

The entire prostate and TZ volumes are most commonly estimated with transrectal ultrasound (TRUS). However, TZV measurement is operator dependent [7, 8]. Moreover, controversies exist regarding the accuracy of TRUS determination of TZV when compared with enucleated adenoma weight. While some authors have reported significant discrepancies [9, 10] others have found no differences [11, 12]. However, as all studies included a limited number of patients, some analysed specimens were only obtained following transurethral resection of the prostate or after suprapubic prostatectomy, or TZV determined by TRUS was compared with measured weight, the conclusions reached could have been adversely affected.

Aim

Therefore, the aim of this study was to determine the accuracy and reliability of measurements of TZV by transrectal ultrasound, by comparing preoperative radiological findings with the enucleated prostate adenoma volume, measured by fluid displacement volumetry, after retropubic prostatectomy performed by the Millin method. Moreover, we evaluated the residual prostate tissue by TRUS 3.5 years after the procedure to assess changes in its volume in the intermediate postoperative period.

Material and methods

The study was approved by the local research ethics committee, and all the procedures were carried out in accordance with the Helsinki Declaration of 1975, as revised in 1983. One hundred and twelve consecutive patients, who underwent retropubic prostatectomy (Millin operation) for histologically confirmed BPH, were included. All patients underwent TRUS before surgery, performed using a model 3535 Brüel and Kjaer (Denmark) system with a 7 MHz multiplanar transrectal transducer. The prostate was scanned in the transverse and sagittal planes with the subjects in the left lateral decubitus position. Preoperative and postoperative prostate volumes were determined using the formula for a prolate ellipsoid ($\pi/6 \times \text{width} \times \text{length} \times \text{height}$) [13]. The width was the longest section on the transverse scan, length was the greatest anteroposterior distance on a sagittal scan, and height was the longest cephalic to caudal dimension in the sagittal plane.

The transverse, anteroposterior, and longitudinal dimensions of the transition zone were measured in the same planes in which total prostate dimensions were determined. The width of the TZ was measured starting from the inner part of the capsule, the length from the inner part of the capsule to the clear limit of the TZ at the verumontanum, and height from the bladder neck to the clear inferior limit. The volume of the TZ was estimated using the prolate ellipsoid formula.

The volume of the enucleated prostate adenoma was assessed immediately after the surgery using fluid displacement volumetry [14]. For this, the prostate adenoma specimen was placed in a transparent container filled with normal saline solution and the initial and final volumes were measured. The prostate volume was equal to the difference between final and initial volumes.

The volume of residual prostate tissue immediately after surgery, i.e. the surgical capsule, was calculated using two equations: i) by subtracting TZ volume from preoperative prostate volume measured by TRUS and ii) by subtracting prostate adenoma volume measured by fluid displacement volumetry from preoperative prostate volume determined by transrectal ultrasound.

To gauge the accuracy of TRUS volume, for estimating specimen volume determined by fluid displacement volumetry we calculated the absolute error using the formula: TRUS TZ volume (TZV) – adenoma volume measured by fluid displacement volumetry (AV). Similarly, the percent error in measurement was calculated using the following formula: $[\text{TZV} - \text{AV}] / \text{AV} \times 100\%$.

Statistical analysis

Since data in the studied group were not distributed in a Gaussian manner, the difference in median prostate adenoma volume and median TZV was evaluated by the Mann-Whitney U test. A p value of < 0.05 was considered statistically significant. The Statistical Package for the Social Sciences (SPSS) was used for all statistical analyses.

Spearman's correlation coefficient and linear regression analysis were applied to determine the correlation of preoperative and postoperative prostate gland with TZV measured by the immersion method. The degree of association of the enucleated adenoma volume, measured by the immersion method with estimated transrectal ultrasound vol-

ume of the transition zone, was also calculated by Spearman's correlation coefficient. The dependence of prostate adenoma volume, evaluated by the immersion method, on TZV was evaluated by linear regression analysis. Spearman's correlation coefficient and simple linear regression were used to determine the correlation of residual prostate tissue calculated immediately postoperatively with resid-

Table I. Patient demographics, TRUS volume, specimen volume, absolute and percent errors

Variable	N	Value
Age, mean \pm SD	112	70.58 \pm 5.93
Median TPV (Q1, Q3)	112	114.34 (96.38, 130.13)
Median TZV (Q1, Q3)	112	81.65 (70.53, 99.90)
Median AV (Q1, Q3)	112	80.00 (61.00, 93.00)
Median TPV3 (Q1, Q3)	112	92.65 (65.75, 109.58)
<i>p</i> Value TZV vs. AV	112	< 0.001
Median TZV-AV (Q1, Q3)	112	7.35 (4.15, 9.28)
Median TPV-AV (Q1, Q3)	112	31.43 (23.14, 43.32)
Median TPV-TZV (Q1, Q3)	112	24.80 (16.25, 37.37)
TZV/AVx100%	112	91.65 (86.98, 95.47)
TPV/AVx100%	112	70.05 (59.73, 78.70)
TPV3/AVx100%	112	85.73 (70.48, 106.41)
Absolute error (entire group)	112	7.35 (4.15, 9.28)
Percent error (entire group)	112	9.12 (4.75, 14.98)
Absolute error (TZ \leq 80cc)	48	8.10 (5.30, 9.78)
Percent error (TZ \leq 80cc)	48	13.68 (8.27, 16.48)
Absolute error (TZ > 80cc)	64	6.55 (2.93, 9.00)
Percent error (TZ > 80cc)	64	6.69 (3.07, 9.68)
<i>p</i> Value for absolute error \leq 80 cc vs. \leq 80 cc	112	0.217
<i>p</i> Value for percent error \leq 80 cc vs. \leq 80 cc	112	< 0.001

Mean age is expressed in years; SD – standard deviation, SD is expressed in years, TPV – total prostate volume estimated preoperatively by TRUS, TZV – transition zone volume estimated preoperatively by TRUS, AV – adenoma volume determined by fluid displacement volumetry, TPV3 – residual prostate tissue volume estimated by TRUS 3.5 years after retropubic prostatectomy; TZV/AVx100% – the median percent of TZV estimated preoperatively by TRUS that corresponds to adenoma volume determined by fluid displacement volumetry; TPV/AVx100% – the median percent of TPV estimated preoperatively by TRUS that corresponds to adenoma volume determined by fluid displacement volumetry; TPV3/AVx100% – the median percent of TPV3 estimated by TRUS 3.5 years after retropubic prostatectomy that corresponds to adenoma volume determined by fluid displacement volumetry, vs. – versus, n – number of patients

ual prostate measured 3.5 years following surgery. The difference in median prostate adenoma volume and median TZV was evaluated by the Mann-Whitney *U* test.

Results

The median values of volumes determined in 112 patients are presented in Table I. The median (low quartile, high quartile) TZV measured by TRUS was 81.65 cc (70.53 cc, 99.90 cc), whereas the corresponding volume of the enucleated adenoma was 80.00 ml (61.00 ml, 93.00 ml). The difference between the estimate with TRUS and the surgical specimen was statistically significant ($p < 0.001$).

The median volume of the entire prostate determined by TRUS preoperatively was 114.34 cc (96.38 cc, 130.13 cc). The median volumes of the surgical capsule calculated by subtraction of TZV from preoperative prostate volume measured by TRUS, and also by subtracting prostate adenoma volume, measured by fluid displacement volumetry, from preoperative prostate volume determined by transrectal ultrasound were 24.80 cc (16.25 cc, 37.37 cc) and 31.43 cc (23.14 cc, 43.32 cc), respectively.

The correlation between the TZV estimated by TRUS and by fluid displacement volumetry ($r = 0.945$, $p < 0.0001$, Figure 1) was statistically significant. The correlations between the adenoma volume measured by fluid displacement volumetry and the preoperative prostate volume estimated by TRUS ($r = 0.633$, $p < 0.0001$, Figure 2), and between the

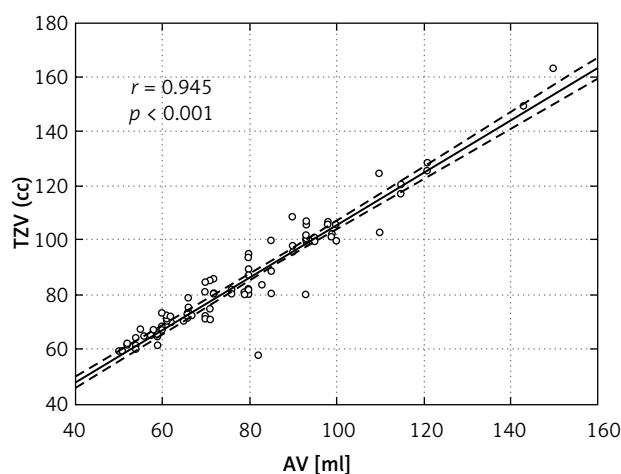

Figure 1. Scatterplot and line of best fit for TRUS TZV as function of specimen volume (AV) estimated by fluid displacement volumetry

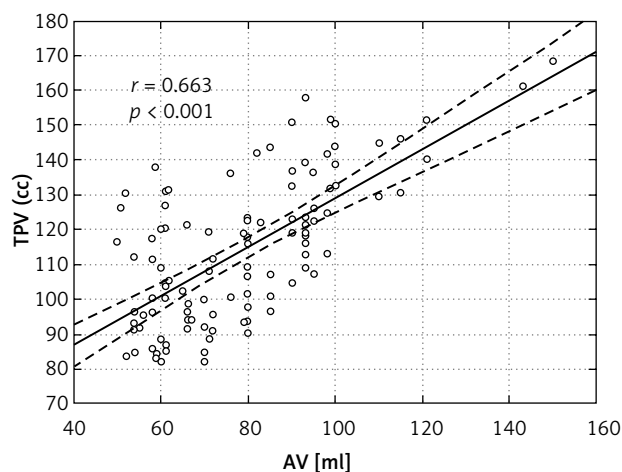

Figure 2. Scatterplot and line of best fit for TRUS total prostate volume (TPV) as function of specimen volume (AV) estimated by fluid displacement volumetry

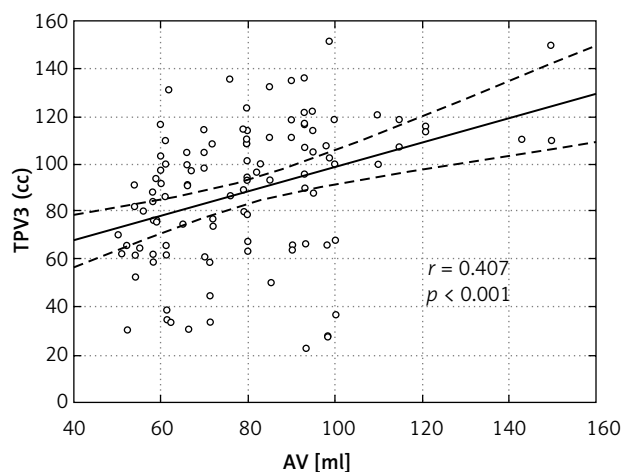

Figure 3. Scatterplot and line of best fit for residual tissue volume estimated by TRUS 3.5 years following surgery (TPV3) as function of specimen volume (AV) estimated by fluid displacement volumetry

adenoma volume measured by fluid displacement volumetry and residual prostate tissue determined by TRUS on average 3.5 years (42 months) (\pm SD = 6.51 months) after surgery ($r = 0.407$, $p < 0.0001$, Figure 3), were both statistically significant. No correlation was found between the surgical capsule calculated immediately after surgery and estimated by TRUS 3.5 years after retropubic prostatectomy.

Overall, median absolute error was 7.35 ml (4.15 ml, 9.28 ml), and median percent error was 9.12% (4.75%, 14.98%). Percent error was significantly associated with TRUS TZV with higher TRUS volumes associated with lower percent error ($p < 0.001$). The greatest percent error was seen in patients with TRUS TZ volume of 80 cc or less (Figure 4).

Discussion

Accurate measurement of the prostate gland size is important in clinical settings as it determines BPH management and prostate cancer risk classification. The volume of the TZ of the prostate influences the choice of surgical technique in patients with symptomatic benign prostatic hyperplasia [6]. The TRUS has been the most commonly used method for TZV estimation. Although it remains a gold standard in determining prostate size in patients with benign disease, it is not, however, without inaccuracies [7, 8]. The accuracy of prostate TZV estimations in patients with BPH has been a subject of several studies, but these have involved either small co-

horts, limiting their analyses to specimens obtained following transurethral resection of the prostate or after suprapubic prostatectomy, or compared TZV determined by TRUS with measured weight [9, 11, 12]. Whereas prostate weight and volume are theoretically interchangeable since the specific gravity of prostate tissue is 1.05, only the former is a true measurement and the latter is mathematically calculated [15]. Hence, there is a potential risk that conclusions drawn based on the above association

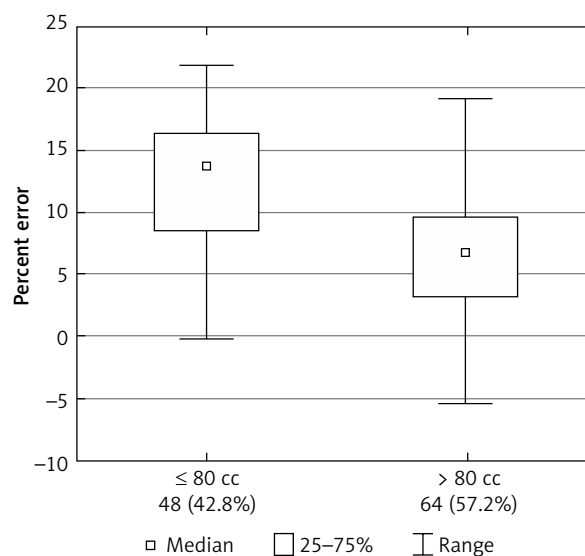

Figure 4. Box plot of percent error shows number and percent of patients per category for TRUS TZV of ≤ 80 cc and > 80 cc

would be invalid. In the present study we sought to determine the general comparability of estimated volumes by TRUS when compared with volumes determined by fluid displacement volumetry.

In our cohort of 112 men who underwent retropubic prostatectomy for symptomatic BPH, we found that TRUS TZV estimation correlated well with volume of adenoma specimen determined by fluid displacement volumetry ($r = 0.945$, $p < 0.0001$).

Consistent with other reports, we found that TRUS volume accuracy (expressed in this study as percent error) depends on TRUS volume [16–18]. In the present study, men with smaller adenoma volume (< 80 cc) had the greatest percent error.

In a study by Matthews *et al.*, TRUS volume overestimation was noted in glands smaller than 30 cc and underestimation in larger than 50 cc [19]. Terris and Stamey noted that it may be more accurate to apply a prolate spheroid formula, for smaller glands (less than 80 g), and use other equation for larger prostates [16].

In our study median TRUS TZV was 81.65 cc (70.53 cc, 99.90 cc) and median retropubic prostatectomy specimen volume was 80.00 ml (61.00 ml, 93.00 ml), giving a correction factor of $(80.00/81.65) = 0.97$. In terms of clinical accuracy, the fact that the correction factor was not much different than 1.0 implies that TRUS volume can be used clinically without correction.

In addition, although percent error depended on TRUS volume, the absolute error was not affected by prostate size (8.10 ml and 6.55 ml in ≤ 80 cc and > 80 cc, respectively, $p = 0.217$). Therefore, TRUS can be used to estimate TZV regardless of its size.

In this study we also estimated volume of the residual tissue following retropubic prostatectomy (i.e. surgical capsule) and correlated it to the TRUS measurement performed 3.5 years after surgery. Median volume of the surgical capsule calculated by subtracting TZV from preoperative prostate volume both measured by TRUS, and by subtracting prostate adenoma volume measured by fluid displacement volumetry from preoperative prostate volume determined by TRUS, was 24.80 cc (16.25 cc, 37.37 cc) and 31.43 cc (23.14 cc, 43.32 cc), respectively. The difference between those two estimations was statistically significant ($p < 0.001$). Interestingly, median volume of the residual prostate tissue measured by TRUS 3.5 years after prostatectomy was 92.65 cc (65.75 cc, 109.58 cc). Hence, it was approximately

3 times larger than the calculated volume of tissue at the time of surgery, irrespective of whichever equation we used. However, there are two noteworthy limitations of this study that could affect estimation of volume of the residual prostate tissue in the intermediate follow-up period. These include the exclusive use of calculation-based determination of volume of the surgical capsule without TRUS measurements in the early period after surgery which would be long enough to allow for oedema to subside but not allow for bio-mechanical processes to develop and affect measurements, also not taking into account the volume of the resected bed while estimating the size of the residual tissue in the intermediate follow-up period.

However, we believe that such a significant increase in median volume of the residual tissue observed 3.5 years after prostatectomy as compared to the preoperational values cannot simply be explained by inaccuracy in the method we used to estimate volume of the surgical capsule prior to surgery. Moreover, since the Millin retropubic prostatectomy was performed in all cases, a complete enucleation of the adenoma is more than expected. Also, significant neohyperplasia of the residual tissue, that could result in a marked increase of its volume, seems to be unlikely, as the enucleation was complete and the follow-up period was not long [18]. Therefore, occurrence of bio-mechanical processes in the residual tissue need to be considered. These may include relaxation of collagen fibres which are an important component of the prostatic peripheral zone tissue [20].

Conclusions

The TRUS volume correlated well with values determined by fluid displacement volumetry. The percent error in TRUS volume estimation depends on the measured volume with the highest accuracy in men with TZV > 80 cc. However, absolute error was not affected by volume. Therefore, TRUS estimation of TZV is reliable and can be used clinically without correction. Further research should look into processes occurring within residual prostate tissue and their significance for clinical practice.

References

1. McNeal JE. Normal histology of the prostate. *Am J Surg Pathol* 1988; 12: 619-33.

2. Chłosta PL, Drewa T, Jaskulski J, et al. Bladder neck preservation during classic laparoscopic radical prostatectomy – point of technique and preliminary results. *Videosurgery Miniinv* 2012; 7: 89-95.
3. McNeal JE. Normal anatomy of the prostate and changes in benign prostatic hypertrophy and carcinoma. *Semin Ultrasound CT MR* 1988; 9: 329-34.
4. Myschetzky PS, Suburu RE, Kelly BS Jr, et al. Determination of prostate gland volume by transrectal ultrasound: correlation with radical prostatectomy specimens. *Scand J Urol Nephrol Suppl* 1991; 137: 107-11.
5. Zlotta AR, Djavan B, Marberger M, Schulman CC. Prostate specific antigen density of the transition zone: a new effective parameter for prostate cancer prediction. *J Urol* 1997; 157: 1315-21.
6. Oelke M, Bachmann A, Descazeaud A, et al.; members of the European Association of Urology (EAU) Guidelines Office. Guidelines on management of male lower urinary tract symptoms (LUTS), incl. benign prostatic obstruction (BPO). In: *EAU Guidelines*, edition presented at the 26th EAU Annual Congress, Vienna 2011.
7. Bazinet M, Karakiewicz PI, Aprikian AG, et al. Reassessment of nonplanimetric transrectal ultrasound prostate volume estimates. *Urology* 1996; 47: 857-62.
8. Tong S, Cardinal HN, McLoughlin RF, et al. Intra- and inter-observer variability and reliability of prostate volume measurement via two-dimensional and three-dimensional ultrasound imaging. *Ultrasound Med Biol* 1998; 24: 673-81.
9. Baltaci S, Yagci C, Aksoy H, et al. Determination of transition zone volume by transrectal ultrasound in patients with clinically benign prostatic hyperplasia: agreement with enucleated prostate adenoma weight. *J Urol* 2000; 164: 72-5.
10. Cabello Benavente R, Jara Rascón J, Monzó JJ, et al. Volume determinations of the whole prostate and of the adenoma by transrectal ultrasound: correlation with surgical specimen. *Actas Urol Esp* 2006; 30: 175-80.
11. Zlotta AR, Djavan B, Damoun M, et al. The importance of measuring the prostatic transition zone: an anatomical and radiological study. *BJU Int* 1999; 84: 661-6.
12. Milonas D, Matjosaitis A, Jievaltas M. Transition zone volume measurement – is it useful before surgery for benign prostatic hyperplasia? *Medicina (Kaunas)* 2007; 43: 792-7.
13. Aarnink RG, de la Rosette JJ, Debruyne FM, Wijkstra H. Formula-derived prostate volume determination. *Eur Urol* 1996; 29: 399-402.
14. Aarnink R, Wijkstra H. Volume measurement. In: *The measurement, instrumentation, and sensors: handbook*. Webster JG (ed.), CRC Press LLC and Springer-Verlag GmbH & Co. KG 1999; 13.1-13-6.
15. Watanabe H, Igari D, Tanahashi Y, et al. Measurements of size and weight of prostate by means of transrectal ultrasonotomography. *Tohoku J Exp Med* 1974; 114: 277-85.
16. Terris MK, Stamey TA. Determination of prostate volume by transrectal ultrasound. *J Urol* 1991; 145: 984-7.
17. Sajadi KP, Terris MK, Hamilton RJ, et al. Body mass index, prostate weight and transrectal ultrasound prostate volume accuracy. *J Urol* 2007; 178: 990-5.
18. Ballesteros Sampol JJ, Royo Lázaro J, Lloreta Trull J. Histomorphometric findings in the residual prostate and prostatic hollow after retropubic surgery for BPH: (I) baseline data obtained from the last 70 consecutive cases. *Arch Esp Urol* 2007; 60: 69-76.
19. Matthews GJ, Motta J, Fracehia JA. The accuracy of transrectal ultrasound prostate volume estimation: clinical correlations. *J Clin Ultrasound* 1996; 24: 501-5.
20. Zhang Y, Nojima S, Nakayama H, et al. Characteristics of normal stromal components and their correlation with cancer occurrence in human prostate. *Oncol Rep* 2003; 10: 207-11.

Received: 27.11.2013, **accepted:** 26.01.2014.